Figure S1



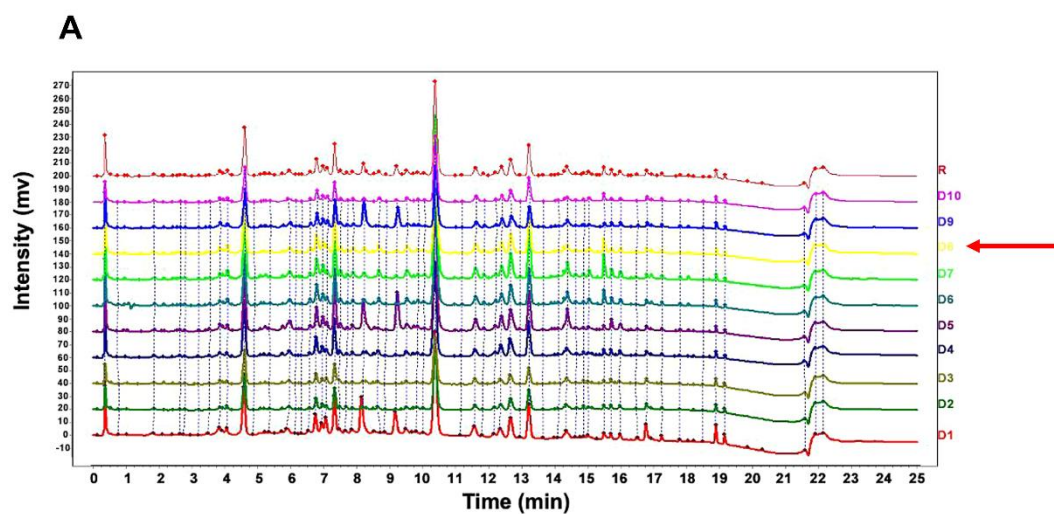

UHPLC fingerprint of CQCQD (Phytomedicine2021 PMID: 33740732)



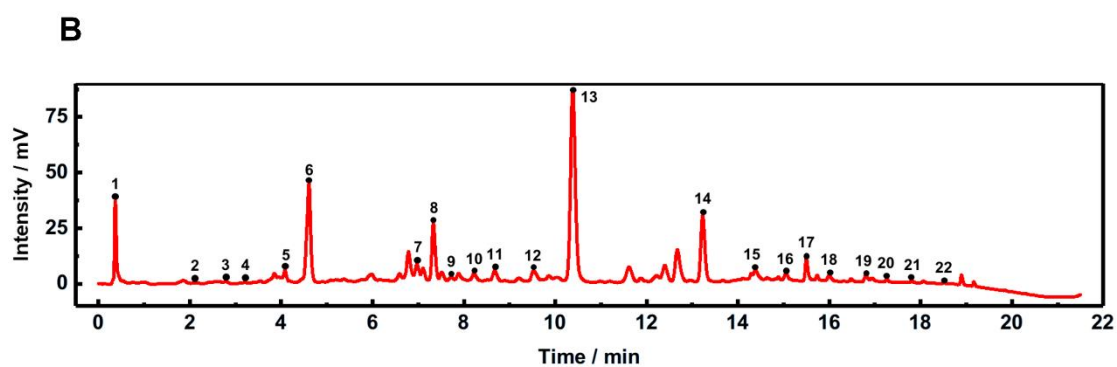

The representative total ion chromatograms (TIC) of CQCQD(D8)

Figure S2

Condition	Score	Indication
Edema	0	Absent
	1	Focally increased between lobules
	2	Diffusely increased between lobules
	3	Acini disrupted
	4	Acini separated
Inflammation (inflammatory cell infiltrate)	0	Absent
	1	In ducts (around ductal margins)
	2	In the parenchyma (in <20% of the lobules)
	3	In the parenchyma (in 20%-50% of the lobules)
	4	In the parenchyma (in >50% of the lobules)
Necrosis (acinar necrosis)	0	Absent
	1	Periductal necrosis (<5%)
	2	Focal parenchymal necrosis (5%-20%)
	3	Diffuse parenchymal necrosis (20%-50%)
	4	Diffuse parenchymal necrosis (>50%)

Figure S3

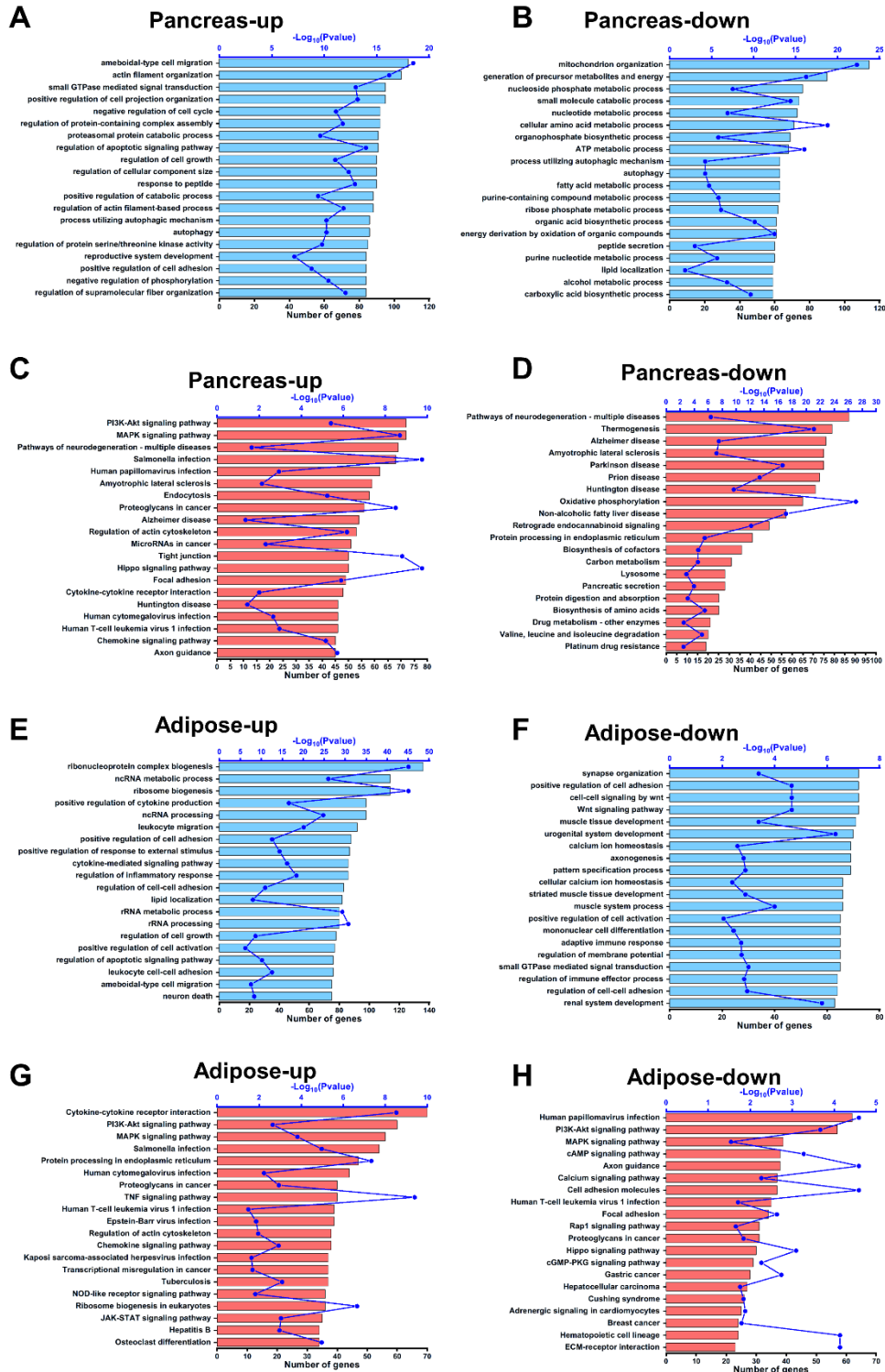

Figure S4

A



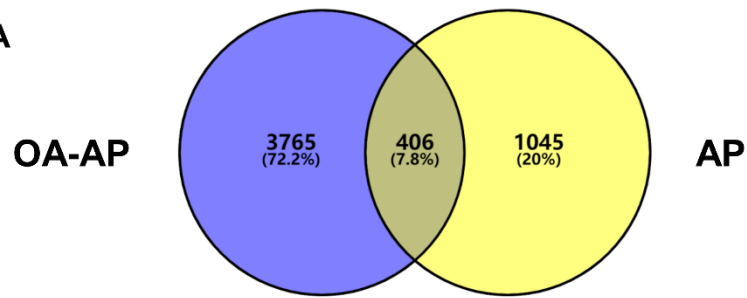

B



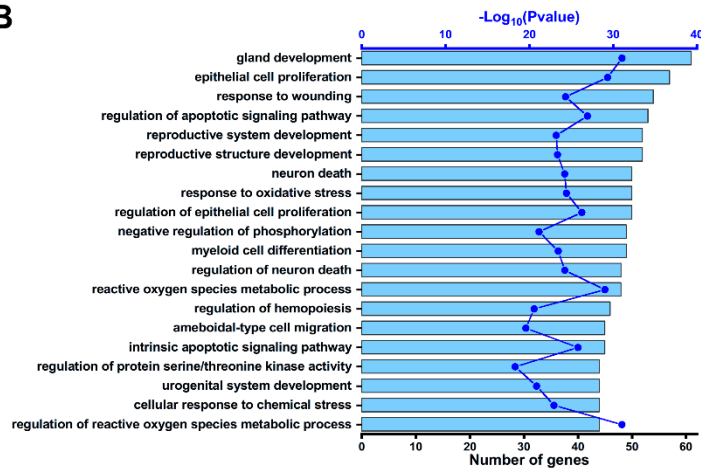

C

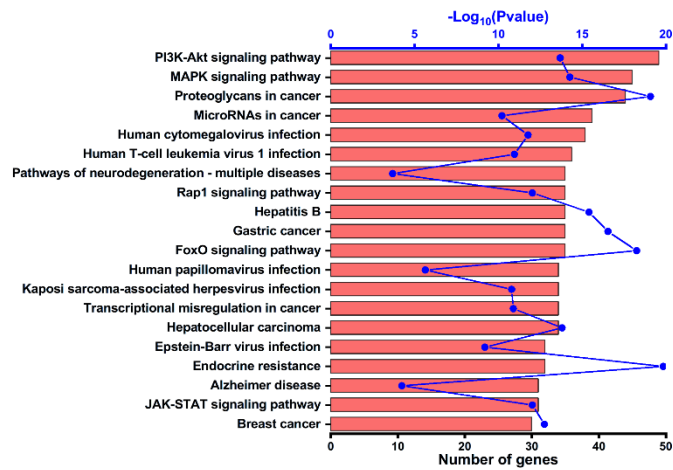

Figure S5

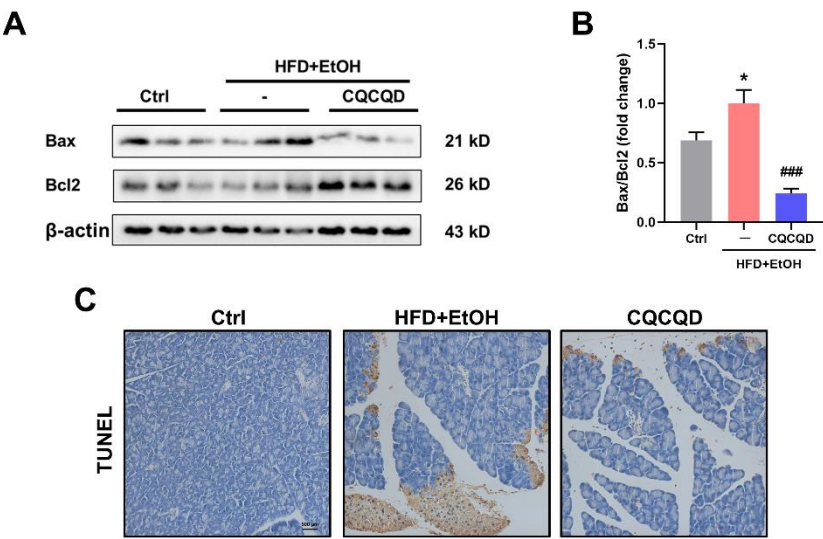

Figure S6

