



Parathyroid Apoplexy Following Cinacalcet Treatment in Primary Hyperparathyroidism

Giulia Di Dalmazi, Cesidio Giuliani* and Giorgio Napolitano

Unit of Endocrinology, Department of Medicine and Sciences of Aging and Ce.S.I.-Me.T., University of Chieti -Pescara, Chieti, Italy

Cinacalcet, a calcimimetic drug, is considered a safe and valid option for the treatment of hypercalcemia in patients with primary hyperparathyroidism who are unable to undergo parathyroidectomy. Hypocalcemia and gastrointestinal adverse reactions are the main side effects reported in patients treated with cinacalcet. We present here the case of an 80-years-old patient with primary hyperparathyroidism treated with cinacalcet for 17 months who developed a severe and symptomatic episode of hypocalcemia requiring hospitalization 1 month after reaching a daily dose of 180 mg. Follow-up laboratory and imaging exams showed remission of primary hyperparathyroidism and disappearance of the parathyroid adenoma, suggesting a possible association between cinacalcet therapy and parathyroid infarction resulting in normalization of the elevated serum parathyroid hormone levels and severe hypocalcemia. No known cases of iatrogenic parathyroid apoplexy have thus far been described. We report here the first case of parathyroid apoplexy associated with the administration of cinacalcet in a patient with primary hyperparathyroidism. Parathyroid apoplexy features heterogeneous clinical manifestations ranging from relatively asymptomatic to potentially life-threatening cases. The occurrence of this complication should be carefully considered in patients with primary hyperparathyroidism in therapy with cinacalcet.

OPEN ACCESS

Edited by:

Giacomina Brunetti, Università degli Studi di Bari, Italy

Reviewed by:

Sabrina Corbetta, University of Milan, Italy Michaël R. Laurent, University Hospitals Leuven, Belgium

> *Correspondence: Cesidio Giuliani cesidio.giuliani@unich.it

Specialty section:

This article was submitted to Bone Research, a section of the journal Frontiers in Endocrinology

Received: 27 September 2018 Accepted: 11 December 2018 Published: 21 December 2018

Citation:

Di Dalmazi G, Giuliani C and Napolitano G (2018) Parathyroid Apoplexy Following Cinacalcet Treatment in Primary Hyperparathyroidism. Front. Endocrinol. 9:777. doi: 10.3389/fendo.2018.00777 Keywords: parathyroid apoplexy, cinacalcet, primary hyperparathyroidism, hungry bone syndrome, hypocalcemia

BACKGROUND

Primary hyperparathyroidism (PHPT) is a common endocrine disorder characterized biochemically by hypercalcemia and elevated or inappropriately normal levels of parathyroid hormone (PTH). PHPT is even more common in the elderly, with a prevalence of up to 2% (1).

It is caused in most cases (80%) by a single parathyroid adenoma, less frequently (15–20%) by a multiple gland disorder (such as multiple adenomas or multi-gland parathyroid hyperplasia), rarely (<1%) by a parathyroid carcinoma (2). In its classical form, rarely seen today, primary hyperparathyroidism features skeletal, renal, gastrointestinal, neurological, and psychiatric manifestation (2). Most patients nowadays are asymptomatic and discovered incidentally during routine laboratory testing. These asymptomatic subjects, however, may develop with time overt symptoms. Surgical removal of the parathyroid gland(s) is currently the only cure for primary hyperparathyroidism (3) but it cannot be used in a subset of patients (4) and is often deferred in elderly patients (5). For them, a valid treatment option is the administration of cinacalcet. Cinacalcet is an allosteric modulator of the calcium-sensing receptor (CaSR) that ultimately yields

1

reduction of PTH. This drug was approved by the European Medicines Agency and the U.S. Food and Drug Administration for the treatment of hypercalcemia in hyperparathyroid patients who are unable to undergo parathyroidectomy (6).

We herein report a case of parathyroid adenoma apoplexy following cinacalcet treatment in a patient with primary hyperparathyroidism. Although spontaneous cases of parathyroid apoplexy have been previously described in primary hyperparathyroidism (7–9), this is the first case observed in association with cinacalcet treatment.

CASE PRESENTATION

An 80-year-old white male was referred to our endocrinology outpatient clinic in December 2015 for a fracture of the left radial head, hypercalcemia (11.9 mg/dL; normal range 8.1–10.4 mg/dL), increased PTH (681 pg/ml; normal range 15–65 pg/mL), and increased alkaline phosphatase (375 U/L; normal range 40–130 U/L). Medical history was positive for hypertension and benign prostatic hyperplasia. Physical examination, including that of the cervical region, was overall normal but a 2-year history of bone pain, muscle weakness, and nephrolithiasis was noted. Renal (CKD-EPI 87, 1 ml/min/1.73 m²) and hepatic functions were normal (**Table 1**), as well as cardiovascular function. His medications included valsartan, alfuzosin, and cholecalciferol.

Neck ultrasound revealed a 9-mm, hypoechoic mass behind the right lobe of the thyroid gland (**Figure 1A**). Technetium 99m (^{99m}Tc)-sestamibi scintigraphy showed a focal area of increased uptake (**Figure 1B**), corresponding to the ultrasound finding, thus suggesting a parathyroid adenoma. A diagnosis of primary hyperparathyroidism due to a parathyroid adenoma was, therefore, established. A parathyroidectomy was offered to the patient, but refused. In January 2016 we thus began medical treatment with cinacalcet, starting at a dose of 30 mg twice a day. This dosage was gradually increased, in the following months, to 60 mg 3 times a day as to normalize the serum calcium levels (**Figure 2**, left panel; **Table 1**).

In June 2017, 1 month after reaching a daily dose of 180 mg, the patient was admitted to the emergency room for tetany. Laboratory testing showed hypocalcemia (6.27 mg/dL), normal PTH (53.6 pg/mL), hypophosphatemia (2.7 mEq/L, normal range 3.5–5.5 mEq/L) and still increased alkaline phosphatase levels (411 U/L). Renal and hepatic functions were not impaired (**Table 1**). He was treated with intravenous calcium gluconate, and stopped cinacalcet treatment.

Serum calcium, surprisingly, did not rise after cinacalcet cessation, remaining around values of 6 mg/dL for about 10 days (**Figure 2**, arrow). Neck ultrasound confirmed the presence of a hypoechoic, irregular mass behind the thyroid right lobe, this time 17 mm in diameter. An ultrasound-guided fine needle aspiration of this lesion was performed. Cytological examination revealed basophilic amorphous material, neutrophils (**Figure 3**, black arrow), macrophages (**Figure 3**, white arrow), and lymphocytes (**Figure 3**, arrowhead), consistent with necrosis and inflammation. The patient was given calcium supplement (calcium carbonate, 1,000 mg twice daily)

and 1,25 dihydroxyvitamin D3 (calcitriol, 0.5 μ g once per day). Three months later, serum calcium normalized and PTH remained normal (44.0 pg/ml) (**Figure 2**). Neck ultrasound performed at the same time no further identified the parathyroid lesion (**Figure 1C**). Repeated ^{99m}Tc-sestamibi scintigraphy showed a minute area of increased uptake, which we interpreted as a remnant adenoma, although a local inflammatory reaction could not be excluded (**Figure 1D**). We gradually decreased calcium treatment to a dosage of 500 mg/die and eventually stopped it in March 2018, whereas we continued calcitriol therapy (0.5 μ g once per day). At the time of our latest assessment (July 2018), calcium (9.12 mg/dL), PTH (61.9 pg/mL), and alkaline phosphatase (79 U/L) were in the normal range (**Table 1**), clinical conditions were satisfactory except for the muscle weakness which did not improve significantly.

The above described findings suggested that the remission of primary hyperparathyroidism was caused by the apoplexy of the parathyroid adenoma.

DISCUSSION

Spontaneous cases of parathyroid apoplexy, were firstly described in 1946 (7) and defined pathologically by the presence of hemorrhage or infarction within the adenoma (8). Spontaneous parathyroid apoplexy occurs rarely in primary hyperparathyroidism and features heterogeneous manifestations such as cervical pain, neck mass and compression symptoms, hematoma or ecchymosis, hypercalcemic crisis due to acute PTH release, and hypocalcemia with tetany or convulsions due to auto-parathyroidectomy (8). Asymptomatic cases and potentially life-threatening manifestations are also described (9). The pathogenesis of parathyroid apoplexy is considered secondary to an imbalance between the growth of the adenoma and its blood supply. No known cases of iatrogenic parathyroid apoplexy have thus far been described. We report here the first case of parathyroid adenoma apoplexy due to a glandular infarction, as suggested by the cytological and clinical features, induced by cinacalcet therapy given for primary hyperparathyroidism.

Our patient had been given cinacalcet therapy for 17 months to control his classical symptoms of primary hyperparathyroidism. A dose of 180 mg/day was reached, since lower doses of cinacalcet failed to control the hypercalcemia (Figure 2 and Table 1). High doses of cinacalcet, although unusual, are sometimes necessary even in cases of primary hyperparathyroidism of benign etiology (10, 11). During this treatment, he developed an acute episode of severe hypocalcemia associated with drop in PTH concentration requiring hospitalization, drug discontinuation, and intravenous calcium replacement. Followup laboratory and imaging exams showed remission of primary hyperparathyroidism and disappearance of the parathyroid adenoma, possibly revealing an association between cinacalcet therapy and parathyroid infarction, resulting in a normalization of the elevated serum PTH levels and severe hypocalcemia. The sustained hypocalcemia, associated with the hypophosphatemia, suggested to us a

TABLE 1 | Main laboratory data at admission and during follow-up.

	Calcium, mg/dl (NR: 8.1–10.4)	iPTH, pg/mL (NR:15–65)	25-OH Vit. D, ng/mL (NR: > 20)	Creatinine, mg/dL (NR: 0.5–1.1)	Alkaline Phosphatase, U/L (NR: 40–130)
December 2015 (at admission)	11.9	681	NA	0.74	375
April 2016	11.8	512	26	NA	NA
November 2016	12.4	751	23	NA	NA
February 2017	12.7	798	NA	0.73	NA
June 2017	6.3	53.6	22	0.93	411
November 2017	9.2	40.2	28	0.83	NA
March 2018	9.0	61.1	26	0.91	79
July 2018	9.1	61.9	NA	0.95	NA

iPTH, intact parathyroid hormone, chemiluminescence immunoassay.

NA, not available; NR, normal range.

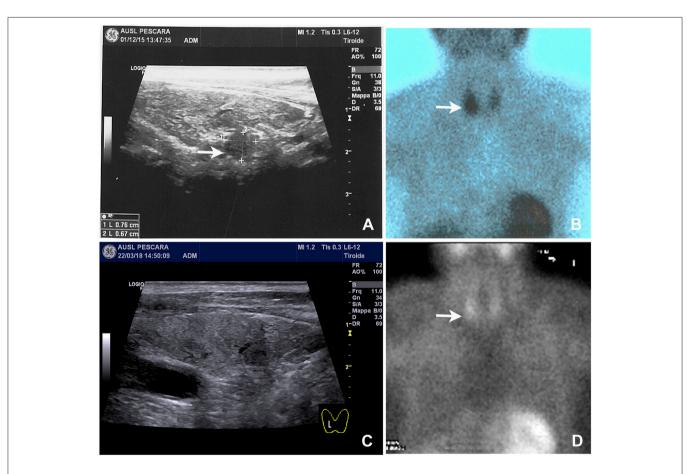

FIGURE 1 | Neck ultrasound and ^{99m}Tc-sestamibi scintigraphy performed on admission and 8 months after parathyroid apoplexy. (A) Baseline neck ultrasound showed a solid and hypoechoic 8 mm nodule located behind the right thyroid lobe (arrow). (B) Baseline ^{99m}Tc-sestamibi scintigraphy showed an area of increased uptake (arrow). (C) Follow-up neck ultrasound performed 8 months later notice the near complete disappearance of the nodule. (D) Follow-up ^{99m}Tc-sestamibi scintigraphy performed 8 months later showing a marked reduction of the uptake, although residual activity was still noticeable.

mechanism akin to the "hungry bone syndrome," which usually occurs in the context of prolonged PTH elevation followed by a marked and rapid PTH decline. Notably,

the same mechanism has been described in patients with hyperparathyroidism secondary to end stage renal disease treated with cinacalcet (12).

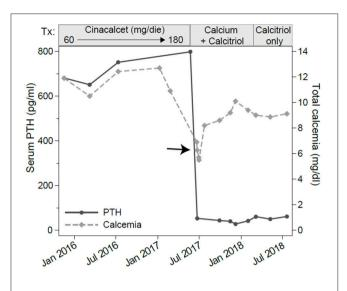

FIGURE 2 | Serum levels of total calcium and parathyroid hormone (PTH). The x-axis shows the calendar time and the boxes above the graph show the treatments. Assessments were made at several time points before, during and after cinacalcet treatment. Note the marked decline in PTH and total calcium (arrow) occurring about a month after cinacalcet reached the 180 mg/dl daily dosage.

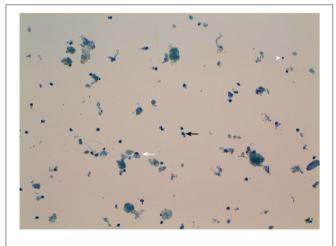

FIGURE 3 | Morphological appearance of the fine-needle aspirate of the patient's parathyroid nodule. Note the presence of necrotic debris and inflammatory cells mainly consisting in neutrophils (black arrow), macrophages (white arrow), and lymphocytes (arrowhead). Original magnification 20X.

The treatment of choice for spontaneous parathyroid apoplexy is surgery. In a few cases a conservative approach, with clinical and biochemical follow-up, is chosen. In our patient, surgery was not performed considering the favorable clinical outcome. Despite the lack of histological confirmation, an infarction of the parathyroid adenoma was strongly suggested by the acute onset of hypocalcemia, the rapid drop in serum PTH levels, and the cytological findings.

The neck ultrasound and 99mTc-sestamibi scintigraphy, further supported the occurrence of parathyroid infarction.

It is interesting to speculate on the cause of parathyroid apoplexy in our patient as it relates to the mechanism of action of cinacalcet. Cinacalcet is a calcimimetic, which, like extracellular calcium, activates the CaSR on parathyroid cells, ultimately leading to decreased synthesis and secretion of PTH. Randomized clinical trials and observational studies have shown the ability of cinacalcet to reduce PTH concentration and normalize serum calcium in patients with primary hyperparathyroidism and contraindications to surgery (13). It has been shown that cinacalcet does not improve bone mineral density or other PHPT-related symptoms, as recently reviewed by Leere et al. (13). On the contrary, bisphosphonates or denosumab protect against bone resorption (14, 15) and could have a role in the medical management of PHPT, especially in elderly patients with osteoporosis or at high risk of fracture. Cinacalcet has also shown effects on parathyroid cells proliferation. Imanishi et al. (16) demonstrated that cinacalcet suppress parathyroid cell proliferation without affecting apoptosis in a murine model of primary hyperparathyroidism. Conversely, increased parathyroid cells apoptosis has been described in glands surgically removed from secondary hyperparathyroidism patients treated with cinacalcet (17). Furthermore, in vitro experiments on human cultured parathyroid cells showed dose- and time-dependent increase of apoptotic cells by adding cinacalcet to the culture medium (17). Miller et al. (18) demonstrated that established parathyroid hyperplasia in uremic rats can be reversed by modulating CASR activity with cinacalcet. In addition, cinacalcet treatment in secondary hyperparathyroidism patients has been associated with a reduction in parathyroid hyperplastic volume documented by ultrasonography (19, 20).

Recently Coloma et al. (21) reported a decrease in parathyroid glandular size, evaluated by 99mTc-sestamibi, occurring in associations with the reduction of PTH levels and serum calcium concentration in a patient with asymptomatic primary hyperparathyroidism in treatment with cinacalcet.

A case of parathyroid hemorrhage after administration of cinacalcet in a patient with secondary hyperparathyroidism on hemodialysis requiring emergency surgery has been reported. Authors suggest that parathyroid hemorrhage was the consequence of a glandular degeneration caused by the administration of cinacalcet (22). Our case confirms and expands these findings by showing for the first time its occurrence in a patient with primary hyperparathyroidism.

Recurrence of primary hyperparathyroidism following initial spontaneous remission has been described (23), therefore in cases in which a conservative approach is chosen, careful clinical and biochemical follow-up is necessary.

CONCLUSION

We report here the first case of parathyroid apoplexy associated with the administration of cinacalcet in a patient with primary hyperparathyroidism. The occurrence of this complication should be carefully considered in patients with primary hyperparathyroidism treated with cinacalcet. Longterm data about the management of patients with primary hyperparathyroidism treated with cinacalcet are desirable.

ETHICS STATEMENT

This study was exempt from ethical approval procedures being a case report that describes the clinical course and outcome of a single patient who was referred to our outpatient clinic. The patient provided written consent to have his case published for the purpose to improve the medical knowledge.

AUTHOR CONTRIBUTIONS

GD: clinical and endocrinological evaluation, contributions to the conception and design of the work, drafting the work, final approval of the version to be published, and agreement to be accountable for all aspects of the work in ensuring that questions related to the accuracy or integrity of any part of the

REFERENCES

- Calo PG, Medas F, Loi G, Pisano G, Sorrenti S, Erdas E, et al. Parathyroidectomy for primary hyperparathyroidism in the elderly: experience of a single endocrine surgery center. *Aging Clin Exp Res.* (2017) 29(Suppl. 1):15–21. doi: 10.1007/s40520-016-0 666-7
- Bilezikian JP, Bandeira L, Khan A, Cusano NE. Hyperparathyroidism. Lancet (2018) 391:168–78. doi: 10.1016/s0140-6736(17)31430-7
- AACE/AAES. The American Association of Clinical Endocrinologists and the American Association of Endocrine Surgeons position statement on the diagnosis and management of primary hyperparathyroidism. *Endocr Pract.* (2005) 11:49–54. doi: 10.4158/ep.11.1.49
- Bilezikian JP, Brandi ML, Eastell R, Silverberg SJ, Udelsman R, Marcocci C, et al. Guidelines for the management of asymptomatic primary hyperparathyroidism: summary statement from the Fourth International Workshop. J Clin Endocrinol Metab. (2014) 99:3561–9. doi: 10.1210/jc.2014-1413
- Kebebew E, Duh QY, Clark OH. Parathyroidectomy for primary hyperparathyroidism in octogenarians and nonagenarians: a plea for early surgical referral. *Arch Surg.* (2003) 138:867–71. doi: 10.1001/archsurg.138.8.867
- Khan A, Bilezikian J, Bone H, Gurevich A, Lakatos P, Misiorowski W, et al. Cinacalcet normalizes serum calcium in a double-blind randomized, placebo-controlled study in patients with primary hyperparathyroidism with contraindications to surgery. *Eur J Endocrinol.* (2015) 172:527–35. doi: 10.1530/eje-14-0877
- Norris EH. Primary hyperparathyroidism; a report of five cases that exemplify special features of this disease (infarction of a parathyroid adenoma; oxyphil adenoma). Arch Pathol. (1946) 42:261–73.
- Nylen E, Shah A, Hall J. Spontaneous remission of primary hyperparathyroidism from parathyroid apoplexy. J Clin Endocrinol Metab. (1996) 81:1326–8. doi: 10.1210/jcem.81.4.8636326
- Garrahy A, Hogan D, O'Neill JP, Agha A. Acute airway compromise due to parathyroid tumour apoplexy: an exceptionally rare and potentially life-threatening presentation. *BMC Endocr Disord.* (2017) 17:35. doi: 10.1186/s12902-017-0186-2
- Marcocci C, Chanson P, Shoback D, Bilezikian J, Fernandez-Cruz L, Orgiazzi J, et al. Cinacalcet reduces serum calcium concentrations in patients with intractable primary hyperparathyroidism. J Clin Endocrinol Metab. (2009) 94:2766–72. doi: 10.1210/jc.2008-2640

work are appropriately investigated and resolved. CG: substantial contributions to the conception of the work, revising the work critically for important intellectual content, final approval of the version to be published, and agreement to be accountable for all aspects of the work in ensuring that questions related to the accuracy or integrity of any part of the work are appropriately investigated and resolved. GN: substantial contributions to the design of the work; revising the work critically for important intellectual content; final approval of the version to be published; and agreement to be accountable for all aspects of the work in ensuring that questions related to the accuracy or integrity of any part of the work are appropriately investigated and resolved.

ACKNOWLEDGMENTS

We are grateful to Dr. Sandro Mosca MD for performing the cytopathological examination and providing us with the iconographic material, and to Dr. Patrizio Caturegli for critically reviewing the manuscript.

- Misiorowski W, Zgliczynski W. Cinacalcet as symptomatic treatment of hypercalcaemia in primary hyperparathyroidism prior to surgery. *Endokrynol Pol.* (2017) 68:306–10. doi: 10.5603/ep.2017.0023
- Koubar SH, Qannus AA, Medawar W, Abu-Alfa AK. Hungry bone syndrome two weeks after starting cinacalcet: a call for caution. *CEN Case Rep.* (2018) 7:21–3. doi: 10.1007/s13730-017-0284-z
- Leere JS, Karmisholt J, Robaczyk M, Vestergaard P. Contemporary Medical Management of Primary Hyperparathyroidism: a systematic review. Front Endocrinol. (2017) 8:79. doi: 10.3389/fendo.2017. 00079
- Eller-Vainicher C, Palmieri S, Cairoli E, Goggi G, Scillitani A, Arosio M, et al. Protective effect of denosumab on bone in older women with primary hyperparathyroidism. J Am Geriatr Soc. (2018) 66:518–24. doi: 10.1111/jgs.15250
- Khan AA, Bilezikian JP, Kung AW, Ahmed MM, Dubois SJ, Ho AY, Schussheim D, Rubin MR, Shaikh AM, Silverberg SJ, Standish TI, Syed Z, Syed ZA. Alendronate in primary hyperparathyroidism: a doubleblind, randomized, placebo-controlled trial. *J Clin Endocrinol Metab* (2004) 89:3319–25. doi: 10.1210/jc.2003-030908.
- Imanishi Y, Kawata T, Kenko T, Wada M, Nagano N, Miki T, et al. Cinacalcet HCl suppresses Cyclin D1 oncogene-derived parathyroid cell proliferation in a murine model for primary hyperparathyroidism. *Calcif Tissue Int.* (2011) 89:29–35. doi: 10.1007/s00223-011-9490-4
- Tatsumi R, Komaba H, Kanai G, Miyakogawa T, Sawada K, Kakuta T, et al. Cinacalcet induces apoptosis in parathyroid cells in patients with secondary hyperparathyroidism: histological and cytological analyses. *Nephron Clin Pract.* (2013) 124:224–31. doi: 10.1159/000357951
- Miller G, Davis J, Shatzen E, Colloton M, Martin D, Henley CM. Cinacalcet HCl prevents development of parathyroid gland hyperplasia and reverses established parathyroid gland hyperplasia in a rodent model of CKD. Nephrol Dial Transl. (2012) 27:2198–205. doi: 10.1093/ndt/gfr589
- Meola M, Petrucci I, Barsotti G. Long-term treatment with cinacalcet and conventional therapy reduces parathyroid hyperplasia in severe secondary hyperparathyroidism. *Nephrol Dial Transl.* (2009) 24:982–9. doi: 10.1093/ndt/gfn654
- Ichii M, Ishimura E, Okuno S, Chou H, Kato Y, Tsuboniwa N, et al. Decreases in parathyroid gland volume after cinacalcet treatment in hemodialysis patients with secondary hyperparathyroidism. *Nephron Clin Pract.* (2010) 115:c195–202. doi: 10.1159/000313035
- 21. Coloma A, Hernandez-Estrada S, Bowles H, Sanchez N, Fuster D, Torregrosa J. Primary hyperparathyroidism regression associated to cinacalcet therapy

proved by 99mTc-MIBI scintigraphy. Rev Esp Med Nucl Imagen Mol. (2017) 36:120-1. doi: 10.1016/j.remn.2016.10.010

- Nagasawa M, Ubara Y, Suwabe T, Yamanouchi M, Hayami N, Sumida K, et al. Parathyroid hemorrhage occurring after administration of cinacalcet in a patient with secondary hyperparathyroidism. *Intern Med.* (2012) 51:3401-4. doi: 10.2169/internalmedicine. 51.8055
- Cetani F, Ambrogini E, Faviana P, Vitti P, Berti P, Pinchera A, et al. Spontaneous short-term remission of primary hyperparathyroidism from infarction of a parathyroid adenoma. *J Endocrinol Invest.* (2004) 27:687–90. doi: 10.1007/bf03347505

Conflict of Interest Statement: The authors declare that the research was conducted in the absence of any commercial or financial relationships that could be construed as a potential conflict of interest.

Copyright © 2018 Di Dalmazi, Giuliani and Napolitano. This is an open-access article distributed under the terms of the Creative Commons Attribution License (CC BY). The use, distribution or reproduction in other forums is permitted, provided the original author(s) and the copyright owner(s) are credited and that the original publication in this journal is cited, in accordance with accepted academic practice. No use, distribution or reproduction is permitted which does not comply with these terms.