Check for updates

OPEN ACCESS

EDITED BY Maryam Dadar, Razi Vaccine and Serum Research Institute, Iran

REVIEWED BY Julián Solís García Del Pozo, Complejo Hospitalario Universitario de Albacete, Spain Nurgül Ceran, University of Health Sciences (Turkey), Türkiye Faruk Karakeçili, Erzincan Binali Yildirim University, Türkiye

*CORRESPONDENCE You Li youli805@163.com Jinjin Yan Jane@qq.com

[†]These authors have contributed equally to this work

RECEIVED 12 January 2024 ACCEPTED 26 February 2024 PUBLISHED 12 March 2024

CITATION

Chen L, Lin X, Cai X, Zeng S, Yuan Y, Huang Z, Yan J and Li Y (2024) The challenge of managing ischemic stroke in brucellosis: a case report. *Front. Immunol.* 15:1347216. doi: 10.3389/fimmu.2024.1347216

COPYRIGHT

© 2024 Chen, Lin, Cai, Zeng, Yuan, Huang, Yan and Li. This is an open-access article distributed under the terms of the Creative Commons Attribution License (CC BY). The use, distribution or reproduction in other forums is permitted, provided the original author(s) and the copyright owner(s) are credited and that the original publication in this journal is cited, in accordance with accepted academic practice. No use, distribution or reproduction is permitted which does not comply with these terms.

The challenge of managing ischemic stroke in brucellosis: a case report

Linfa Chen^{1†}, Xiaolong Lin^{2†}, Xiuqu Cai^{1†}, Shiting Zeng¹, Yanquan Yuan¹, Zhiyong Huang¹, Jinjin Yan^{1*} and You Li^{3*}

¹Department of Neurology, Huizhou Third People's Hospital, Guangzhou Medical University, Huizhou, China, ²Department of Pathology, Huizhou Third People's Hospital, Guangzhou Medical University, Huizhou, China, ³Guangdong Key Laboratory of Age-Related Cardiac and Cerebral Diseases, Affiliated Hospital of Guangdong Medical University, Zhanjiang, China

A 64-year-old woman was admitted to the hospital for sudden weakness in one of her left limbs. The patient was diagnosed with acute ischemic stroke (IS) of undetermined cause and received intravenous thrombolysis. Following thrombolysis, the patient's left limb weakness improved, but she subsequently developed recurrent high fever and delirium. Further diagnostic tests revealed that she had been infected with *Brucella melitensis*. The patient showed significant improvement during anti-infection treatment for Brucellosis and secondary prevention treatment for IS. However, her condition unexpectedly worsened on the 44th day after admission due to a hemorrhagic stroke (HS), which required an urgent craniotomy. Immunohistochemical analysis of the hematoma sample collected during the operation showed the presence of CD4⁺ and CD8⁺ T lymphocytes surrounding the blood vessels. This case highlights the unique challenge of managing IS in brucellosis and sheds light on the potential role of T lymphocytes in the immune response related to stroke.

KEYWORDS

brucellosis, stroke, intravenous thrombolysis, T lymphocytes, metagenome next-generation sequencing

Introduction

Brucellosis is a zoonotic infectious disease caused by *Brucella*, and it can have various clinical manifestations. However, it is rare for ischemic stroke (IS) to be the initial symptom of brucellosis (1). This article presents a case study of a patient who had brucellosis complicated by IS and hemorrhagic stroke (HS). The objective of this study is to provide

Abbreviations: IS, ischemic stroke; HS, hemorrhagic stroke; CSF, cerebrospinal fluid; MRI, magnetic resonance imaging; CT, computed tomography; NIHSS, national institute of health stroke scale; mRS, modified rankin scale; rt-PA, recombinant tissue plasminogen activator; mNGS, metagenome next generation sequencing; HE, hematoxylin and eosin.

clinicians with valuable insights that may assist them in identifying the underlying cause of unexplained strokes and to improve their knowledge and understanding of brucellosis.

Case presentation

A 64-year-old woman weighing 67 kg who had undergone breast cancer surgery over 10 years earlier presented with mental abnormalities 3 months before coming to the hospital for suddenonset limb weakness. On January 14, 2021, the patient was admitted to Huizhou Third People's Hospital due to sudden weakness in her left arm and leg that lasted for 3 h. Physical examination revealed drowsiness, rightward gaze, aphasia, left facial palsy, and left-sided hemiplegia. Her initial National Institute of Health Stroke Scale (NIHSS) score was 13. Head and neck computed tomography(CT) angiography did not show any signs of cerebral hemorrhage or large vessel occlusion (Figure 11). Based on these findings, the patient was diagnosed with acute IS of undetermined cause and received intravenous thrombolysis with recombinant tissue plasminogen activator (rt-PA) 40 mg (0.6 mg/kg) in the emergency room. Following thrombolysis, there was improvement in the patient's neurological function such that her NIHSS score improved to 8. Brain magnetic resonance imaging(MRI) performed 24 h after thrombolysis showed infarction only in the right temporal lobe and posterior horn of the ventricle (Figure 1II). However, the patient developed a high fever 10 h after being transferred to the stroke unit. The patient's mental function also deteriorated significantly. Lumbar puncture results showed elevated total protein levels (374 mg/dL) and a high nucleated cell count $(2.58 \times 10^{6}/L)$, along with a decreased cerebrospinal fluid (CSF)/ blood glucose ratio. This led us to suspect that the patient had developed IS complicated by an intracranial infection. To treat the infection, we immediately administered ceftriaxone(2 g, q12h), while continuing clopidogrel (CYP2C19 genotype *1/*1) and atorvastatin for secondary prevention. However, even after three

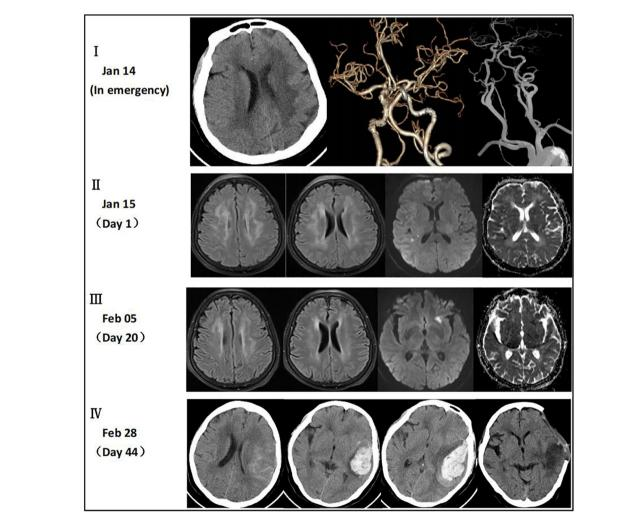

FIGURE 1

(I) CT angiography did not reveal any signs of cerebral hemorrhage or large vessel occlusion. (II) MRI showed multiple intracranial demyelination lesions and infarction only in the right temporal lobe and posterior horn of the ventricle. (III) MRI showed improvement in the intracranial demyelination lesions and a new IS in the left external capsule. (IV) CT scan indicated a HS of approximately 66 mL which was absorbed within 33 days after the operation.

days of ceftriaxone treatment, the patient's fever persisted and the cause of the infection remained unknown. Consequently, on the third day after admission, we discontinued ceftriaxone and transitioned to meropenem (2g q8h) for continued anti-infective therapy. On the 7th day after admission, metagenome nextgeneration sequencing (mNGS) of CSF and venous blood cultures confirmed infection with Brucella melitensis. The new treatment plan comprised intravenous ceftriaxone (2 g, q12h), oral doxycycline (100 mg, bid), and oral rifampicin (0.6 g, qd). Notably, brain MRI conducted on the 20th day after admission revealed a new IS (Figure 1III). Subsequently, the patient's condition worsened. Her Glasgow Coma Scale score was 11 as of 44 days after admission. A brain CT scan indicated a HS of approximately 66 mL, which required an urgent craniotomy (Figure 1IV). Immunohistochemical analysis of the hematoma sample collected during the operation revealed CD4⁺ and C8⁺ T lymphocytes surrounding the blood vessels (Figure 2). Upon discharge, the patient was prescribed a 3-month regimen of atorvastatin, rifampicin, and doxycycline. The patient attended follow-up appointments at our hospital's outpatient clinic on the 7th day and 1 month after being discharged. During both visits, normal liver and kidney functions were observed. The blood routine results showed a slightly higher proportion of lymphocytes and monocytes, along with a slightly lower proportion of neutrophils and neutrophil count. Subsequent follow-up calls will occur every 3 months or semi-annually until the end of the follow-up period in February 2023. The patient had regained the ability to walk and had a modified Rankin Scale (mRS) score of 2, although she still experienced incoherent speech (Figure 3).

Discussion

Brucella is a facultative intracellular parasite and slow-growing Gram-negative bacillus that can cause acute and chronic damage to various tissues and organs in the human body. Its highly elusive and disabling nature makes it a significant concern. Involvement of the central nervous system in brucellosis is relatively rare, accounting for 0.5%–25% of cases (2). The atypical clinical manifestations of the disease, along with the lack of specific changes in CSF and imaging, contribute to a high prevalence of misdiagnosis and missed diagnosis during the initial stages (3). This case study presents a patient with brucellosis complicated by IS and HS. The aim of this work is to improve clinicians' awareness and understanding of brucellosis, which may facilitate early diagnosis and prompt treatment and so reduce patient morbidity and mortality.

The mechanisms by which Brucella evades the host immune response are not fully understood. Previous research has suggested that Brucella enters the human body through damaged skin, mucous membranes, or the digestive tract. It is believed that Brucella is initially engulfed by macrophages and dendritic cells, where it grows and multiplies, leading to the formation of infectious lesions. When Brucella breaches host cells and re-enters the bloodstream, it continues to grow and multiply in various tissues and organs, causing bacteremia and clinical emergencies (4). Currently, there is a growing interest in studying immune protection mechanisms involving CD4⁺ and CD8⁺ T lymphocytes after Brucella infection (5). Recent studies have found that patients with brucellosis have a reduced proportion of CD4⁺ T lymphocytes in their peripheral blood but an increased proportion of CD8⁺ T lymphocytes (6). Some studies have suggested that Brucella infection disrupts the interaction between B lymphocytes and CD4⁺ T lymphocytes, thereby increasing the host's susceptibility to Brucella (7). Hematoxylin and eosin (HE) staining showed a notable presence of chronic inflammatory cells in the vicinity of the blood vessels (Figure 2). Immunohistochemical analysis indicated the infiltration of CD4⁺ and CD8⁺ T lymphocytes around the blood vessels, which is consistent with previous findings (8, 9). Our hypothesis is that T lymphocytes may be involved in chronic vascular immune inflammation associated with stroke. Recent studies have provided evidence for this hypothesis and emphasized the important role of lymphocytes in reducing local

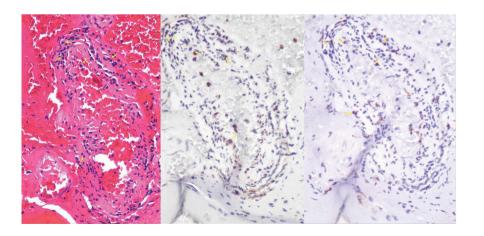

FIGURE 2

HE staining showed chronic inflammatory cells in the vicinity of the blood vessels. Immunohistochemical analysis demonstrated the infiltration of $CD4^+$ and $CD8^+$ T lymphocytes around the blood vessels. The yellow arrow indicates the presence of either $CD4^+$ or $CD8^+$ cells

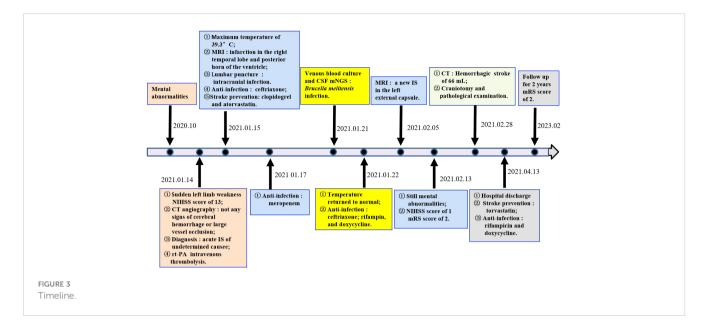

complications of *Brucella* infection (10). Another study has shown that a live mucosal vaccine can reduce the damage caused by *Brucella melitensis* through CD4⁺ and CD8⁺ T lymphocyte immunity (11). Nevertheless, there have been a few reported cases of brucellosis complicated by HS. Previous studies indicate the involvement of infiltrating T lymphocytes in the pathophysiological process of cerebral hemorrhage (12). However, the precise mechanism by which brucellosis contributes to the occurrence and progression of stroke requires further investigation.

The diagnosis of Brucella infection can be confirmed through culture, serological testing, or nucleic acid amplification tests. Previous studies have shown that CSF and venous blood cultures have a low positive rate and are time consuming (13). However, with the advancement of automated blood culture systems, Brucella can now be detected in over 95% of blood cultures collected from patients with acute brucellosis within 1 week (14). In this case, we had inquired about the patient's medical history and family history, but neither the patient nor his family members could provide information regarding possible pathogenic microbial infection and the route of infection. This lack of information posed challenges for clinical diagnosis. Fortunately, when the patient had an elevated temperature prior to antibiotics, we conducted a venous blood culture in time to confirm the Brucella infection. We also performed two enhanced brain MR scans and identified multiple intracranial demyelinating lesions. It has been reported in previous literature that the brain MR White matter demyelination of neurobrucellosis is related to T lymphocyte immune response (8). Although the results lacked diagnostic specificity, we discovered that the patient had experienced two IS events. This case report highlights the significance of conducting a brain MR examination in patients with neurological brucellosis. It not only aids in differential diagnosis but also enables timely detection of IS and facilitates the administration of secondary prevention treatment. Furthermore, mNGS has gained widespread acknowledgment as a valuable tool for its high-throughput, rapid, and accurate diagnosis of unexplained intracranial infections (15). Consequently, we leveraged mNGS to analyze the CSF for pathogenic microorganisms, resulting in the identification of the pathogen *Brucella melitensis*.

The treatment of brucellosis primarily focuses on implementing anti-infection measures. However, there is currently no standardized approach for managing complications. In this case, rt-PA was administered, which showed a noticeable therapeutic effect. There are no previous reports of brucellosis patients with IS receiving intravenous thrombolysis. Despite initiating clopidogrel and (75 mg/day) and atorvastatin (40 mg/day) as secondary prevention treatment for stroke, the patient still experienced a new IS and HS. Although the patient's intracranial demyelination lesions improved with anti-infection therapy, her psychotic symptoms did not improve significantly. Therefore, the use of glucocorticoids should be considered because they have some established efficacy in treating neurological brucellosis (16). However, further robust evidence is required to support this claim.

Conclusion

This study presents the first evidence of chronic inflammatory cells surrounding the blood vessels in cases of brucellosis complicated by HS. The presence of CD4⁺ and CD8⁺ T lymphocytes around the blood vessels in brucellosis patients provides a clinical basis for future research on the mechanisms underlying stroke in brucellosis complications. In cases of IS of clinically undetermined cause, intravenous thrombolytic therapy may alleviate the patient's clinical symptoms. To improve the clinical diagnosis of IS and ensure timely secondary prevention of stroke, it is recommended that patients with *Brucella* infection undergo brain MR examination. Additionally, venous blood culture remains a reliable method for clinically diagnosing pathogens, and mNGS can quickly identify pathogenic organisms in CSF.

Data availability statement

The original contributions presented in the study are included in the article/supplementary material. Further inquiries can be directed to the corresponding authors.

Ethics statement

The studies involving humans were approved by Huizhou Third People's Hospital of Guangzhou Medical University. The studies were conducted in accordance with the local legislation and institutional requirements. The participants provided their written informed consent to participate in this study. Written informed consent was obtained from the individual(s) for the publication of any potentially identifiable images or data included in this article. Written informed consent was obtained from the participant/ patient(s) for the publication of this case report.

Author contributions

LC: Data curation, Formal analysis, Funding acquisition, Investigation, Writing – original draft, Resources, Visualization, Writing – review & editing. XL: Writing – review & editing, Data curation, Resources. XC: Data curation, Writing – review & editing. SZ: Formal analysis, Investigation, Writing – review & editing. YY: Formal analysis, Writing – review & editing. ZH: Project administration, Resources, Visualization, Writing – review & editing. JY: Project administration, Resources, Visualization, Writing – review & editing. YL: Conceptualization, Formal analysis, Project administration, Supervision, Visualization, Writing – original draft, Writing – review & editing.

References

 Liu Y, Gu Y. Case report: A case of abrupt stroke as the first symptom of neurobrucellosis. Front Neurol. (2023) 14:1066042. doi: 10.3389/fneur.2023.1066042

2. Jin M, Fan Z, Gao R, Li X, Gao Z, Wang Z. Research progress on complications of Brucellosis. *Front Cell Infect Microbiol.* (2023) 13:1136674. doi: 10.3389/fcimb.2023.1136674

3. Laine CG, Johnson VE, Scott HM, Arenas-Gamboa AM. Global estimate of human brucellosis incidence. *Emerg Infect Dis.* (2023) 29(9):1789–97. doi: 10.3201/eid2909.230052

4. Guo X, Zeng H, Li M, Xiao Y, Gu G, Song Z, et al. The mechanism of chronic intracellular infection with *Brucella* spp. *Front Cell Infect Microbiol*. (2023) 13:1129172. doi: 10.3389/fcimb.2023.1129172

5. Wang H, Hoffman C, Yang X, Clapp B, Pascual DW. Targeting resident memory T cell immunity culminates in pulmonary and systemic protection against *Brucella* infection. *PloS Pathog.* (2020) 16(1):e1008176. doi: 10.1371/journal.ppat.1008176

 Zhu Y, Shi L, Zeng Y, Piao D, Xie Y, Du J, et al. Key immunity characteristics of diverse stages of brucellosis in rural population from Inner Mongolia, China. *Infect Dis Poverty*. (2022) 11(1):63. doi: 10.1186/s40249-022-00989-7

7. Dadelahi AS, Abushahba MFN, Ponzilacqua-Silva B, Chambers CA, Moley CR, Lacey CA, et al. Interactions between B cells and T follicular regulatory cells enhance susceptibility to *Brucella* infection independent of the anti-*Brucella* humoral response. *PloS Pathog.* (2023) 19(9):e1011672. doi: 10.1371/journal.ppat.1011672

8. Seidel G, Pardo CA, Newman-Toker D, Olivi A, Eberhart CG. Neurobrucellosis presenting as leukoencephalopathy: the role of cytotoxic T lymphocytes. *Arch Pathol Lab Med.* (2003) 127(9):e374–7. doi: 10.5858/2003-127-e374-NPALTR

Funding

The author(s) declare financial support was received for the research, authorship, and/or publication of this article. This work was supported by the Medical Scientific Research Foundation of Guangdong Province (Grant Numbers A2023372) and the Natural Science Foundation of Guangdong Province (Grant Numbers 2023A1515030033 and 2023A1515012750).

Acknowledgments

We thank the medical and nursing team for treatment and care of the patients.

Conflict of interest

The authors declare that the research was conducted in the absence of any commercial or financial relationships that could be construed as a potential conflict of interest.

Publisher's note

All claims expressed in this article are solely those of the authors and do not necessarily represent those of their affiliated organizations, or those of the publisher, the editors and the reviewers. Any product that may be evaluated in this article, or claim that may be made by its manufacturer, is not guaranteed or endorsed by the publisher.

9. Alqwaifly M, Al-Ajlan FS, Al-Hindi H, Al Semari A. Central nervous system brucellosis granuloma and white matter disease in immunocompromised patient. *Emerg Infect Dis.* (2017) 23(6):978–81. doi: 10.3201/eid2306.161173

10. Moley CR, Chambers CA, Dadelahi AS, Ponzilacqua-Silva B, Abushahba MFN, Lacey CA, et al. Innate lymphoid cells and interferons limit neurologic and articular complications of brucellosis. *Am J Pathol.* (2023) 193(9):1170–84. doi: 10.1016/j.ajpath.2023.05.006

11. Goodwin ZI, Yang X, Hoffman C, Pascual DW. Live mucosal vaccination stimulates potent protection via varied CD4⁺ and CD8⁺ T cell subsets against wild-type *Brucella melitensis* 16M challenge. *Front Immunol.* (2022) 13:995327. doi: 10.3389/fmmu.2022.995327

12. Shi S, Vodovoz SJ, Xiu Y, Liu N, Jiang Y, Katakam PVG, et al. T-lymphocyte interactions with the neurovascular unit: implications in intracerebral hemorrhage. *Cells.* (2022) 11(13):2011–1. doi: 10.3390/cells11132011

13. Soares CN, da Silva MTT, Lima MA. Neurobrucellosis. Curr Opin Infect Dis. (2023) 36(3):192–7. doi: 10.1097/QCO.00000000000920

14. Yagupsky P, Morata P, Colmenero JD. Laboratory diagnosis of human brucellosis. *Clin Microbiol Rev.* (2019) 33(1):e00073-19. doi: 10.1128/CMR.00073-19

15. Yu L, Zhang Z, Zou Y, Qi X, Zhang Y, Bai K, et al. Next-generation sequencing in the diagnosis of neurobrucellosis: a case series of eight consecutive patients. *Ann Clin Microbiol Antimicrob*. (2023) 22(1):44. doi: 10.1186/s12941-023-00596-w

16. Ata F, Yousaf Z, Sharif MK, Abdallah A. Demyelinating steroid-responsive neurobrucellosis. BMJ Case Rep. (2020) 13(3):e233798. doi: 10.1136/bcr-2019-233798