

Case Report: Nerve Root Entrapment Due to Epidural Fibrosis in a Patient With Failed Back Surgery Syndrome: Value of 2-¹⁸F-Fluorodeoxyglucose Simultaneous Positron Emission Tomography-Magnetic Resonance Imaging

Yueh-Hsun Tsai¹, Guo-Shu Huang^{2,3}, Chi-Tun Tang⁴, Wei-Chou Chang² and Yi-Chih Hsu^{2*}

¹ Department of Surgery, Tri-Service General Hospital, National Defense Medical Center, Taipei City, Taiwan, ² Department of Radiology, Tri-Service General Hospital, National Defense Medical Center, Taipei City, Taiwan, ³ Department of Medical Research, Tri-Service General Hospital, National Defense Medical Center, Taipei City, Taiwan, ⁴ Department of Neurosurgery, Tri-Service General Hospital, National Defense Medical Center, Taipei City, Taiwan, ⁴ Department of Neurosurgery,

OPEN ACCESS

Edited by:

Alberto Cuocolo, University of Naples Federico II, Italy

Reviewed by: Domenico Albano,

University of Brescia, Italy Sikandar Shaikh, Shadan Hospital and Institute of Medical Sciences, India

> *Correspondence: Yi-Chih Hsu doc31578@gmail.com

Specialty section:

This article was submitted to Nuclear Medicine, a section of the journal Frontiers in Medicine

Received: 23 January 2022 Accepted: 04 April 2022 Published: 25 April 2022

Citation:

Tsai Y-H, Huang G-S, Tang C-T, Chang W-C and Hsu Y-C (2022) Case Report: Nerve Root Entrapment Due to Epidural Fibrosis in a Patient With Failed Back Surgery Syndrome: Value of 2-¹⁸F-Fluorodeoxyglucose Simultaneous Positron Emission Tomography-Magnetic Resonance Imaging. Front. Med. 9:860545. doi: 10.3389/fmed.2022.860545 Failed back surgery syndrome (FBSS) is a highly prevalent condition in patients after spine surgery. Although magnetic resonance imaging (MRI) is the gold standard for the diagnosis of epidural fibrosis, it is sometimes difficult to determine if epidural fibrosis contributes to radiculopathy. Herein, we share our experience in locating radiculopathy lesions using simultaneous positron emission tomography (PET)/MRI. 2-[¹⁸F]-FDG (¹⁸F-fluorodeoxyglucose) simultaneous PET/MRI maps of body glucose metabolism detected using PET can be used to correlate anatomical details provided by MRI to offer a very clear picture of neural inflammation due to extensive epidural fibrosis. More applications of 2-[¹⁸F]-FDG simultaneous PET/MRI in low back pain and other musculoskeletal diseases should be further investigated in the future.

Keywords: epidural fibrosis, magnetic resonance imaging, failed back surgery syndrome, positron emission tomography, case report

INTRODUCTION

Failed back surgery syndrome (FBSS) is defined as persistent back or leg pain after one or more lumbar disk surgeries (1). Treatment for FBSS is often ineffective because of the difficulty in identifying the etiology (2). Magnetic resonance imaging (MRI) is the gold standard for evaluating spine lesions; contrast-enhanced MRI can differentiate between epidural fibrosis, spinal stenosis, and disk herniation (3). Although substantial intra-observer and near-perfect inter-observer agreement have been achieved for the evaluation of epidural fibrosis using MR images (4), we are still unable to determine whether epidural fibrosis causes radiculopathy (5). Positron emission tomography (PET)/computed tomography(CT) has been previously used to detect peripheral nerve pathologies, including neurolymphomatosis and neuritis (6–8). However, to our knowledge, the PET-MR findings of radiculitis after laminectomy have not been reported. Studies using PET

to assess metabolic activity showed increased binding in the spinal cord and compressed nerve roots in patients with radicular pain (9). We present a patient with FBSS who presented with refractory back pain radiating to the right leg and for whom root entrapment by epidural fibrosis was observed using PET/MRI.

CASE REPORT

The patient was a 66-year-old woman with chronic lower back pain. She denied any history of having systemic diseases, such

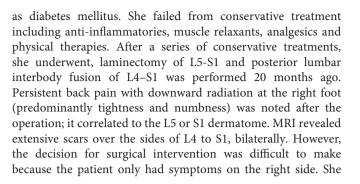

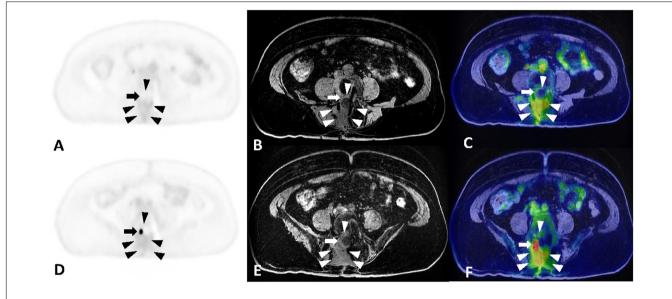

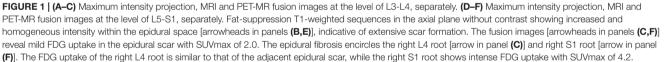

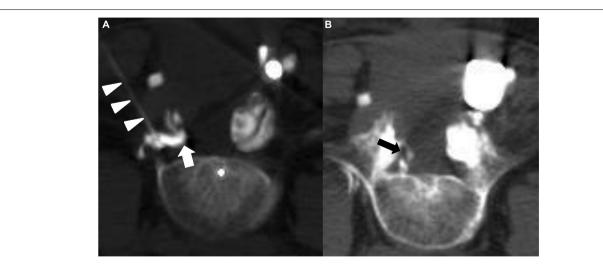

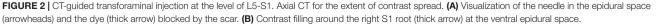

underwent right pedicle screw removal and decompression but did not have any improvement after surgery. She was also treated with radiofrequency ablation and nerve block, but the effect was only transient and it lasted less than one day. The lower back pain and right leg claudication worsened after 3 months, with a visual analog scale (VAS) score of 9. The patient visited our outpatient department due to persistent symptoms. 2-[¹⁸F]-FDG PET-MRI scans were arranged and performed on a 3T PET/MRI scanner (Signa PET/MRI, GE Healthcare, Waukesha, WI, United States), which combines 3T MRI with time-of-flight capable silicone photomultiplier-based PET. The result revealed a faint FDG uptake (standard uptake value [SUV] = 1-2) over the right lateral epidural scar at the level of L5/S1; the scar was located along the course of the right S1 root, which revealed a nodular FDG uptake (maximal SUV = 4.2). Multiple epidural scars were seen over the sides of L4 to S1, bilaterally; however, no abnormal FDG uptake other than at the right S1 root was observed. The tentative diagnosis was entrapment neuropathy secondary to epidural fibrosis (Figure 1). We arranged CTguided transforaminal injection of a lidocaine and contrast dye mixed injectate for the pre-operative diagnosis of right s1 root entrapment by an epidural scar (Figure 2). There was a good response to lidocaine injection for 2-3 hours, however, the symptoms recurred the following day. The diagnosis of epidural fibrosis with right S1 root entrapment was confirmed.

DISCUSSION

Failed back surgery syndrome has become a common problem in recent years, given the increasing rate of spine operations to treat back pain due to the aging population. It was found in a systematic review that the number of patients reporting recurrent back or leg pain after discectomy ranged from 5 to 36% (10). The post operative pain at the beginning can be caused by the degenerative changes, hematoma formation in the epidural or subdural space, infection, nerve injury. The progression of these etiologies can lead to formation of the epidural fibrosis, which worsened the symptoms due to traction of the fibrotic tissue on adjacent nerve roots. Epidural fibrosis is reported as a contributing factor to postoperative pain in 20-36% of FBSS cases (11). Although patients with extensive epidural fibrosis were shown to be 3.2 times more likely to experience recurrent radicular pain than those with less extensive epidural fibrosis in a previous study (4). we are still unable to determine whether radiculopathy is caused by epidural fibrosis (5).

Positron emission tomography is a sensitive tool for identifying hypermetabolic activity in cells, with broad utility in cancer surveys (12). PET has unique capabilities to provide quantitative information about the molecular and metabolic activity of tissues, but a higher resolution of anatomic information is needed to localize lesions (13). Hence, simultaneous PET/MRI has been more valuable because of the integration of metabolic activity and the detailed anatomy of the spinal root (9). Simultaneous PET/MRI provides better information about soft-tissue, spinal cord, and spinal disk abnormalities than PET/CT (14). The clinical applications of PET/MRI in the musculoskeletal system have been recently reported (13). A study reported the role of PET in identifying inflammation in peripheral nerves in various neuropathies (8) in which multiple epidural scars were seen over the sides of L4 to S1, bilaterally. However, these findings did not correlate with the patient's clinical symptoms. The decision for surgical intervention was difficult to make because of the difficulty in identifying the primary site of the radiculopathy. PET/MRI in our case revealed increased FDG uptake at the right S1 root, which was correlated to the epidural scar found entrapping the right S1 root on MRI. Epidural injections were administered using a fluoroscopic-guided transforaminal approach at the level of the involved nerve root to confirm the primary lesion, as described in a previous study.

In our case, contrast enhanced MRI was not performed. According to previous study (15), although contrast enhancement in MRI improved the visualization of nerve roots lying in scar tissue among 16% cases and better defined the extent of epidural fibrosis. However, it rarely altered final diagnosis. In our cases, the epidural fibrosis over was clearly defined in L3-L4 and L5-S1 with non-contrast MRI. But only PET/MRI revealed the distinct nerve root lesion. Study performed by Passavanti et al. (16) also concluded that Gadolinium enhanced MRI images compared with unenhanced MRI increased diagnostic confidence and agreement only in differentiating epidural fibrosis from disk herniation mainly in the first 6 months After 18 months, Gadolinium enhanced MRI did neither improve confidence nor agreement. In our case, the patient received the spine surgery 20 months before the PET/MRI scan. Therefore, whether performing a gadolinium MRI should show no difference.

Our case is the first to identify neural inflammation due to extensive epidural fibrosis after laminectomy. Using PET/MRI maps, body glucose metabolism detected using PET to correlate anatomical details provided by MRI can offer a very clear picture of the neural inflammation caused by extensive epidural fibrosis (9). In our experience, simultaneous PET/MRI can aid in the diagnosis of radiculitis in a patient with FBSS, not only for anatomic evaluation, but also for the metabolic assessment of the spinal roots in extensive epidural fibrosis.

DATA AVAILABILITY STATEMENT

The original contributions presented in the study are included in the article/**Supplementary Material**, further inquiries can be directed to the corresponding author.

ETHICS STATEMENT

The studies involving human participants were reviewed and approved by the Institutional Review Board of Tri-Service General Hospital. The patients/participants provided their written informed consent to participate in this study. Written informed consent was obtained from the individual(s) for the publication of any potentially identifiable images or data included in this article.

AUTHOR CONTRIBUTIONS

Y-HT and W-CC reviewed the literature and contributed to manuscript drafting and revision. G-SH analyzed and interpreted the imaging findings. C-TT and Y-CH were responsible for the revision of the manuscript. All authors issued final approval for the version to be submitted.

REFERENCES

- 1. Baber Z, Erdek MA. Failed back surgery syndrome: current perspectives. *J Pain Res.* (2016) 9:979–87. doi: 10.2147/jpr.S92776
- Rigoard P, Gatzinsky K, Deneuville JP, Duyvendak W, Naiditch N, Van Buyten JP, et al. Optimizing the management and outcomes of failed back surgery syndrome: a consensus statement on definition and outlines for patient assessment. *Pain Res Manag.* (2019) 2019:3126464. doi: 10.1155/2019/3126464
- Hussain A, Erdek M. Interventional pain management for failed back surgery syndrome. *Pain Pract.* (2014) 14:64–78. doi: 10.1111/papr.12035
- Ross JS, Obuchowski N, Modic MT. MR evaluation of epidural fibrosis: proposed grading system with intra- and inter-observer variability. *Neurol Res.* (1999) 21:S23–6. doi: 10.1080/01616412.1999.11758604
- Annertz M, Jönsson B, Strömqvist B, Holtås S. No relationship between epidural fibrosis and sciatica in the lumbar postdiscectomy syndrome. A study with contrast-enhanced magnetic resonance imaging in symptomatic and asymptomatic patients. *Spine (Phila Pa 1976)*. (1995) 20:449–53. doi: 10.1097/ 00007632-199502001-00007
- Roy SG, Parida GK, Tripathy S, Das CJ, Kumar R. Active leprosy neuritis detected on FDG PET/CT. *Clin Nucl Med.* (2018) 43:132–3. doi: 10.1097/rlu. 000000000001946
- Salm LP, Van der Hiel B, Stokkel MP. Increasing importance of 18F-FDG PET in the diagnosis of neurolymphomatosis. *Nucl Med Commun.* (2012) 33:907–16. doi: 10.1097/MNM.0b013e3283561881
- Xie X, Cheng B, Han X, Liu B. Findings of multiple neuritis on FDG PET/CT imaging. *Clin Nucl Med.* (2013) 38:67–9. doi: 10.1097/RLU.0b013e3182708916
- Albrecht DS, Ahmed SU, Kettner NW, Borra RJH, Cohen-Adad J, Deng H, et al. Neuroinflammation of the spinal cord and nerve roots in chronic radicular pain patients. *Pain*. (2018) 159:968–77. doi: 10.1097/j.pain. 000000000001171
- Parker SL, Mendenhall SK, Godil SS, Sivasubramanian P, Cahill K, Ziewacz J, et al. Incidence of low back pain after lumbar discectomy for herniated disc and its effect on patient-reported outcomes. *Clin Orthop Relat Res.* (2015) 473:1988–99. doi: 10.1007/s11999-015-4193-1
- Chan CW, Peng P. Failed back surgery syndrome. *Pain Med.* (2011) 12:577– 606. doi: 10.1111/j.1526-4637.2011.01089.x

ACKNOWLEDGMENTS

We would like to thank all colleagues and students who contributed to this study.

SUPPLEMENTARY MATERIAL

The Supplementary Material for this article can be found online at: https://www.frontiersin.org/articles/10.3389/fmed. 2022.860545/full#supplementary-material

- Tsurusaki M, Okada M, Kuroda H, Matsuki M, Ishii K, Murakami T. Clinical application of 18F-fluorodeoxyglucose positron emission tomography for assessment and evaluation after therapy for malignant hepatic tumor. J Gastroenterol. (2014) 49:46–56. doi: 10.1007/s00535-013-0 790-5
- Gholamrezanezhad A, Basques K, Batouli A, Matcuk G, Alavi A, Jadvar H. Clinical nononcologic applications of PET/CT and PET/MRI in musculoskeletal, orthopedic, and rheumatologic imaging. *AJR Am J Roentgenol.* (2018) 210:W245–63. doi: 10.2214/ajr.17. 18523
- Andersen KF, Jensen KE, Loft A. PET/MR imaging in musculoskeletal disorders. PET Clin. (2016) 11:453–63. doi: 10.1016/j.cpet.2016.05.007
- Murray JG, Stack JP, Ennis JT, Behan M. Digital subtraction in contrastenhanced MR imaging of the postoperative lumbar spine. *AJR Am J Roentgenol.* (1994) 162:893–8. doi: 10.2214/ajr.162.4.8141014
- Passavanti Z, Leschka S, Wildermuth S, Forster T, Dietrich TJ. Differentiating epidural fibrosis from disc herniation on contrast-enhanced and unenhanced MRI in the postoperative lumbar spine. *Skeletal Radiol.* (2020) 49:1819–27. doi: 10.1007/s00256-020-03488-8

Conflict of Interest: The authors declare that the research was conducted in the absence of any commercial or financial relationships that could be construed as a potential conflict of interest.

Publisher's Note: All claims expressed in this article are solely those of the authors and do not necessarily represent those of their affiliated organizations, or those of the publisher, the editors and the reviewers. Any product that may be evaluated in this article, or claim that may be made by its manufacturer, is not guaranteed or endorsed by the publisher.

Copyright © 2022 Tsai, Huang, Tang, Chang and Hsu. This is an open-access article distributed under the terms of the Creative Commons Attribution License (CC BY). The use, distribution or reproduction in other forums is permitted, provided the original author(s) and the copyright owner(s) are credited and that the original publication in this journal is cited, in accordance with accepted academic practice. No use, distribution or reproduction is permitted which does not comply with these terms.