



Case Report: Favorable Response and Manageable Toxicity to the Combination of Camrelizumab, Oxaliplatin, and Oral S-1 in a Patient With Advanced Epstein–Barr Virus-Associated Gastric Cancer

Some pertinent studies have demonstrated that Epstein-Barr virus-associated gastric

cancer (EBVaGC) patients showed a favorable clinical outcome to immunotherapy and

Epstein-Barr virus (EBV)-positive status might be a potential biomarker for

immunotherapy in gastric cancer (GC). However, knowledge of given exposure to

EBVaGC to the first-line immunotherapy is largely inadequate. Moreover, whether

camrelizumab can be as effective as other PD-1 inhibitors in the treatment of advanced

EBVaGC has not been reported. We report a case of advanced EBVaGC patient with a

positive expression of PD-L1, enriched PD-L1+CD68+macrophages, and high TMB who

had a long-term partial response and manageable toxicity to the combined approach of

camrelizumab (a novel PD-1 inhibitor) and oxaliplatin plus oral S-1 (SOX). As the first-line treatment of advanced EBVaGC patients, camrelizumab combined with SOX regimen

may provide a novel combined approach with favorable response and manageable safety.

Combination of multiple biomarkers could have a higher effective predictive capacity to

immunotherapy. Integrated treatment (chemo-immunotherapy and radiotherapy) might

be the optimal strategy for patients with oligometastasis. It deserves prospective research

Keywords: EBV-associated gastric cancer, camrelizumab, immunotherapy, programmed cell death ligand-1 (PD-

Gastric cancer (GC) remains a significant burden worldwide with an estimated 1,089,103 new cases

and 768,793 deaths in 2020 (1). The prognosis and survival are much worse for advanced GC. Based

been adopted as the first-line treatment for advanced GC patients with HER2 overexpression

negative and PD-L1 CPS ≥5 in the NCCN guideline (3). Epstein-Barr virus-associated gastric

Wanrui Lv^{\dagger} , Ke Cheng[†], Xiaofen Li, Lusi Feng, Hancong Li, Jia Li, Chen Chang and Dan Cao^{*}

Department of Medical Oncology, Cancer Center, West China Hospital, Sichuan University, Chengdu, China

Edited by:

OPEN ACCESS

Yanhong Deng, The Sixth Affiliated Hospital of Sun Yatsen University, China

Reviewed by:

Jun Nishikawa, Yamaguchi University, Japan Bing Luo, Qingdao University, China

*Correspondence:

Dan Cao caodan316@163.com [†]These authors have contributed

equally to this work

Specialty section:

This article was submitted to Cancer Immunity and Immunotherapy, a section of the journal Frontiers in Oncology

Received: 16 August 2021 Accepted: 20 December 2021 Published: 13 January 2022

Citation:

Lv W, Cheng K, Li X, Feng L, Li H, Li J, Chang C and Cao D (2022) Case Report: Favorable Response and Manageable Toxicity to the Combination of Camrelizumab, Oxaliplatin, and Oral S-1 in a Patient With Advanced Epstein–Barr Virus-Associated Gastric Cancer. Front. Oncol. 11:759652. doi: 10.3389/fonc.2021.759652

Frontiers in Oncology | www.frontiersin.org

on the CheckMate 649 trial (2), nivolumab combined with fluoropyrimidine and oxaliplatin has

to further validate the efficacy.

INTRODUCTION

L1) positive, favorable response, manageable toxicity

cancer (EBVaGC), as one of four subtypes of gastric carcinoma, accounts for ~9% of GC (4, 5). Although very limited data in EBVaGCs are known, some pertinent studies have demonstrated that EBVaGC patients showed a favorable clinical outcome to immunotherapy and EBV-positive status might be a potential biomarker for immunotherapy in GC. Kim et al. showed a striking result that compared with the overall response rate (ORR) of 85.7% in microsatellite instability-high metastatic gastric cancer (mGC), ORR in EBV-positive mGC is 100% (6). In a prospective observational study, 66.7% of EBVaGC patients showed a partial response (PR) after combined immunotherapy (7). Plausible explanations contributing to favorable efficacy of the anti-PD-1 antibody in EBVaGC mainly involve the EBVrelated cancer-intrinsic characteristics, including the tumorassociated immune cell-rich phenotype as well as the overexpression of PD-L1. Since late-stage EBVaGC patients receiving treatments only comprise ~3% of GC cases, knowledge of given exposure to EBVaGC to the first-line immunotherapy is largely inadequate. Trials of applying nivolumab and pembrolizumab to the first-line treatment of advanced GC have been carried out one after another and achieved corresponding success (2, 8). Whether the aforementioned observations in these anti-PD-1 antibodies may analogously be extended to advanced GC treated with camrelizumab, especially EBVaGC, has not been reported. We herein report a case of a metastatic EBVaGC patient with an overexpression of PD-L1, enriched PD-L1+CD68+macrophages, and high TMB who had early tumor shrinkage, deep response, long-term duration of response, and manageable toxicity to camrelizumab, a novel PD-1 blockade, in combination with standard chemotherapy as a first-line setting.

CASE PRESENTATION

A 56-year-old Chinese woman was admitted to our hospital emergency room in September 2020 with repeat fatigue, abdominal distension, and melena for 1 month. Abdominal computerized tomography (CT) suggested obviously uneven thickening and strengthening of the gastric body and gastric antrum wall, possibly accompanied by ulcers and multiple lymph nodes adjacent to the stomach enlarged. Gastroscopic examination revealed a giant ulcerative lesion located in the posterior wall of the gastric antrum, with the invasion of stomach angle and pylorus. Subsequent pathological examination of the biopsy showed poorly differentiated adenocarcinoma. On September 19, 2020, she underwent radical gastrectomy for distal gastric cancer and D2 lymphadenectomy. Pathohistological results of distal gastric cancer resection showed that the tumor was poorly differentiated adenocarcinoma with lymphoid stroma component (Figure 1), without any cancer in the surgical margin and metastasis to regional lymph nodes. An EBV-encoded RNA (EBER) assay demonstrated strong positive staining parallel to the tumor harboring EBV infection (Figure 1). Meanwhile, the immunohistochemistry indicated that MLH1, MSH2, MSH6, and PMS2 were overexpressed (pMMR) and human epidermal growth factor receptor 2 (HER2) was not amplified. The tumor was confirmed

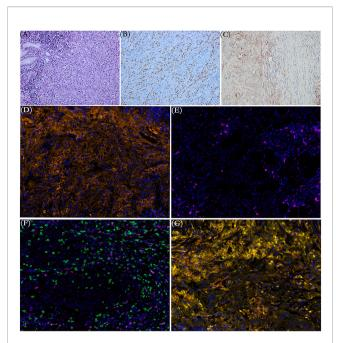

FIGURE 1 | (A) Representative pathological image of gastric mass magnifications shows intense infiltrate of lymphocytes within the primary tumor (hematoxylin and eosin). (B) The brown cells in EBER-ISH ×200 magnification images are the cells harboring EBV infection (EBV-encoded small RNA *in situ* hybridization, EBER-ISH). (C) Immunohistochemical staining indicated broadly positive programmed death-ligand 1 (PD-L1) expression in the primary tumor. (D–G) Multiplex immunohistochemical analysis from a variety of cells in the tumor microenvironment. (D) PD-L1+ cells (orange).
(E) PD-1+ cells (purple). (F) CD8+T cells (green). (G) PD-L1+ CD68+ macrophages (yellow). Original magnification ×200.

as pT4bN0M0 poorly gastric antrum differentiated adenocarcinoma with lymphoid stroma component (EBER-ISH+ and HER2-). The outcomes of next-generation sequencing (NGS) verified fifteen gene mutations (**Table 1**), a high tumor mutation burden (TMB) with 10.8 Muts/Mb, and microsatellite stable (MSS)

TABLE 1 | The fifteen gene mutations of the patient.

Gene	Mutations	Mutation abundance (%)
PIK3CA	c.1634A>C p.E545A	10.93%
ABL1	c.3010C>T p.P1004S	8.51%
ARID1B	c.4296G>A p.M1432I	10.41%
CASP8	c.1414C>T p.R472*	10.86%
EPHA5	c.414C>A p.N138K	8.84%
FBXW7	c.1258C>T p.H420Y	8.79%
JAK2	c.1258C>T p.H420Y	8.79%
MLH3	c.1258C>T p.H420Y	11.7%
MYCL	c.1034C>T p.S345F	9.8%
NF2	c.1034C>T p.S345F	19.7%
PTPN11	c.1508G>T p.G503V	19.7%
RAD21	c.335A>C p.E112A	10.27%
RICTOR	c.872C>T p.T291I	2.16%
SOX9	c.872C>T p.T291I	0.46%
TET2	c.5059C>T p.Q1687*	0.69%

means the termination codons. c.5059C>T p.Q1687 :aminoacids changes from Glutarnine(Q) to termination codons (*).

status. Immunohistochemical (IHC) data of the tumor tissue suggested that the positive expression of PD-L1 protein and the tumor proportion score (TPS) was 70% and the combined positive score (CPS) was 75 (Figure 1). The immune microenvironment was examined by multiplex immunohistochemical staining and quantitative analysis (Figure 1 and Table 2). Two months after the operation, abdominal CT showed enlargement of mass located in the gastrocolic ligament (Figure 2), which indicated metastatic lymph node (LN). Oxaliplatin 200 mg on day 1 plus oral S-1 60 mg twice a day, from days 1 to 14, along with camrelizumab 200 mg on day 1, repeated every 3 weeks, was administered as first-line treatment. Then, radiographic evaluation was performed every 8 weeks by enhanced CT. The significant resolution of the lymph node was observed after two cycles' exposure of regimen SOX combined with camrelizumab, and the best efficacy evaluation was PR based on RECIST 1.1. Early tumor shrinkage was observed after 8 weeks, and persistent shrinkage of LN was achieved after 4 cycles (Figure 2). From then on, she had been exposed to SOX combined with camrelizumab up to 8 months and still achieved continuous PR. Moreover, the quality of life of the patient was good. Chemotherapy-associated AEs (grade 1 nausea, vomit and grade 2 anemia, grade 2 decreased neutrophil count, and decreased white blood cell count) were observed, and grade 1 reactive cutaneous capillary endothelial proliferation (RCCEP) was presented without any other immune-related adverse event. After 7 cycles' SOX plus camrelizumab, the lesion was still unresectable due to whole abdominal adhesions. After multidisciplinary team (MDT) consultation, the patient underwent external-beam radiotherapy

TABLE 2 | Tumor-infiltrating immune cell test results.

Test indicators (multiplex IHC)	Test result +(10.59%)
CD8+ T cells	
PD-1+ cells	+(1.07%)
CD8+PD-1+ T cells	+(0.33%)
CD68+ macrophage cells	+(38.71%)
CD68+PD-L1+ macrophage	+(28.83%)

(EBRT) and received 50 Gy/25 fractions. She received S-1 and camrelizumab as the maintenance therapy up to 10 cycles followed by EBRT. Tumor is gradually and continuously shrinking in the latest visit and in deep response with a >80% decrease in size (**Figure 2**). Until now, PFS reached at least 12 months and the duration of response was beyond 10 months with manageable toxicity.

DISCUSSION

Searching for electrical databases, few clinical studies have focused on camrelizumab combined with chemotherapy as a first-line setting for gastric cancer, let alone for EBVaGC. As far as we know, this is the first report to show long-term response and safety of camrelizumab combined with chemotherapy in the first-line treatment of advanced EBVaGC. The cancer of the patient shown in this case quickly metastasized in a short period of time after the operation, which reflected the high degree of malignancy and poor biological behavior of the tumor. Then, early tumor shrinkage to PR was observed after two cycles' exposure of camrelizumab combined with SOX regimen and persistency of response was observed. Notably, the median OS was 13.1 months in the nivolumab-plus-chemotherapy arm (patients with PD-L1 CPS ≥5) and the median PFS was 7.7 months (95% CI 7.0-9.2) with nivolumab plus chemotherapy in the CheckMate 649 study (2), in contrast, the PFS benefit (beyond 12 months) was more prominent in our case, which could be translated into a long-term survival benefit for this patient. The favorable responses of this patient may attribute to the unique characteristics of EBV-related cancers. Enriched tumor-infiltrating immune cells (lymphocyte and tumor-associated macrophages) exist in the EBVaGC microenvironment (9, 10). The density of CD68+macrophages was significantly higher in EBVaGC patients compared to Epstein-Barr virus-negative gastric cancer (EBVnGC), which was positively correlated with the expression rate of PD-L1 (11, 12). Compared with EBVnGC, the density of

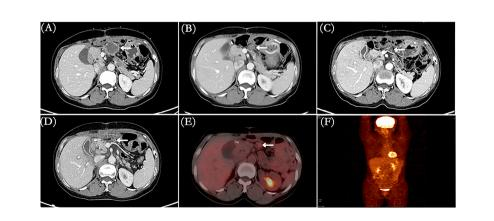

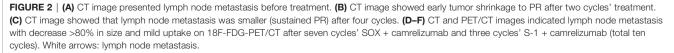

PD-L1+ tumor infiltrating immune cells was significantly greater in EBVaGC (10). Interestingly, several studies have shown that the quantity of PD-L1+CD68+macrophage may serve as an independent prognostic factor for survival or be significantly associated with favorable outcome to immunotherapy-based treatment in other malignancies, such as non-small-cell lung cancer, testicular lymphoma, and breast cancer (13-15). Hence, the quantity of PD-L1+CD68+macrophage may also serve as both an independent prognostic factor of EBVaGC and an effective predictor of EBVaGC in immunotherapy. Concordantly, through multiplex immunohistochemistry (mIHC), numerous infiltrated CD8+T lymphocytes and CD68+PD-L1+macrophages were observed in our case (Figure 1 and Table 2), which provides a good antitumor environment. Next, the high levels of PD-L1 in cancer cells and inflammatory cells may be another interpretation for favorable outcomes (10). As the interaction of PD-L1 in cancer cells and programmed cell death protein 1 (PD-1) on the surface of T-cells enables tumor cells to escape from antitumor immunity, the high expression of PD-L1 in EBVaGC can be considered to be related to tumor progression (16). Accordingly, treatment with anti-PD-1/PD-L1 may prevent this interaction, thereby restoring the immune response against cancer cells. Thirdly, the high TMB in this patient may also play an important role in favorable outcomes. Although the predictive role of TMB in immunotherapy is still controversial, many immune-based studies indicated that due to its influence to invigoration of immune cells, patients with high TMB showed better curative effect to immune checkpoint inhibitors (ICIs) than those with non-high-TMB (6, 17).

Camrelizumab, a novel PD-1 inhibitor, possesses the characteristics of lower IC50 and EC50 values, increased affinity, and higher PD-1 receptor occupancy rate (>85%), which results in enhanced antitumor activity, compared to other PD-1 inhibitors (18, 19). Furthermore, camrelizumab showed impressive efficacy and manageable toxicity in a wide spectrum of solid tumors, including Hodgkin lymphoma (20), Bcell lymphoma (21), esophageal squamous cell carcinoma (22), gastric and gastroesophageal junction cancer (23), hepatocellular carcinoma (23), nasopharyngeal cancer, and non-squamous, non-small cell lung cancer (24). Hence, the possibility of longterm tolerance coming from low toxicity should be taken into account. No serious adverse events have been shown during the treatment outside of grade 1 nausea and vomit, grade 2 anemia, decreased neutrophil count, and decreased white blood cell count, which were more prone to chemotherapy-related toxicities. Under prolonged exposure to camrelizumab, mild RCCEPs were observed without any other immune-related adverse event. Further follow-up is needed.

The complexity of the relationship between cancer and the immune system renders it difficult to identify a single predictive biomarker. Although favorable clinical outcomes were observed in patients with EBV-negative PD-L1 positive treated with chemotherapy plus PD-L1 antibody in a published study (25), PD-L1 expression levels might not be a robust predictor for anti-PD-1/PD-L1 therapies in GC (25–27). Commonly, EBVaGC patients showed a favorable clinical outcome to immunotherapy,

and almost EBV+GC cases presented high PD-L1 CPS (28, 29), just as this patient with CPS = 75, and this phenomenon was seldom seen in EBVnGC. Hence, we believed that the EBV-positive status might be a superior predictor than PD-L1 for immunotherapy in GC (7, 30). Could the combination of different factors become a more accurate biomarker? High PD-L1, enriched PD-L1+CD68 +macrophages, and high TMB were presented in this patient with EBVaGC. Combination of multiple biomarkers could have a higher efficacy predictive capacity to immunotherapy. This speculation was consistent with a previous study in which 3 patients with EBVaGC showing PR were PD-L1 positive and at the last follow-up, their durations of the response were 13.8, 18, and 10 months, respectively (7), whose finding highlighted the long-lasting nature of immunotherapy. This assumption requires further large-scale clinical trials for verification.

To our knowledge, this is the first case with high PD-L1 (TPS = 70%, CPS = 75), enriched PD-L1+CD68+macrophages (28.83%), and high TMB (10.8 Muts/Mb). EBVaGC was treated with camrelizumab combined with oxaliplatin and S-1 as the first-line therapy. Early tumor shrinkage, deep response, durable PFS, and manageable toxicities were exhibited. Moreover, multidisciplinary approaches-camrelizumab plus SOX (induction therapy), radiotherapy (local therapy), and camrelizumab plus S-1 (maintenance therapy)-might be the more suitable integrated treatment for this patient with oligometastatic lesion. It remained unclear, however, whether prominent PD-L1+CD68+macrophages were a common finding in EBVaGC or just for our patient. Next, cross talk among PD-L1+CD68+macrophages, T cells, and cancer cells was unknown. Additionally, repeated mIHC examinations, although better, were difficult to apply in real-world clinical practice.

In conclusion, the present study suggests that camrelizumab combined with SOX might be a promising and well-tolerated regimen as the first-line treatment in metastatic EBVaGC with high PD-L1 CPS and enriched PD-L1+CD68+macrophages in the tumor microenvironment. For a highly heterogeneous malignancy, we recommend gene sequencing and multiplex immunohistochemical to find a new strategy. It deserves prospective research to further validate the efficacy.

DATA AVAILABILITY STATEMENT

The original contributions presented in the study are included in the article/supplementary material. Further inquiries can be directed to the corresponding author.

ETHICS STATEMENT

The studies involving human participants were reviewed and approved by West China Hospital of Sichuan University Biomedical Research Ethics Committee. The patients/ participants provided their written informed consent to participate in this study. Written informed consent was obtained from the individual(s) for the publication of any potentially identifiable images or data included in this article.

AUTHOR CONTRIBUTIONS

XL and HL performed the radiological analysis of CT images. LF, CC, and JL collected the clinical data. WL and KC wrote the first

REFERENCES

- Sung H, Ferlay J, Siegel RL, Laversanne M, Soerjomataram I, Jemal A, et al. Global Cancer Statistics 2020: GLOBOCAN Estimates of Incidence and Mortality Worldwide for 36 Cancers in 185 Countries. *CA: Cancer J Clin* (2021) 71(3):209–49. doi: 10.3322/caac.21660
- Janjigian YY, Shitara K, Moehler M, Garrido M, Salman P, Shen L, et al. First-Line Nivolumab Plus Chemotherapy Versus Chemotherapy Alone for Advanced Gastric, Gastro-Oesophageal Junction, and Oesophageal Adenocarcinoma (CheckMate 649): A Randomised, Open-Label, Phase 3 Trial. *Lancet (London England)* (2021) 398(10294):27–40. doi: 10.1016/s0140-6736(21)00797-2
- Gastric Cancer, Version 5.2021, NCCN Clinical Practice Guidelines in Oncology (2021). Available at: https://www.nccn.org/professionals/ physician_gls/pdf/gastric.pdf.
- Murphy G, Pfeiffer R, Camargo MC, Rabkin CS. Meta-Analysis Shows That Prevalence of Epstein-Barr Virus-Positive Gastric Cancer Differs Based on Sex and Anatomic Location. *Gastroenterology* (2009) 137(3):824–33. doi: 10.1053/ j.gastro.2009.05.001
- Zhang W. TCGA Divides Gastric Cancer Into Four Molecular Subtypes: Implications for Individualized Therapeutics. *Chin J Cancer* (2014) 33 (10):469–70. doi: 10.5732/cjc.014.10117
- Kim H, Hong JY, Lee J, Park SH, Park JO, Park YS, et al. Clinical Sequencing to Assess Tumor Mutational Burden as a Useful Biomarker to Immunotherapy in Various Solid Tumors. *Ther Adv Med Oncol* (2021) 13:1758835921992992. doi: 10.1177/1758835921992992
- Xie T, Liu Y, Zhang Z, Zhang X, Gong J, Qi C, et al. Positive Status of Epstein-Barr Virus as a Biomarker for Gastric Cancer Immunotherapy: A Prospective Observational Study. *J Immunother (Hagerstown Md: 1997)* (2020) 43 (4):139–44. doi: 10.1097/cji.00000000000316
- Shitara K, Van Cutsem E, Bang YJ, Fuchs C, Wyrwicz L, Lee KW, et al. Efficacy and Safety of Pembrolizumab or Pembrolizumab Plus Chemotherapy vs Chemotherapy Alone for Patients With First-Line, Advanced Gastric Cancer: The KEYNOTE-062 Phase 3 Randomized Clinical Trial. *JAMA Oncol* (2020) 6(10):1571–80. doi: 10.1001/jamaoncol.2020.3370
- Grogg KL, Lohse CM, Pankratz VS, Halling KC, Smyrk TC. Lymphocyte-Rich Gastric Cancer: Associations With Epstein-Barr Virus, Microsatellite Instability, Histology, and Survival. *Modern Pathol: An Off J United States Can Acad Pathol Inc* (2003) 16(7):641–51. doi: 10.1097/01.Mp.0000076980.73826.C0
- Derks S, Liao X, Chiaravalli AM, Xu X, Camargo MC, Solcia E, et al. Abundant PD-L1 Expression in Epstein-Barr Virus-Infected Gastric Cancers. Oncotarget (2016) 7(22):32925–32. doi: 10.18632/oncotarget.9076
- Jia X, Guo T, Li Z, Zhang M, Feng Y, Dong B, et al. Clinicopathological and Immunomicroenvironment Characteristics of Epstein-Barr Virus-Associated Gastric Cancer in a Chinese Population. *Front Oncol* (2020) 10:586752. doi: 10.3389/fonc.2020.586752
- Wang YL, Gong Y, Lv Z, Li L, Yuan Y. Expression of PD1/PDL1 in Gastric Cancer at Different Microsatellite Status and its Correlation With Infiltrating Immune Cells in the Tumor Microenvironment. J Cancer (2021) 12(6):1698– 707. doi: 10.7150/jca.40500
- Liu Y, Zugazagoitia J, Ahmed FS, Henick BS, Gettinger SN, Herbst RS, et al. Immune Cell PD-L1 Colocalizes With Macrophages and Is Associated With Outcome in PD-1 Pathway Blockade Therapy. *Clin Cancer Res: An Off J Am Assoc Cancer Res* (2020) 26(4):970–7. doi: 10.1158/1078-0432.Ccr-19-1040

draft of the manuscript. DC wrote the sections of the manuscript. All authors contributed to the article and approved the submitted version.

FUNDING

This research was partly supported by Sichuan Province Health Planning Committee Research Project (No. 19PJ083).

- Pollari M, Brück O, Pellinen T, Vähämurto P, Karjalainen-Lindsberg ML, Mannisto S, et al. PD-L1(+) Tumor-Associated Macrophages and PD-1(+) Tumor-Infiltrating Lymphocytes Predict Survival in Primary Testicular Lymphoma. *Haematologica* (2018) 103(11):1908–14. doi: 10.3324/haematol. 2018.197194
- Wang J, Browne L, Slapetova I, Shang F, Lee K, Lynch J, et al. Multiplexed Immunofluorescence Identifies High Stromal CD68(+)PD-L1(+) Macrophages as a Predictor of Improved Survival in Triple Negative Breast Cancer. Sci Rep (2021) 11(1):21608. doi: 10.1038/s41598-021-01116-6
- Cho J, Kang MS, Kim KM. Epstein-Barr Virus-Associated Gastric Carcinoma and Specific Features of the Accompanying Immune Response. J Gastric Cancer (2016) 16(1):1–7. doi: 10.5230/jgc.2016.16.1.1
- Wei XL, Xu JY, Wang DS, Chen DL, Ren C, Li JN, et al. Baseline Lesion Number as an Efficacy Predictive and Independent Prognostic Factor and its Joint Utility With TMB for PD-1 Inhibitor Treatment in Advanced Gastric Cancer. *Ther Adv Med Oncol* (2021) 13:1758835921988996. doi: 10.1177/ 1758835921988996
- Lickliter JD, Gan HK, Voskoboynik M, Arulananda S, Gao B, Nagrial A, et al. A First-In-Human Dose Finding Study of Camrelizumab in Patients With Advanced or Metastatic Cancer in Australia. *Drug Design Dev Ther* (2020) 14:1177–89. doi: 10.2147/dddt.S243787
- Mo H, Huang J, Xu J, Chen X, Wu D, Qu D, et al. Safety, Anti-Tumour Activity, and Pharmacokinetics of Fixed-Dose SHR-1210, an Anti-PD-1 Antibody in Advanced Solid Tumours: A Dose-Escalation, Phase 1 Study. *Br J Cancer* (2018) 119(5):538–45. doi: 10.1038/s41416-018-0100-3
- Nie J, Wang C, Liu Y, Yang Q, Mei Q, Dong L, et al. Addition of Low-Dose Decitabine to Anti-PD-1 Antibody Camrelizumab in Relapsed/Refractory Classical Hodgkin Lymphoma. J Clin Oncol: Off J Am Soc Clin Oncol (2019) 37 (17):1479–89. doi: 10.1200/jco.18.02151
- 21. Mei Q, Zhang W, Liu Y, Yang Q, Rasko JEJ, Nie J, et al. Camrelizumab Plus Gemcitabine, Vinorelbine, and Pegylated Liposomal Doxorubicin in Relapsed/Refractory Primary Mediastinal B-Cell Lymphoma: A Single-Arm, Open-Label, Phase II Trial. *Clin Cancer Res: An Off J Am Assoc Cancer Res* (2020) 26(17):4521–30. doi: 10.1158/1078-0432.Ccr-20-0514
- Huang J, Xu J, Chen Y, Zhuang W, Zhang Y, Chen Z, et al. Camrelizumab Versus Investigator's Choice of Chemotherapy as Second-Line Therapy for Advanced or Metastatic Oesophageal Squamous Cell Carcinoma (ESCORT): A Multicentre, Randomised, Open-Label, Phase 3 Study. *Lancet Oncol* (2020) 21(6):832–42. doi: 10.1016/s1470-2045(20)30110-8
- 23. Xu J, Zhang Y, Jia R, Yue C, Chang L, Liu R, et al. Anti-PD-1 Antibody SHR-1210 Combined With Apatinib for Advanced Hepatocellular Carcinoma, Gastric, or Esophagogastric Junction Cancer: An Open-Label, Dose Escalation and Expansion Study. *Clin Cancer Res: An Off J Am Assoc Cancer Res* (2019) 25(2):515–23. doi: 10.1158/1078-0432.Ccr-18-2484
- 24. Fang W, Yang Y, Ma Y, Hong S, Lin L, He X, et al. Camrelizumab (SHR-1210) Alone or in Combination With Gemcitabine Plus Cisplatin for Nasopharyngeal Carcinoma: Results From Two Single-Arm, Phase 1 Trials. *Lancet Oncol* (2018) 19(10):1338–50. doi: 10.1016/s1470-2045(18)30495-9
- 25. Kawazoe A, Yamaguchi K, Yasui H, Negoro Y, Azuma M, Amagai K, et al. Safety and Efficacy of Pembrolizumab in Combination With S-1 Plus Oxaliplatin as a First-Line Treatment in Patients With Advanced Gastric/ Gastroesophageal Junction Cancer: Cohort 1 Data From the KEYNOTE-659 Phase IIb Study. *Eur J Cancer (Oxford England: 1990)* (2020) 129:97–106. doi: 10.1016/j.ejca.2020.02.002

- 26. Kang YK, Boku N, Satoh T, Ryu MH, Chao Y, Kato K, et al. Nivolumab in Patients With Advanced Gastric or Gastro-Oesophageal Junction Cancer Refractory to, or Intolerant of, at Least Two Previous Chemotherapy Regimens (ONO-4538-12, ATTRACTION-2): A Randomised, Double-Blind, Placebo-Controlled, Phase 3 Trial. *Lancet (Lond Engl)* (2017) 390 (10111):2461–71. doi: 10.1016/s0140-6736(17)31827-5
- 27. Bang YJ, Ruiz EY, Van Cutsem E, Lee KW, Wyrwicz L, Schenker M, et al. Randomised Trial of Avelumab Versus Physician's Choice of Chemotherapy as Third-Line Treatment of Patients With Advanced Gastric or Gastro-Oesophageal Junction Cancer: Primary Analysis of JAVELIN Gastric 300. Ann Oncol: Off J Eur Soc Med Oncol (2018) 29(10):2052–60. doi: 10.1093/annonc/mdy264
- Yang J, Liu Z, Zeng B, Hu G, Gan R. Epstein-Barr Virus-Associated Gastric Cancer: A Distinct Subtype. *Cancer Lett* (2020) 495:191–9. doi: 10.1016/ j.canlet.2020.09.019
- Naseem M, Barzi A, Brezden-Masley C, Puccini A, Berger MD, Tokunaga R, et al. Outlooks on Epstein-Barr Virus Associated Gastric Cancer. *Cancer Treat Rev* (2018) 66:15–22. doi: 10.1016/j.ctrv.2018.03.006
- Kim ST, Cristescu R, Bass AJ, Kim KM, Odegaard JI, Kim K, et al. Comprehensive Molecular Characterization of Clinical Responses to PD-1

Inhibition in Metastatic Gastric Cancer. *Nat Med* (2018) 24(9):1449–58. doi: 10.1038/s41591-018-0101-z

Conflict of Interest: The authors declare that the research was conducted in the absence of any commercial or financial relationships that could be construed as a potential conflict of interest.

Publisher's Note: All claims expressed in this article are solely those of the authors and do not necessarily represent those of their affiliated organizations, or those of the publisher, the editors and the reviewers. Any product that may be evaluated in this article, or claim that may be made by its manufacturer, is not guaranteed or endorsed by the publisher.

Copyright © 2022 Lv, Cheng, Li, Feng, Li, Li, Chang and Cao. This is an open-access article distributed under the terms of the Creative Commons Attribution License (CC BY). The use, distribution or reproduction in other forums is permitted, provided the original author(s) and the copyright owner(s) are credited and that the original publication in this journal is cited, in accordance with accepted academic practice. No use, distribution or reproduction is permitted which does not comply with these terms.