

## Case Report: Optic Atrophy and Nephropathy With m.13513G>A/ MT-ND5 mtDNA Pathogenic Variant

Valentina Barone<sup>1</sup>, Chiara La Morgia<sup>2</sup>, Leonardo Caporali<sup>2</sup>, Claudio Fiorini<sup>2</sup>, Michele Carbonelli<sup>1</sup>, Laura Ludovica Gramegna<sup>1,2</sup>, Fiorina Bartiromo<sup>1,2</sup>, Caterina Tonon<sup>1,2</sup>, Luca Morandi<sup>1,2</sup>, Rocco Liguori<sup>1,2</sup>, Aurelia Petrini<sup>3</sup>, Rachele Brugnano<sup>4</sup>, Rachele Del Sordo<sup>5</sup>, Carla Covarelli<sup>5</sup>, Manrico Morroni<sup>6</sup>, Raffaele Lodi<sup>1,2</sup> and Valerio Carelli<sup>1,2\*</sup>

<sup>1</sup>Department of Biomedical and Neuromotor Sciences (DIBINEM), Alma Mater Studiorum-University of Bologna, Bologna, Italy, <sup>2</sup>IRCCS Istituto delle Scienze Neurologiche di Bologna, Bologna, Italy, <sup>3</sup>Nephrology Division, "S. Giovanni Battista Nuovo" Hospital, Foligno, Italy, <sup>4</sup>Department of Nephrology and Dialysis, S. Maria della Misericordia Hospital, Perugia, Italy, <sup>5</sup>Department of Medicine and Surgery, Section of Anatomic Pathology and Hystology, Medical School, University of Perugia, Perugia, Italy, <sup>6</sup>Department of Experimental and Clinical Medicine, Section of Neuroscience and Cell Biology, School of Medicine, Università Politecnica delle Marche, Ancona, Italy

#### **OPEN ACCESS**

#### Edited by:

Massimo Zeviani, University of Padua, Italy

#### Reviewed by:

Julio Montoya, University of Zaragoza, Spain Daria Diodato, Bambino Gesù Children's Hospital (IRCCS), Italy

> \*Correspondence: Valerio Carelli valerio.carelli@unibo.it

#### Specialty section:

This article was submitted to Genetics of Common and Rare Diseases, a section of the journal Frontiers in Genetics

> Received: 01 March 2022 Accepted: 21 April 2022 Published: 03 June 2022

#### Citation:

Barone V, La Morgia C, Caporali L, Fiorini C, Carbonelli M, Gramegna LL, Bartiromo F, Tonon C, Morandi L, Liguori R, Petrini A, Brugnano R, Del Sordo R, Covarelli C, Morroni M, Lodi R and Carelli V (2022) Case Report: Optic Atrophy and Nephropathy With m.13513G>A/MT-ND5 mtDNA Pathogenic Variant. Front. Genet. 13:887696. doi: 10.3389/fgene.2022.887696 Isolated complex I deficiency represents the most common mitochondrial respiratory chain defect involved in mitochondrial disorders. Among these, the mitochondrial DNA (mtDNA) m.13513G>A pathogenic variant in the NADH dehydrogenase 5 subunit gene (MT-ND5) has been associated with heterogenous manifestations, including phenotypic overlaps of mitochondrial encephalomyopathy with lactic acidosis and stroke-like episodes, Leigh syndrome, and Leber's hereditary optic neuropathy (LHON). Interestingly, this specific mutation has been recently described in patients with adult-onset nephropathy. We, here, report the unique combination of LHON, nephropathy, sensorineural deafness, and subcortical and cerebellar atrophy in association with the m.13513G>A variant.

Keywords: LHON, Mitochondrial nephropathy, m.13513G>A mutation, MT-ND5, cerebellum

## INTRODUCTION

Mitochondrial diseases (MDs) constitute a heterogenous group of rare diseases characterized by frequent multisystemic involvement and pleomorphic clinical manifestations. Mitochondria are crucial for tissues and organs with a high energy demand, including the central nervous system and in particular the neural retina and organs such as the kidney and liver (La Morgia et al., 2020). Primary kidney disorders in MDs are more frequently reported in children than in adults, and their typical manifestations include both tubular disorders and glomerulopathies (Emma et al., 2016).

The most important causes of focal segmental glomerulosclerosis (FSGS) are represented by defects in coenzyme Q10 biosynthesis due to nuclear DNA mutations and the m.3243A>G mutation affecting the mtDNA-encoded tRNA-Leu gene (Emma et al., 2016). Kidney involvement was recently described in association with SSBP1 gene mutations, leading to mtDNA depletion and expressing a complex phenotype, which may include optic atrophy, foveopathy and retinal dystrophy, sensorineural deafness, myopathy, and kidney failure, requiring transplantation (Del Dotto et al., 2020).

Mitochondrial nephropathy has also been described in patients with the m.13513G>A pathogenic variant in the MT-ND5 gene encoding for a complex I subunit (Bakis et al., 2020).

1

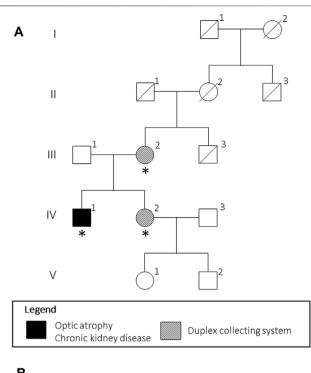

В

	В	U	к
III:2	0%	0%	na
IV:1	7%	66%	72%
IV:2	0%	na	na

С

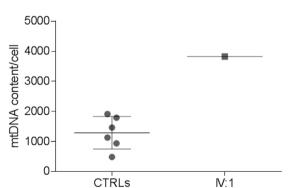

FIGURE 1 | Pedigree and genetic analysis. Pedigree of the family (A). Asterisks indicate the individual investigated. The m.13513G > A/MT-ND5 variant heteroplasmy (B) in the peripheral blood (B), urinary sediment (U), and kidney biopsy (K) is reported. The mtDNA content from the kidney (C) from the proband (IV:1, n = 1) and controls (CTRLs, n = 6). Data were presented as a scatter plot with mean and SD.

Complex I deficiency is the most common biochemical defect in MDs (Alston et al., 2017), and pathogenic mutations have been identified in all seven mtDNA-encoded subunits. Among these, the MT-ND5 gene is a mutational "hot-spot" (Liolitsa et al., 2003; Bannwarth et al., 2013), and its pathogenic variants have been associated with different clinical phenotypes, including Leigh syndrome (LS) (Kirby et al., 2003; Blok et al., 2007), mitochondrial encephalomyopathy with lactic acidosis strokelike episode (MELAS) syndrome (Liolitsa et al., 2003; Shanske et al., 2008), Leber's hereditary optic neuropathy (LHON) (Howell et al., 1993), or combinations of these (Wang et al., 2010).

Here, we report a case with the unique combination of optic atrophy, sensorineural deafness, subcortical and cerebellar atrophy, and adult-onset nephropathy associated with the heteroplasmic m.13513G>A/MT-ND5 mtDNA variant.

#### CASE DESCRIPTION

A 48-year-old male patient was referred to our institution with a history of bilateral visual loss and chronic kidney disease (CKD). His mother and sister were affected by an asymptomatic duplex collecting system (Figure 1). From age 43, he presented bilateral sensorineural deafness. At the age of 47, he developed acute-onset visual loss in the right eye, followed by the left eye after a few months. Ophthalmological examination showed visual acuity loss (0.3 in OD and 0.5 in OS). Due to the LHON-like phenotype, the mtDNA was analyzed for classic primary mutations, which were negative. MtDNA complete sequencing from muscle biopsy revealed the m.13513G>A/MT-ND5 heteroplasmic mutation. Therefore, idebenone treatment (900 mg/die) was started, about 10 months after the onset of visual loss in the first eye. The patient reached the nadir 15 months after the onset (visual acuity was counting fingers bilaterally). At the last follow-up 26 months after the onset, the patient showed partial recovery of visual acuity (0.1 in OD and 0.06 in OS), and therapy with idebenone is still ongoing.

The patient also presented a five-year history of secondary hypertension and CKD, for which he was taking a low-salt, lowprotein diet. He never developed tubulopathy signs. Renal biopsy specimens showed FSGS (Figure 2). Autoimmune and cardiovascular diseases and Fabry and Alport syndromes were excluded. The patient is on dialysis since September 2021 and is currently on a waiting list for a kidney transplant.

At the time of our first observation, neurologic examination showed a marked reduction of visual acuity bilaterally, upper limb dysmetria, and diffuse brisk deep tendon reflexes. The Mini-Mental State Examination (MMSE) score was 28 (a possible influence of low vision should be considered). Fundus examination revealed the temporal optic disc pallor to be more severe in the right eye. Optical coherence tomography (OCT) disclosed a bilateral diffuse and severe thinning of the retinal nerve fiber layer (Figure 3). Blood examinations showed normal lactic acid levels in plasma at rest (9.6 mg/dl, normal range 5-22) but abnormally elevated levels after standardized

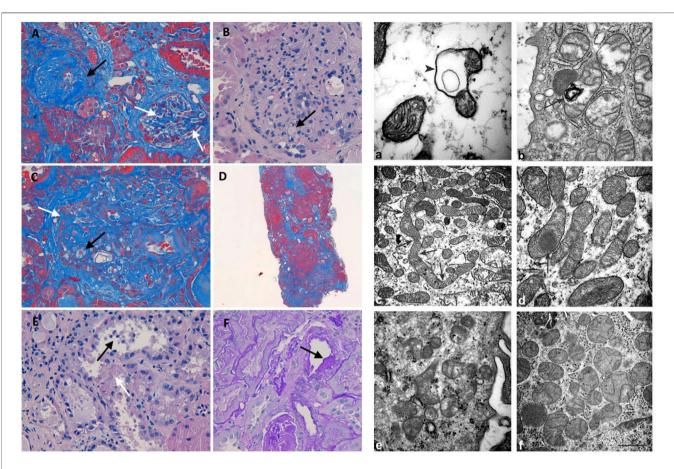

**FIGURE 2** | Histology and electron microscopy. Masson's trichrome (200x): global (black arrow) and segmental (white arrows) glomerulosclerosis (**A**). H&E (400x): glomerulus with mesangial matrix expansion, mesangial hypercellularity, capillary loops adherent to Bowman capsule, and foam cells (black arrow) (**B**). Masson's trichrome (400x): foam cells (black arrow) and segmental (white arrows) sclerosis (**C**). Masson's trichrome (400x): diffuse interstitial fibrosis (**D**). H&E (400x): loss of apical cytoplasm, necrosis of individual cells, detachment of epithelial cells in tubular lumen (black arrow), denudation of the tubular basement membrane (white arrow) (**E**). PAS (400X): hyalinosis in a small artery (black arrow) (**F**). Mitochondrion with a cyst-like structure (arrowhead) in (**a**) and a myelin figure (arrow) in (**b**). In (**c**), the arrows represent the narrowing of a long mitochondrion and in (**D**) an electron-dense inclusion within a mitochondrion. The kidney of control: normal mitochondria contained in glomerulus (**e**) and proximal tubule (**f**) Scale bar: **a** = 0,5 µm; **b** = 0.45 µm; **c** = 1.25 µm; **d** = 1.25 µm; **f** = 1 µm

exercise (55.1 mg/dl) and after recovery (36.7 mg/dl). The serum creatinine value was elevated (4.61 mg/dl, normal range 0.5–1.2). Electrocardiogram was unremarkable.

## MATERIALS AND METHODS

# Renal Biopsy Histology and Electron Microscopy

Renal biopsy was performed for light microscopy and electron microscopy without samples for immunofluorescence. Hematoxylin and eosin (H&E), periodic acid Schiff (PAS), Masson's trichrome, Jones Methenamine Silver stains, and CD68 immunohistochemistry (clone Kp-1, ready to use, Cell Marque) were applied for light microscopy.

#### **Genetic Analysis**

DNA was extracted from peripheral blood and urine sediment by using the Maxwell  $^{\circ}$  16 Blood DNA Purification Kit. DNA from

formalin-fixed paraffin-embedded tissues (FFPE) was purified starting from three sections of 10 microns each, using the NucleoSpin Tissue kit (Macherey-Nagel, Dueren, Germany). The m.13513G>A/MT-ND5 variant was quantified by the SNaPshot Multiplex System (Álvarez-Iglesias et al., 2008). MtDNA content/cell was assessed by Real-Time PCR (Giordano et al., 2014).

#### **Brain MRI Protocol**

The high-field (3T) protocol included 3D T1- 3D FLAIR T2 axial TSE T2 and SWI imaging and a single-voxel proton MR spectroscopy (1H-MRS) study of the left parietal white matter.

## RESULTS

#### **Histology and Electron Microscopy**

Light microscopy examination revealed eight glomeruli. Three glomeruli were globally sclerotic. Masson's trichrome staining

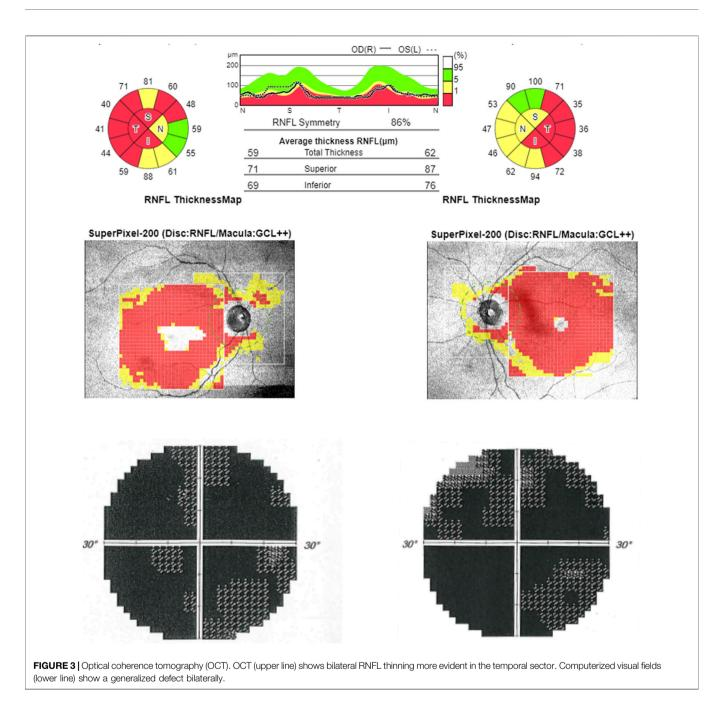

disclosed three glomeruli with segmental glomerulosclerosis (Figure 2A). Another glomerulus, beyond sclerosis, showed mesangial matrix expansion, mesangial hypercellularity, and capillary loops adherent to Bowman capsule and foam cells (Figures 2B,C). The reactivity of foam cells for CD68 was consistent with that of macrophages. Diffuse tubular atrophy and interstitial fibrosis and mononuclear inflammation involved 40% of the cortex (Figure 2D). Some tubular segments showed a thyroidization pattern and focal acute proximal tubular injury (Figure 2E). Hyalinosis was present in a small artery (Figure 2F). These histological features were consistent with FSGS (Columbia classification) (Man-Hoon Han, 2019). At electron microscopy,

we observed in the podocytes some mitochondria containing cyst-like structures (Figure 2a), while in proximal tubules, there were a variety of mitochondrial alterations (Figures 2b-d), including myelin figures apparently lying in the mitochondrial matrix, long narrowed mitochondria, electron-dense inclusions, mitochondria with scarce cristae arranged on the periphery (not shown), and giant mitochondria (not shown).

#### **Genetic Analysis**

The assessment of the m.13513G>A/MT-ND5 variant in the peripheral blood, the urinary sediment, and the kidney biopsy from the proband revealed a variable load of mutant

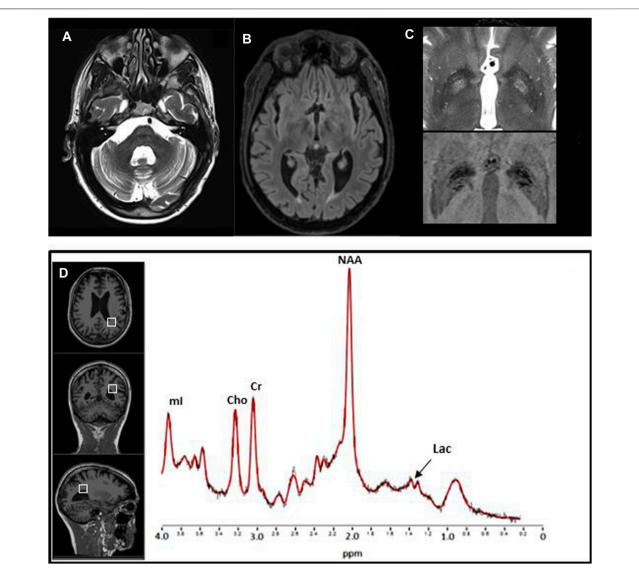

FIGURE 4 | Brain MRI and proton MR spectroscopy study. Brain MRI. Axial TSE T2 (A) and FLAIR T2 (B) weighted images show, respectively, IV ventricle dilation and lateral ventricle occipital hom dilation associated with periventricular hyperintensity. On axial TSE T2, bilateral symmetrical hyperintense signal changes in the globi pallidi [(C) upper image], with correspondent hypointensity on the axial SWI [(C) lower image], consistent with mineralization, is evident. (D) 1H MR spectrum (3T Siemens Skyra scanner, TR/TE/NS = 2000 ms/30 ms/64) from the volume of interest (8 ml) in the left parietal white matter (on the left the localization on 3D T1 images) shows the resonance at 1.3 ppm coming from pathological traces of lactate (Lac). NAA = N-acetyl aspartate, Cho = choline, Cr = creatinine, ml = myo-inositol.

heteroplasmy (7, 66, and 72%, respectively) (**Figure 1C**), whereas the mutation was absent in the tissues from the asymptomatic mother and sister. The mtDNA content from the kidney was increased compared to that of controls (**Figure 1C**).

#### **Brain MRI**

Brain MRI detected mild optic nerve atrophy, diffuse subcortical cerebral atrophy, enlargement of IV ventricle, and moderate enlargement of pericerebellar subarachnoid spaces. Pallidal nuclei signal changes consistent with mineralization were present, as confirmed by a CT scan. Single-voxel proton MR spectroscopy study of the parietal white matter revealed, compared to sex and age-matched healthy controls, normal N-acetyl aspartate (NAA), choline (Cho), and myo-inositol (mI) content, but traces of lactate, which normally is absent (Figure 4).

#### DISCUSSION

We, here, reported the unprecedented combination of LHONlike optic neuropathy, sensorineural deafness, subcortical and cerebellar atrophy, and nephropathy as a new phenotypic manifestation of the m.13513G>A/MT-ND5 pathogenic variant. The kidney pathology, characterized by histologic evidence of glomerular and tubular cell involvement and abnormal mitochondrial ultrastructure, was associated with high heteroplasmic mutation load.

The m.13513G>A/MT-ND5 variant, first described by Santorelli et al. in a patient with MELAS (Santorelli et al., 1997), has been later identified in over 40 additional individuals with heterogenous clinical manifestations, including LS (Shanske, et al., 2008), Wolff Parkinson-White (WPW) syndrome (Wang et al., 2008), and LHON and overlapping phenotypes (Santorelli et al., 1997). We expanded this spectrum by presenting a case which, besides LHON, had nephropathy, sensorineural deafness, and subcortical and cerebellar atrophy, features commonly seen in MELAS (Gramegna et al., 2021).

This mutation leads to the substitution of an evolutionarily conserved amino acid (D393N) in the ND5 subunit of complex I, the entry site of the mitochondrial respiratory chain, with consequent impairment of oxidative phosphorylation. Usually, the heteroplasmic mutant load shows a good correlation with disease severity and the spectrum of clinical phenotypes, ranging from fatal neonatal forms to asymptomatic cases (Ng et al., 2018).

In addition to optic atrophy, other ophthalmologic findings have been described in association with the m.13513G>A/MT-ND5 variant, such as ptosis, ophthalmoplegia, early-onset cataract, and even central retinal vein occlusion (Chol et al., 2003; Kirby et al., 2003; Sudo et al., 2004; Ruiter et al., 2007; Hsieh et al., 2011). However, only one LHON case without other extraocular manifestations has been reported so far (Sun et al., 2021).

Remarkably, this pathogenic variant has also been recently described in patients with adult-onset nephropathy (Motoda et al., 2012; Ng et al., 2019; Bakis et al., 2020). Another reported case associated with nephropathy and optic atrophy has been reported (Bakis et al., 2020), with a different nucleotide change, yet affecting the same codon, but leading to a different amino acid substitution (D393G *vs.* D393N) (Corona et al., 2001). The kidney histology and heteroplasmy were not available.

Our case not only presented with classic LHON but also suffered bilateral sensorineural deafness and asymptomatic CKD preceding the neurological manifestation. The kidney biopsy showed nonspecific histological features (granular swollen tubular cells, arterioles, and small arteries with disorganized arrangement and irregular size of smooth muscle cells), consistent with hyalinosis, which is usually reported in hypertensive patients. However, electron microscopy revealed abnormal mitochondrial morphology both in podocytes and proximal renal tubules. The mtDNA analysis confirmed a high m.13513G>A/MT-ND5 mutant load in the kidney supporting that histological and ultrastructural abnormalities were consequent to mitochondrial dysfunction (Finsterer and Scorza, 2017). Furthermore, the heteroplasmic load of mutant mtDNA was remarkably low in blood cells, as previously reported for other cases with MT-ND5 mutations (Valentino et al., 2006; Sun et al., 2021), and the genetic analysis in proband's asymptomatic mother and sister failed to reveal the pathogenic mtDNA change, which may suggest that the duplex collecting system could be an independent trait.

According to the previously reported cases, kidney involvement with the m.13513G>A/MT-ND5 variant can either manifest as tubulointerstitial kidney disease, sometimes with "secondary" FSGS, or segmental glomerulosclerosis. However, in all cases, glomerular mitochondria were reported to be morphologically normal (Ng et al., 2019; Bakis et al., 2020). Tubular disorders are more common in mitochondrial cytopathies, probably due to the very high metabolic rates and abundant mitochondria in renal tubular cells (Emma and Salviati, 2017). In our patient, the histological prevalence of glomerulopathy might be due to the high heteroplasmic load. The numerous mitochondria in glomerular podocytes and their crucial role in cellular functions support the glomerulosclerosis occurring in our case.

Multisystem involvement is a common hallmark of mitochondrial disease. In fact, in addition to the kidney, retinal ganglion cells, a preferential target of complex I alterations including MT-ND5 mutations, also were affected in this patient, leading to the LHON-like phenotype (Carelli et al., 2009), suggesting, as for the kidney, a supra-threshold load of mutant heteroplasmic mtDNA.

In conclusion, we reported the clinical, radiologic, histologic, and genetic data of this case with the unique clinical combination of nephropathy, deafness, subcortical and cerebellar atrophy, and LHON due to the m.13513G>A/MT-ND5 pathogenic variant. This case expands the range of clinical manifestations and highlights the new phenotypic overlap of both glomerular and tubular involvement in the kidney. Our case and the others raise the possibility that the kidney is a preferential tissue target of the m.13513G>A/MT-ND5 pathogenic variant. We are also aware that this mutation may be a more frequent cause of LHON than previously recognized, and the association of FSGS and optic atrophy must prompt testing of the m.13513G>A/MT-ND5 variant.

## DATA AVAILABILITY STATEMENT

The datasets for this article are not publicly available due to concerns regarding participant/patient anonymity. Requests to access the datasets should be directed to the corresponding author.

#### ETHICS STATEMENT

Written informed consent was obtained from the individual(s) for the publication of any potentially identifiable images or data included in this article.

## **AUTHOR CONTRIBUTIONS**

VB, CL, LC, CF, MC, LG, FB, CT, LM, AP, RB, RD, CC, and MM wrote the manuscript and prepared the figures. ROL, RAL, and VC revised the manuscript.

## FUNDING

This study has been supported by the Italian Ministry of Health (grant GR-2016-02361449 to LC and Ricerca Corrente funding to VC).

#### REFERENCES

- Alston, C. L., Rocha, M. C., Lax, N. Z., Turnbull, D. M., and Taylor, R. W. (2017). The Genetics and Pathology of Mitochondrial Disease. J. Pathol. 241, 236–250. doi:10.1002/path.4809
- Álvarez-Iglesias, V., Barros, F., Carracedo, Á., and Salas, A. (2008). Minisequencing Mitochondrial DNA Pathogenic Mutations. BMC Med. Genet. 9, 1–9. doi:10. 1186/1471-2350-9-26
- Bakis, H., Trimouille, A., Vermorel, A., Redonnet, I., Goizet, C., Boulestreau, R., et al. (2020). Adult Onset Tubulo-Interstitial Nephropathy in MT-ND5-related Phenotypes. *Clin. Genet.* 97, 628–633. doi:10.1111/cge.13670
- Bannwarth, S., Procaccio, V., Lebre, A. S., Jarde, C., Chaussenot, A., Hoarau, C., et al. (2013). Prevalence of Rare Mitochondrial DNA Mutations in Mitochondrial Disorders. J. Med. Genet. 50, 704–714. doi:10.1136/jmedgenet-2013-101604
- Blok, M. J., Spruijt, L., de Coo, I. F., Schoonderwoerd, K., Hendrickx, A., and Smeets, H. J. (2007). Mutations in the ND5 Subunit of Complex I of the Mitochondrial DNA Are a Frequent Cause of Oxidative Phosphorylation Disease. J. Med. Genet. 44, 1–6. doi:10.1136/jmg.2006.045716
- Carelli, V., La Morgia, C., Valentino, M. L., Barboni, P., Ross-Cisneros, F. N., and Sadun, A. A. (2009). Retinal Ganglion Cell Neurodegeneration in Mitochondrial Inherited Disorders. *Biochim. Biophys. Acta - Bioenerg.* 1787, 518–528. doi:10.1016/j.bbabio.2009.02.024
- Chol, M., Lebon, S., Bénit, P., Chretien, D., De Lonlay, P., Goldenberg, A., et al. (2003). The Mitochondrial DNA G13513A MELAS Mutation in the NADH Dehydrogenase 5 Gene Is a Frequent Cause of Leigh-like Syndrome with Isolated Complex I Deficiency. J. Med. Genet. 40, 188–191. doi:10.1136/jmg.40.3.188
- Corona, P., Carlo Antozzi, M. D., Carrara, F., Ludovico D'Incerti, M. D., Lamantea, E., Tiranti, V., et al. (2001). A Novel mtDNA Mutation in the ND5 Subunit of Complex I in Two MELAS Patients. *Ann. Neurol.* 49, 106–108. doi:10.1002/1531-8249(200101)49
- Del Dotto, V., Ullah, F., Di Meo, I., Magini, P., Gusic, M., Maresca, A., et al. (2020).
  SSBP1 Mutations Cause mtDNA Depletion Underlying a Complex Optic Atrophy Disorder Graphical Abstract Find the Latest Version : Disorder. *J. Clin. Invest.* 130 (1), 108–125. doi:10.1172/JCI128514
- Emma, F., Montini, G., Parikh, S. M., and Salviati, L. (2016). Mitochondrial Dysfunction in Inherited Renal Disease and Acute Kidney Injury. *Nat. Rev. Nephrol.* 12, 267–280. doi:10.1038/nrneph.2015.214
- Emma, F., and Salviati, L. (2017). Mitochondrial Cytopathies and the Kidney. Nephrol. Ther. 13, S23–S28. doi:10.1016/j.nephro.2017.01.014
- Finsterer, J., and Scorza, F. (2017). Renal Manifestations of Primary Mitochondrial Disorders. *Biomed. Rep.* 6, 487–494. doi:10.3892/br.2017.892
- Giordano, C., Iommarini, L., Giordano, L., Maresca, A., Pisano, A., Valentino, M. L., et al. (2014). Efficient Mitochondrial Biogenesis Drives Incomplete Penetrance in Leber's Hereditary Optic Neuropathy. *Brain* 137, 335–353. doi:10.1093/brain/awt343
- Gramegna, L. L., Evangelisti, S., Di Vito, L., La Morgia, C., Maresca, A., Caporali, L., et al. (2021). Brain MRS Correlates with Mitochondrial Dysfunction Biomarkers in MELAS-Associated mtDNA Mutations. Ann. Clin. Transl. *Neurol* 8, 1200–1211. doi:10.1002/acn3.51329
- Han, M. H. (2019). Practical Application of Columbia Classification for Focal Segmental Glomerulosclerosis. Nephrol 2016, 186–191. doi:10.1016/B978-0-323-47871-7.00036-8
- Howell, N., Halvorson, S., Burns, J., and Mccullough, D. A. (1993). When Does Bilateral Optic Atrophy Become Leber Hereditary Optic Neuropathy? Am. J. Hum. Genet. 53, 160. doi:10.2307/3046877
- Hsieh, Y. T., Yang, M. T., Peng, Y. J., and Hsu, W. C. (2011). Central Retinal Vein Occlusion as the Initial Manifestation of LHON/MELAS Overlap Syndrome with Mitochondrial DNA G13513A Mutation - Case Report and Literature Review. Ophthalmic Genet. 32, 31–38. doi:10.3109/13816810.2010.531880
- Kirby, D. M., Boneh, A., Chow, C. W., Ohtake, A., Ryan, M. T., Thyagarajan, D., et al. (2003). Low Mutant Load of Mitochondrial DNA G13513A Mutation Can Cause Leigh's Disease. Ann. Neurol. 54, 473–478. doi:10.1002/ana.10687
- La Morgia, C., Maresca, A., Caporali, L., Valentino, M. L., and Carelli, V. (2020). Mitochondrial Diseases in Adults. J. Intern. Med. 287, 592–608. doi:10.1111/joim.13064
- Liolitsa, D., Rahman, S., Benton, S., Carr, L. J., and Hanna, M. G. (2003). Is the Mitochondrial Complex I ND5 Gene a Hot-Spot for MELAS Causing Mutations? Ann. Neurol. 53, 128–132. doi:10.1002/ana.10435
- Motoda, A., Kurashige, A., Sugiura, T., Nakamura, T., Yamawaki, T., Arihiro, K., et al. (2012). A Case of MELAS with G13513A Mutation Presenting with

Chronic Kidney Disease Long before Stroke-like Episodes. *Clin. Neurol.* 2013 (53), 446–451. doi:10.5692/clinicalneurol.53.446

- Ng, P. S., Pinto, M. V., Neff, J. L., Hasadsri, L., Highsmith, E. W., Fidler, M. E., et al. (2019). Mitochondrial Cerebellar Ataxia, Renal Failure, Neuropathy, and Encephalopathy (MCARNE). *Neurol. Genet.* 5. 314. doi:10.1212/NXG. 000000000000314
- Ng, Y. S., Lax, N. Z., Maddison, P., Alston, C. L., Blakely, E. L., Hepplewhite, P. D., et al. (2018). MT-ND5 Mutation Exhibits Highly Variable Neurological Manifestations at Low Mutant Load. *EBioMedicine* 30, 86–93. doi:10.1016/j. ebiom.2018.02.010
- Ruiter, E. M., Siers, M. H., van den Elzen, C., van Engelen, B. G., Smeitink, J. A. M., Rodenburg, R. J., et al. (2007). The Mitochondrial 13513G>A Mutation Is Most Frequent in Leigh Syndrome Combined with Reduced Complex I Activity, Optic Atrophy And/or Wolff-Parkinson-White. *Eur. J. Hum. Genet.* 15, 155–161. doi:10.1038/sj.ejhg.5201735
- Santorelli, F. M., Tanji, K., Kulikova, R., Shanske, S., Vilarinho, L., Hays, A. P., et al. (1997). Identification of a Novel Mutation in the mtDNA ND5 Gene Associated with MELAS. *Biochem. Biophys. Res. Commun.* 238, 326–328. doi:10.1006/bbrc.1997.7167
- Shanske, S., Jorida Coku, B. S., Lu, J., Ganesh, J., Krishna, S., Tanji, K., et al. (2008). The G13513A Mutation in the ND5 Gene of Mitochondrial DNA as a Common Cause of MELAS or Leigh Syndrome. Arch. Neurol. 65, 368–372. doi:10.1001/archneurol.2007.67
- Sudo, A., Honzawa, S., Nonaka, I., and Goto, Y. I. (2004). Leigh Syndrome Caused by Mitochondrial DNA G13513A Mutation: Frequency and Clinical Features in Japan. J. Hum. Genet. 49, 92–96. doi:10.1007/s10038-003-0116-1
- Sun, C., Bin, H. X., Xu, D. N., Xiao, Q., and Liu, Z. (2021). Mitochondrial 13513G>A Mutation with Low Mutant Load Presenting as Isolated Leber's Hereditary Optic Neuropathy Assessed by Next Generation Sequencing. Front. *Neurol* 12, 1–10. doi:10.3389/fneur.2021.601307
- Valentino, M. L., Barboni, P., Rengo, C., Achilli, A., Torroni, A., Lodi, R., et al. (2006). The 13042G--> A/ND5 Mutation in mtDNA Is Pathogenic and Can Be Associated Also with a Prevalent Ocular Phenotype. J. Med. Genet. 43 (7), e38. doi:10.1136/jmg.2005.037507
- Wang, S. B., Weng, W. C., Lee, N. C., Hwu, W. L., Fan, P. C., and Lee, W. T. (2008). Mutation of Mitochondrial DNA G13513A Presenting with Leigh Syndrome, Wolff-Parkinson-White Syndrome and Cardiomyopathy. Pediatr. *Neonatol* 49, 145–149. doi:10.1016/S1875-9572(08)60030-3
- Wang, Z., Qi, X. K., Yao, S., Chen, B., Luan, X., Zhang, W., et al. (2010). Phenotypic Patterns of MELAS/LS Overlap Syndrome Associated with m.13513G>A Mutation, and Neuropathological Findings in One Autopsy Case. *Neuropathology* 30, 606–614. doi:10.1111/j.1440-1789.2010.01115

**Conflict of Interest:** VC acts as a consultant on boards for GenSight Biologics, Chiesi Farmaceutici, Stealth Biotherapeutics, and Pretzel Therapeutics and is PI in sponsored clinical trials by Santhera Pharmaceuticals, GenSight Biologics, Stealth Biotherapeutics. CL: consultancies for Chiesi Farmaceutici, Regulatory Pharma Net, and Thenewway srl; speaker honoraria from Santhera Pharmaceuticals, Chiesi Farmaceutici, Regulatory Pharma Net, Thenewway srl, First Class srl, and Biologix; PI/SI for clinical trials sponsored GenSight Biologics and Santhera Pharmaceuticals.

The remaining authors declare that the research was conducted in the absence of any commercial or financial relationships that could be construed as a potential conflict of interest.

**Publisher's Note:** All claims expressed in this article are solely those of the authors and do not necessarily represent those of their affiliated organizations, or those of the publisher, the editors, and the reviewers. Any product that may be evaluated in this article, or claim that may be made by its manufacturer, is not guaranteed or endorsed by the publisher.

Copyright © 2022 Barone, La Morgia, Caporali, Fiorini, Carbonelli, Gramegna, Bartiromo, Tonon, Morandi, Liguori, Petrini, Brugnano, Del Sordo, Covarelli, Morroni, Lodi and Carelli. This is an open-access article distributed under the terms of the Creative Commons Attribution License (CC BY). The use, distribution or reproduction in other forums is permitted, provided the original author(s) and the copyright owner(s) are credited and that the original publication in this journal is cited, in accordance with accepted academic practice. No use, distribution or reproduction is permitted which does not comply with these terms.