



High-Grade Endometrial Stromal Sarcoma: Molecular Alterations and Potential Immunotherapeutic Strategies

Youngah Kim^{1,2†}, Dohyang Kim^{1†}, Woo Jung Sung^{2*} and Jaewoo Hong^{1*}

¹ Department of Physiology, Daegu Catholic University School of Medicine, Daegu, South Korea, ² Department of Pathology, Daegu Catholic University School of Medicine, Daegu, South Korea

OPEN ACCESS

Edited by:

Tian Li, Independent Researcher, Xi'an, China

Reviewed by:

Alessandro Rizzo, National Cancer Institute Foundation (IRCCS), Italy Hongpan Zhang, Capital Medical University, China Tao Yang, Guizhou University of Traditional Chinese Medicine, China Gianluca Annunziata, Santa Maria Nuova Hospital, Italy

*Correspondence:

Woo Jung Sung wjsung@cu.ac.kr Jaewoo Hong jhong@cu.ac.kr

[†]These authors have contributed equally to this work

Specialty section:

This article was submitted to Cancer Immunity and Immunotherapy, a section of the journal Frontiers in Immunology

Received: 16 December 2021 Accepted: 27 January 2022 Published: 15 February 2022

Citation:

Kim Y, Kim D, Sung WJ and Hong J (2022) High-Grade Endometrial Stromal Sarcoma: Molecular Alterations and Potential Immunotherapeutic Strategies. Front. Immunol. 13:837004. doi: 10.3389/fimmu.2022.837004 Endometrial stromal tumor (EST) is an uncommon and unusual mesenchymal tumor of the uterus characterized by multicolored histopathological, immunohistochemical, and molecular features. The morphology of ESTs is similar to normal endometrial stromal cells during the proliferative phase of the menstrual cycle. ESTs were first classified into benign and malignant based on the number of mitotic cells. However, recently WHO has divided ESTs into four categories: endometrial stromal nodules (ESN), undifferentiated uterine sarcoma (UUS), low-grade endometrial stromal sarcoma (LG-ESS), and high-grade endometrial stromal sarcoma (HG-ESS). HG-ESS is the most malignant of these categories, with poor clinical outcomes compared to other types. With advances in molecular biology, ESTs have been further classified with morphological identification. ESTs, including HG-ESS, is a relatively rare type of cancer, and the therapeutics are not being developed compared to other cancers. However, considering the tumor microenvironment of usual stromal cancers, the advance of immunotherapy shows auspicious outcomes reported in many different stromal tumors and non-identified uterine cancers. These studies show the high possibility of successful immunotherapy in HG-ESS patients in the future. In this review, we are discussing the background of ESTs and the BCOR and the development of HG-ESS by mutations of BCOR or other related genes. Among the gene mutations of HG-ESSs, BCOR shows the most common mutations in different ways. In current tumor therapies, immunotherapy is one of the most effective therapeutic approaches. In order to connect immunotherapy with HG-ESS, the understanding of tumor microenvironment (TME) is required. The TME of HG-ESS shows the mixture of tumor cells, vessels, immune cells and non-malignant stromal cells. Macrophages, neutrophils, dendritic cells and natural killer cells lose their expected functions, but rather show pro-tumoral functions by the matricellular proteins, extracellular matrix and other complicated environment in TME. In order to overcome the current therapeutic limitations of HG-ESS, immunotherapies should be considered in addition to the current surgical strategies. Checkpoint inhibitors, cytokinebased immunotherapies, immune cell therapies are good candidates to be considered as they show promising results in other stromal cancers and uterine cancers, while less studied because of the rarity of ESTs. Based on the advance of knowledge of immune therapies in

February 2022 | Volume 13 | Article 837004

1

HG-ESS, the new strategies can also be applied to the current therapies and also in other ESTs.

Keywords: BCOR sarcoma, rare cancer, stromal sarcoma, tumor microenvironment, inflammation

INTRODUCTION

Endometrial stromal tumors (ESTs) are an uncommon, unique, and complicated subset of uterine mesenchymal cancers. ESTs show heterogeneous microscopic and genetic characters (1). The morphology of ESTs resembles normal proliferative endometrial stromal cells, so in most cases, an EST has to be identified by the genetic analysis and lesions (2).

ESTs can be classified into four groups along the criteria announced by the World Health Organization (WHO), i.e., endometrial stromal nodule (ESN), low-grade endometrial stromal sarcoma (LG-ESS), high-grade endometrial stromal sarcoma (HG-ESS), and undifferentiated uterine sarcoma (UUS). Molecular analysis of the tumor tissue is a promising method to classify ESTs. The number of members of UUS has been decreased as the technology of genetic analysis has been advanced. For example, NTRK-sarcomas were classified as a UUS, but this has been re-categorized as HG-ESS as the molecular mechanism has revealed (3).

The current therapeutic strategy of ESTs is surgical removal. For lesions limited in the uterus, en bloc removal of the affected and intact area is suggested. For HG-ESS patients with advancedstage, adequate cytoreduction by metastasectomy is standard therapeutic protocol, while it is unclear that the cytoreduction improves the patient survival. Additionally, aggressive cytoreduction such as pelvic and para-aortic lymphadenectomy is not suggested with LG-ESS patients (4). Because the efficiency of adjuvant radiotherapy or chemotherapy is controversial, new medical strategies such as immunotherapy may have to be considered (5).

BCOR (BCL6 corepressor) gene resides on chromosome X, in the Xp11.4, and it has 16 alternative exons coding several proteins, with principal isoform encoded by 14 exons, giving rise to 1775 amino acids (6, 7). The nuclear protein of molecular mass ~190Kda is ubiquitously expressed in various tissues. However, the BCOR protein expression in adult human tissue is unknown (8). BCOR includes BCL-6-and MLLT3-binding domains, ANK repeats, and PUFD domain. The function of BCOR is mainly mediated by the BCL-6 binding domain, which interacts with the transcriptional repressor BCL-6, and the RAWUL domain, to which PCGF binds (7). BCOR genetic variation causes several carcinomas, and Gene fusions relating to it are associated with a diverse range of human neoplasms. BCOR mutation is directly related to cancer development by changing the protein's usual RNA recognition preference by various alternation splicing at the pre-mRNA level (9, 10).

In recent findings, BCOR mutation induces HG-ESS in several clinical cases. BCOR ESS shows a broad range of clinical cases complicating the diagnosis and therapeutic strategies. We aim to enlighten the complicity of BCOR-ESS *via* the viewpoint of genetic alterations and the tumor microenvironment (TME) formations.

HG-ESS

HG-ESS is a rare tumor officially recognized as a malignant tumor of the endometrial stroma in the 2014 WHO classification. HG-ESS is a stromal neoplasm displaying unclear uniform features intermediate between classic LG-ESS and UUS. They have characteristic genetic abnormalities t(10;17) (q22;P13), chiefly associated with the YWHAE-NUTM2 A/B fusion and often associated with a morphologically low-grade component. Morphological spectra vary according to genetic abnormalities. Recently, another subtype of a ZC3H7B-BCOR gene fusion-induced HG-ESS was discovered in new studies (11-14). Significant genetic alterations of HG-ESS show distinct characters and patterns histologically and mechanistically. The direct mechanistic evidence is not sufficient yet, but many of HG-ESS cases show the mutation of BCOR or other genes as the molecular analysis techniques advances (Table 1). YWHAE, NUTM2, EPC1, SUZ12, BCOR, BRD8, PHF1, ZC3H7B, TPR, NTRK1, LMNA, TPM3, RBPMS, NTRK3, EML4, COL1A1, PDGFB, STRN mutations are already reported mutations and other mutations may be revealed as the Next-generation Sequencing technique is being advanced.

YWHAE-NUTM2 Fusion

The YWHAE gene belongs to a broad family of proteins that mediate signaling by binding to phosphoserine-containing proteins (22). FAM22A/B was renamed NUTM2A/B due to sequence homology with NUT (NUTM1), famous for its role in nut midline carcinoma (22, 23). YWHAE-NUTM2 fusion tumors consisted of high-grade round and low-grade spindle cell components. The morphology is consisted of round cell sheets with intermediate size ovoid to round nuclei. Chromatin is open, and the staining pattern is scant to moderate eosinophilic cytoplasm. These sheets are adjacent to the fascicles of spindle cells resembling fibroblastic LG-ESS (16). Immunohistochemically, YWHAE-NUTM2 HG-ESS cells were perhaps immunoreactive to Cyclin D1 and BCOR.

ZC3H7-BCOR Fusion

A retrospective molecular reanalysis of uterine sarcoma patients with BCOR gene rearrangements confirmed that ZC3H7B was the most common partner of gene rearrangement by fusion at either front or back of BCOR. In addition to ZC3H7B, ten other BCOR gene rearrangement partners have been identified, which are EP300-BCOR, BCOR-L3MBTL2, BCOR-RALGPS1, BCOR-NUTM2G, BCOR-MAP7D2, ING3-BCOR, RGAG1-BCOR,

TABLE 1	HG-ESSs with	n molecular	alterations	frequently	reported.

Genes involved	Reported fusions/gene rearrangements/alterations	Translocations	References
YWHAE	YWHAE/NUTM2	t(10;17)(q22;p13)	(12)
NUTM2A/B/E	EPC1-BCOR	t(10;X)(p11;p11)	(15, 16)
EPC1	EPC1-SUZ12	t(10;17)(p11;q11)	(15, 16)
SUZ12	BRD8-PHF1	t(5;6)(q31;p21	(15, 16)
BCOR	BCOR alteration	none	(3)
BRD8			
PHF1			
ZC3H7B	ZC3H7B-BCOR	t(22;X)(q13;p11)	(14, 17)
BCOR	BCOR-ZC3H7B	t(X;22)(p11;q13)	
BCOR	BCOR ITD	none	(14)
TPR	TPR-NTRK1	1q31.1-1q23.1	(18)
NTRK1	LMNA-NTRK1	1q22-1q23.1	(18)
LMNA	TPM3-NTRK1	1q21.3-1q23.1	(18, 19)
TPM3	RBPMS-NTRK3	t(8;15)(p12;q25.3)	(18)
RBPMS	EML4-NTRK3	t(2;15)(p21;q25.3)	(19)
NTRK3	COL1A1-PDGFB	t(17;22)(q21.33;q13.1)	(18, 20)
EML4	STRN-NTRK3	t(2;15)(p22.2;q25.3)	(21)
COL1A1	TPR-NTRK1	1q31.1-1q23.1	(18)
PDGFB	LMNA-NTRK1	1q22-1q23.1	(18)
STRN	TPM3-NTRK1	1q21.3-1q23.1	(18, 19)

KMT2D-BCOR, BCOR-NUGGC, and CREBBP-BCOR (24). Molecular biologically, endometrial stromal sarcomas with BCOR rearrangement bear common MDM2 amplification and activation of the cyclin D1-CDK4 pathway by CDK4 amplification by cyclin D1 protein overexpression or CDKN2A deletion (25).

In tumors with BCOR gene rearrangements demonstrated sarcomas. Most cases were portrayed by spindle cells and various amounts of small round cell or epithelioid cell morphology. These cells usually have uniform nuclei, clear cytoplasm, and mild to moderate atypia. However, more minor cases exhibited moderate to severe atypia, illustrated by condensed chromatin, prominent nucleoli, and nuclear enlargement, often with an associated epithelioid or small round cell component. Additionally, some cases with BCOR rearrangements newly discovered sarcomas with epithelioid, spindle, or small round cell components and variable degrees of fascicular growth with collagenous or myxoid stromal change (24).

BCOR Internal Tandem Duplication

HG-ESS often contains an oncogenic fusion, and however, some tumors have morphological overlap with HG-ESS even without gene fusion. This kind of genetic alteration is also found in some pediatric primitive sarcomas, including undifferentiated circular cell sarcoma and clear cell sarcoma of the kidney in infancy. This same subset of pediatric sarcomas lacks the oncogenic fusion but instead has an internal tandem duplication (ITD) associated with exon 15 of BCOR, the so-called BCOR ITD. According to previous studies, BCOR ITD was confirmed in 3 cases out of 26 HG-ESS, 2 cases were undifferentiated uterine sarcoma with uniform nuclear characteristics, and 1 case was diagnosed as YWHAE-NUTM2-negative HG-ESS. All three mutations have resulted in tandem replication of varying sizes of exon 15, which is the 3' end of BCOR encoding the C-terminal end of BCOR protein (26).

Other Alterations

EPC1-BCOR, EPC1-SUZ12, BRD8-PHF1, BCOR-ZC3H7 also show HG-ESS progression in the uterus (2, 15, 16). As a newer type of HG-ESS is being discovered, histopathological observation is not enough to identify a specific type of genetic alteration. This is why genetic analysis of ESS samples is required to distinguish the kind of ESS, including HG-ESS, such as the next-generation sequencing or even Sanger sequencing of the RT-PCR product (**Table 1**).

TUMOR MICROENVIRONMENT OF SARCOMAS

The tumor microenvironment (TME) of stromal sarcomas comprises non-malignant stromal cells, blood vessels, immune cells, and tumor cells. Matricellular proteins and extracellular matrix (ECM) proteins arising from stromal cells are crucial for cellular movement via structural support and signal transduction. Immune cells in TME of sarcomas are composed of innate immune cells such as neutrophils, tumor-associated macrophages (TAM), tumor-associated dendritic cells (TADCs), and natural killer (NK) cells, and adaptive immune cells like Bcells and T-cells. TAMs, TANs and TADCs show protumoral functions leading to metastasis and cell invasion, ECM remodeling and angiogenesis by suppressing immune surveillance for antitumoral effect (27). TAMs share much of the characters of M2 macrophages, which is protumoral. As EST turns malignant, M2 is being dominant over M1 TAMs. Dominant M2 portion in malignancy is because angiogenic environment such as VEGF, hypoxia and epigenetic derangements (28). TANs are mostly consisted with protumoral N2 cells rather than antitumoral N1 cells like the case of TAMs. TADCs lose the antigen-presenting cell (APC) function and obtain protumoral effect (29). The composition of individual subsets of these immune cells differs significantly depending on the prior treatment, primary tumor location, sarcoma subtype, and genetic background. TAM is one of the four major subgroups of tumor-associated myeloid cells (TAMCs), which also include tumor-associated neutrophils (TANs), myeloid-derived suppressor cells (MDSCs), and Tie2-expressing monocytes (TEMs) (**Figure 1A**) (30–32). Several activated and antigen-specific T-cell therapies have been tested for sarcomas, which showed exhaustion of T-cells by immune regulation by TME such as mesenchymal stem cells (MSCs), regulatory T cells (Tregs), and TAMs.

The strong correlation of macrophages and sarcomas shows TAMs may have to be therapeutically targeted to overcome tumor progression and patient survival in sarcoma patients (33–36). Even though TAMs phagocytose necrotic tumor cells, TAMs show tumor-promoting functions and immunosuppression in sarcomas. For example, TAMs increased number of TAMs in TME induced the decrease of the effect of chimeric antigen receptor (CAR) T-cell immunotherapy (37). Meanwhile, the entire mechanism of the number and density of TAMs in sarcomas should still be investigated to promote tumor progression and immune cell profiles.

IMMUNE SUPPRESSION IN ENDOMETRIAL CANCERS

CIBERSORT is a retrospective in silico analysis. CIBERSORT enables profiling immune cells through the deconvolution of gene microarray data sets (35, 38). The deconvolution reconstructed relative quantity, and the immune cell subsets residing in tumor tissue. The cell-type determination is made from the gene expression dataset by matching the information of 547 markers of 22 known peripheral immune cells (38). This method has the advantage of enabling detecting functionally

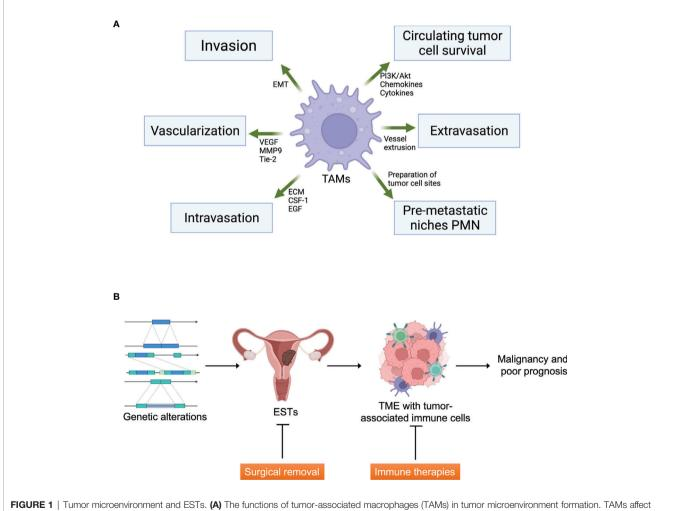

FIGURE 1 | Tumor microenvironment and ESTS. (A) The functions of tumor-associated macrophages (TAWS) in tumor microenvironment formation. TAWS affect tumor cell metastasis including invasion, vascularization, intravasation, formation of pre-metastatic niches and protection of circulating tumor cells. EMT, epithelial-mesenchymal transition; VEGF, vascular endothelial growth factor; MMP9, matrix metallopeptidase-9; ECM, extracellular matrix; CSF-1, colony-stimulating factor-1; EGF, epithelial growth factor. Created with Biorender.com. (B) The graphical abstract of ESTs and therapeutic strategies. Immune therapies can be an additive strategy to cure malignant ESTs targeting TME. Created with Biorender.com.

4

distinct and rare immune cell types such as Tregs, $\gamma\delta$ T cells, mast cells, and memory B cells (35). Flow cytometry has effectively confirmed this advanced technology and is used to decide the composition of infiltrated immune cells in many different malignant tumors like colon cancer and breast cancer (39, 40).

The immunological aspect of the endometrial TME has been less studied, unlike ovarian and other solid tumors. Furthermore, ESS has been even less studied than endometrial adenocarcinomas. In this aspect, it is worthwhile to learn the TME of adenocarcinomas to apply to ESSs. Especially TAMs and antitumor adaptive immune responses, FoxP3⁺ Tregs in endometrial cancers is not the only issue of adenocarcinomas as they are the most abundant immune cells in stroma (41).

POSSIBLE IMMUNOTHERAPEUTIC STRATEGIES

The possible involvement of the immune system in regulating cancer was first observed in patients with sarcoma when Wilhelm Busch of Germany reported tumor regression in 1866 of a sarcoma patient who developed an erysipelas infection (42). Immunotherapy to treat sarcoma can be traced back to at least 1891. At the time, William Coley, a noticeable orthopedic surgeon at New York Memorial Hospital, currently Memorial Sloan Kettering Cancer Center, developed what was known as "Coley's Toxin" to treat a series of osteosarcomas (43, 44). He found that injection of a streptococcal organism (originally a live bacterium, a mixture that was later killed by heat containing Serratia marcescens) could induce remission in some patients with inoperable sarcoma. His use of the toxin was controversial and eventually lost popularity, but many consider it today as a forerunner of modern anticancer immunotherapy (45).

Maybe the best definition of modern immunotherapy is from Paul Ehrlich's early 1900's description of "Magic bullet" - a specific drug that only attacks and kills diseased cells, leaving no surrounding normal cells (46). The increased frequency of lymphoid malignancies in immunocompromised patients suggests that the immune system plays an essential role in carcinogenesis (47). In addition, the development of sarcoma is well known in allograft recipients, and the risk of developing it in non-immunocompromised patients more than doubles (48). As the cancer treatment adapts personalized and tailored medicine, personally tailored immunotherapies may be an additional plus to the traditional immunotherapeutic strategies. In this section, we want to mention currently available immunotherapies that may treat HG-ESS.

Targets of immune checkpoint inhibitors include programmed cell death protein-1 (PD1), and its ligands, PDL1/PDL2, mucin protein 3 (Tim3), and its ligand galectin-9, T cell immunoglobulin, and CTL-associated antigen 4 (CTLA-4). Blocking CTLA-4 while priming has been reported to the CD8+T cell accumulation leading to the production of effector cytokines like INF- γ . For example, CTLA-4 blockade successfully showed decreased tumor size in the mouse stromal cancer model (49). Numbers of tumoral CD4+ and CD8+ T-cells or CD8/Treg ratio in tumors are not affected by CTLA-4 blockade. Still, the increased production of IFN- γ from tumoral CD8+ T-cells shows the benefit of CTLA-4 inhibition (50).

PD1 is exclusively expressed in immune cells such as T-cells. Meanwhile, PD-L1 is widely expressed by different cells, especially tumor cells. The interaction of PD1 and PD-L1 is one of the significant immune escape mechanisms of tumor cells. PD-L1 mRNA expression is highly upregulated in stromal cancer cells as well as heterogeneously expressed across tumor tissue (51). One confusing point of PD-L1 is that patients with low PD-L1 expression may have higher metastatic risk than patients with high PD-L1 expression. The analysis of immune checkpoint molecules from stromal cancers found PD1, lymphocyte activation gene 3 (LAG3), and T-cell immunoglobulin mucin 3 (TIM3) upregulation on tumor-infiltrating T-cells compared matched control blood cells (52). Although PD-L1 expression in ESTs has not been studied systemically, PD-L1 has been positively expressed in primary tumors of 77% patients and 30-40% in metastatic lesions from 88 cases of uterine cancer (53). Although this report revealed PD-L1 or PD-1 expression is not directly associated with the prognosis, the origin of cells was not categorized, so further detail study from EST patients is required. Considering the prognostic value of PD-L1 in other stromal cancers, the importance of analyses in ESTs seems to be required.

The next considered immune checkpoint in stromal cancers are TIM3 and its binding partner, galectin-9. TIM3 is expressed on immune cells, while galectin-9 is expressed on cancer cells. The pathway of TIM3 and galectin-9 has been known for their role in cancer malignancies. Blocking this pathway is being actively investigated in the meaning of immune checkpoint inhibition (54, 55). Studies on TIM3 revealed NK cells and tumor tissues show the expression of TIM3 and galectin-9, respectively (55, 56). This shows TIM3/galectin-9 may also have an essential role in HG-ESS, even though the direct evidence is low. Currently, Nivolumab which inhibits PD-1 is under clinical trials with or without the combination of Ipilimumab, which inhibits CTLA-4 (57). It is not easy to expect how the outcome of the trials will be, but immune checkpoint inhibitors can be an excellent candidate in HG-ESS therapy in the future.

Cytokine-based immunotherapy can be the following strategy for HG-ESS. Type I interferons such as IFN α are a physiological danger signal that promotes Th1 responses and memory T-cell differentiation. IFN α treatment combined with imatinib remarkably achieved complete responses in stromal cancer patients (58). IFN γ is well-known for its innate and adaptive immunity role and is produced by activated NK cells, NKT cells, CD4+ T-cells, and CD8+ T-cells. IFN γ was decreased in stromal cancer cell patients, but IFN γ producing cell subsets increased significantly after IFN α treatment. Furthermore, tumorinfiltrating leukocytes (TILs) of the patients actively expressed IFN γ after IFN α treatment (58).

Immune cell therapy is a highly focused area in cancer therapy. For example, the chimeric antigen receptor (CAR) T-cells are genetically modified specific cancer-specific T lymphocytes produced against a particular tumor antigen of a specific cancer cell. T-cells are isolated from a patient's peripheral blood and then activated. Retroviral or lentiviral transduction with a CAR lets the T-cell express the surface receptor, explicitly recognizing the tumor cells with the cognate antigen. Several studies observed CAR-T-cells are effective in stromal cancers and uterine cancers, which is also a promising therapeutic future of HG-ESS (59, 60). These results show that CAR T-cells have a substantial role in the immunotherapy against stromal cancers, including ESS. Additionally, a recent finding shows active neutrophils drive unconventional T cells to mediate resistance to sarcomas in mouse and some human cancer (61). With the help of neutrophils, T cells are polarized to UTC $\alpha\beta$ and type 1 immunity is strongly activated, which may lead to the resistance to the stromal tumors including HG-ESS and other ESTs.

The strategies stated in this section, such as checkpoint inhibitors, cytokine therapy, and immune cell therapy, are not being vigorously studied for the treatment of HG-ESS currently. However, the potential of immunotherapy is highly promising considering the successful results from the other stromal cell tumors and uterine cancers. The need of promising survival of patients still exists with advanced HG-ESS patients with cytoreduction surgery. Because the complete removal of the tumor is not available in patients with advanced cancer, uncertain radiotherapy and chemotherapy have been the only options for those patients. So, the development of immune therapy will be the next therapeutic option for patients with advanced HG-ESS.

CONCLUSIONS

Recent advances in Next Generation Sequencing (NGS) have made tremendous efforts to incorporate the immunohistochemical and morphological EST classifications. This new change enabled molecular subclassifications, making HG-ESS identification clearer than before. The purpose of the molecular classification of ESTs is to understand the molecular biology to the development of specifictargeted therapies for each subcategory. This is very important for planning treatment strategies for metastatic disease. Therefore, we will observe the discovery of new individuals and gradually replace histopathological classification with molecular classification based on genetic analysis.

Scientific and medical evidence highly supports the perception that host immunity can be suppressed in many different mechanisms to eradicate and control stromal cancers. It is always complicated to fight rare cancers with various genetic

REFERENCES

- Akaev I, Yeoh CC, Rahimi S. Update on Endometrial Stromal Tumours of the Uterus. *Diagnostics (Basel)* (2021) 11(3):429. doi: 10.3390/diagnostics11030429
- Norris HJ, Taylor HB. Mesenchymal Tumors of the Uterus. I. A Clinical and Pathological Study of 53 Endometrial Stromal Tumors. *Cancer* (1966) 19(6):755– 66. doi: 10.1002/1097-0142(196606)19:6<755::aid-cncr2820190604>3.0.co;2-u
- Brahmi M, Franceschi T, Treilleux I, Pissaloux D, Ray-Coquard I, Dufresne A, et al. Molecular Classification of Endometrial Stromal Sarcomas Using RNA Sequencing Defines Nosological and Prognostic Subgroups With Different Natural History. *Cancers (Basel)* (2020) 12(9):2604. doi: 10.3390/cancers12092604

mutations. However, new results configure the actions, types, and prognostic significance of TILs and clarify the mechanisms. TILs can be handled directly or in combination with other molecular therapeutic strategies to optimize tumor cell death. However, limiting the toxicity of this strategy should be considered. Immunotherapies are still in very early steps in experiments and development, but their potential in cancer therapy is tremendous and must be explored robustly to cure patients with ESS.

HG-ESS patients with advanced-stage have few therapeutic options when the tumor cannot be surgically removed ideally. However, adjuvant radiotherapy and chemotherapy have a prominent disadvantage, which shows inconsistent and controversial therapeutic efficiency. Personalized and tailored immunotherapy such as cytokine therapies, immune checkpoint inhibitors, and immune cell therapies remarkably succeeded in several advanced cancers, including stromal cancers and uterine cancers. This is why immune therapy should be considered in HG-ESS patients. Furthermore, based on the advance of knowledge of immune therapies in HG-ESS, the new strategies can also be applied to en bloc resection-available HG-ESS, LG-ESS, and UUS in the future (**Figure 1B**).

AUTHOR CONTRIBUTIONS

YK and DK wrote the original draft. WJS and JH supervised and finished the manuscript. All authors contributed to the article and approved the submitted version.

FUNDING

JH was supported by research grants from Daegu Catholic University in 2021 (20213022).

ACKNOWLEDGMENTS

The authors would like to thank Professor Chang Ho Cho of Daegu Catholic University School of Medicine for providing generous support and discussions.

- Capozzi VA, Monfardini L, Ceni V, Cianciolo A, Butera D, Gaiano M, et al. Endometrial Stromal Sarcoma: A Review of Rare Mesenchymal Uterine Neoplasm. J Obstet Gynaecol Res (2020) 46(11):2221–36. doi: 10.1111/jog.14436
- Rizzo A, Pantaleo MA, Saponara M, Nannini M. Current Status of the Adjuvant Therapy in Uterine Sarcoma: A Literature Review. World J Clin cases (2019) 7(14):1753–63. doi: 10.12998/wjcc.v7.i14.1753
- Huynh KD, Fischle W, Verdin E, Bardwell VJ. BCoR, a Novel Corepressor Involved in BCL-6 Repression. *Genes Dev* (2000) 14(14):1810–23. doi: 10.1101/gad.14.14.1810
- Astolfi A, Fiore M, Melchionda F, Indio V, Bertuccio SN, Pession A. BCOR Involvement in Cancer. *Epigenomics* (2019) 11(7):835–55. doi: 10.2217/epi-2018-0195

- Kelly MJ, So J, Rogers AJ, Gregory G, Li J, Zethoven M, et al. Bcor Loss Perturbs Myeloid Differentiation and Promotes Leukaemogenesis. *Nat Commun* (2019) 10(1):1347. doi: 10.1038/s41467-019-09250-6
- Lee Y, Rio DC. Mechanisms and Regulation of Alternative Pre-mRNA Splicing. Annu Rev Biochem (2015) 84:291–323. doi: 10.1146/annurevbiochem-060614-034316
- Rahman MA, Krainer AR, Abdel-Wahab O. SnapShot: Splicing Alterations in Cancer. Cell (2020) 180(1):208–208.e201. doi: 10.1016/j.cell.2019.12.011
- Lee CH, Marino-Enriquez A, Ou W, Zhu M, Ali RH, Chiang S, et al. The Clinicopathologic Features of YWHAE-FAM22 Endometrial Stromal Sarcomas: A Histologically High-Grade and Clinically Aggressive Tumor. *Am J Surg Pathol* (2012) 36(5):641–53. doi: 10.1097/PAS.0b013e31824a7b1a
- Lee CH, Nucci MR. Endometrial Stromal Sarcoma-the New Genetic Paradigm. *Histopathology* (2015) 67(1):1–19. doi: 10.1111/his.12594
- Lewis N, Soslow RA, Delair DF, Park KJ, Murali R, Hollmann TJ, et al. ZC3H7B-BCOR High-Grade Endometrial Stromal Sarcomas: A Report of 17 Cases of a Newly Defined Entity. *Mod Pathol* (2018) 31(4):674–84. doi: 10.1038/modpathol.2017.162
- Juckett LT, Lin DI, Madison R, Ross JS, Schrock AB, Ali S. A Pan-Cancer Landscape Analysis Reveals a Subset of Endometrial Stromal and Pediatric Tumors Defined by Internal Tandem Duplications of BCOR. *Oncology* (2019) 96(2):101–9. doi: 10.1159/000493322
- Dickson BC, Lum A, Swanson D, Bernardini MQ, Colgan TJ, Shaw PA, et al. Novel EPC1 Gene Fusions in Endometrial Stromal Sarcoma. *Genes Chromosomes Cancer* (2018) 57(11):598–603. doi: 10.1002/gcc.22649
- Cotzia P, Benayed R, Mullaney K, Oliva E, Felix A, Ferreira J, et al. Undifferentiated Uterine Sarcomas Represent Under-Recognized High-Grade Endometrial Stromal Sarcomas. *Am J Surg Pathol* (2019) 43(5):662– 9. doi: 10.1097/PAS.00000000001215
- Chiang S, Lee CH, Stewart CJR, Oliva E, Hoang LN, Ali RH, et al. BCOR is a Robust Diagnostic Immunohistochemical Marker of Genetically Diverse High-Grade Endometrial Stromal Sarcoma, Including Tumors Exhibiting Variant Morphology. *Mod Pathol* (2017) 30(9):1251–61. doi: 10.1038/ modpathol.2017.42
- Chiang S, Cotzia P, Hyman DM, Drilon A, Tap WD, Zhang L, et al. NTRK Fusions Define a Novel Uterine Sarcoma Subtype With Features of Fibrosarcoma. Am J Surg Pathol (2018) 42(6):791-8. doi: 10.1097/ PAS.000000000001055
- Croce S, Hostein I, Longacre TA, Mills AM, Perot G, Devouassoux-Shisheboran M, et al. Uterine and Vaginal Sarcomas Resembling Fibrosarcoma: A Clinicopathological and Molecular Analysis of 13 Cases Showing Common NTRK-Rearrangements and the Description of a COL1A1-PDGFB Fusion Novel to Uterine Neoplasms. *Mod Pathol* (2019) 32(7):1008–22. doi: 10.1038/s41379-018-0184-6
- Grindstaff SL, DiSilvestro J, Hansen K, DiSilvestro P, Sung CJ, Quddus MR. COL1A1-PDGFB Fusion Uterine Fibrosarcoma: A Case Report With Treatment Implication. *Gynecol Oncol Rep* (2020) 31:100523. doi: 10.1016/ j.gore.2019.100523
- Michal M, Hajkova V, Skalova A, Michal M. STRN-NTRK3-Rearranged Mesenchymal Tumor of the Uterus: Expanding the Morphologic Spectrum of Tumors With NTRK Fusions. *Am J Surg Pathol* (2019) 43(8):1152–4. doi: 10.1097/PAS.00000000001292
- Hoang L, Chiang S, Lee CH. Endometrial Stromal Sarcomas and Related Neoplasms: New Developments and Diagnostic Considerations. *Pathology* (2018) 50(2):162–77. doi: 10.1016/j.pathol.2017.11.086
- 23. Kruse AJ, Croce S, Kruitwagen RF, Riedl RG, Slangen BF, Van Gorp T, et al. Aggressive Behavior and Poor Prognosis of Endometrial Stromal Sarcomas With YWHAE-FAM22 Rearrangement Indicate the Clinical Importance to Recognize This Subset. Int J Gynecol Cancer (2014) 24(9):1616–22. doi: 10.1097/igc.00000000000278
- 24. Lin DI, Hemmerich A, Edgerly C, Duncan D, Severson EA, Huang RSP, et al. Genomic Profiling of BCOR-Rearranged Uterine Sarcomas Reveals Novel Gene Fusion Partners, Frequent CDK4 Amplification and CDKN2A Loss. *Gynecol Oncol* (2020) 157(2):357–66. doi: 10.1016/j.ygyno.2020.02.024
- 25. Lin DI, Huang RSP, Mata DA, Decker B, Danziger N, Lechpammer M, et al. Clinicopathological and Genomic Characterization of BCORL1-Driven High-Grade Endometrial Stromal Sarcomas. *Mod Pathol* (2021) 34(12):2200–10. doi: 10.1038/s41379-021-00873-z

- Marino-Enriquez A, Lauria A, Przybyl J, Ng TL, Kowalewska M, Debiec-Rychter M, et al. BCOR Internal Tandem Duplication in High-Grade Uterine Sarcomas. *Am J Surg Pathol* (2018) 42(3):335–41. doi: 10.1097/PAS.00000000000993
- Kim J, Bae JS. Tumor-Associated Macrophages and Neutrophils in Tumor Microenvironment. *Mediators Inflamm* (2016) 2016, 6058147. doi: 10.1155/ 2016/6058147
- Lin Y, Xu J, Lan H. Tumor-Associated Macrophages in Tumor Metastasis: Biological Roles and Clinical Therapeutic Applications. J Hematol Oncol (2019) 12(1):76. doi: 10.1186/s13045-019-0760-3
- Najafi M, Goradel NH, Farhood B, Salehi E, Solhjoo S, Toolee H, et al. Tumor Microenvironment: Interactions and Therapy. J Cell Physiol (2019) 234 (5):5700–21. doi: 10.1002/jcp.27425
- De Palma M, Venneri MA, Galli R, Sergi Sergi L, Politi LS, Sampaolesi M, et al. Tie2 Identifies a Hematopoietic Lineage of Proangiogenic Monocytes Required for Tumor Vessel Formation and a Mesenchymal Population of Pericyte Progenitors. *Cancer Cell* (2005) 8(3):211–26. doi: 10.1016/ j.ccr.2005.08.002
- Movahedi K, Guilliams M, Van den Bossche J, Van den Bergh R, Gysemans C, Beschin A, et al. Identification of Discrete Tumor-Induced Myeloid-Derived Suppressor Cell Subpopulations With Distinct T Cell-Suppressive Activity. *Blood* (2008) 111(8):4233–44. doi: 10.1182/blood-2007-07-099226
- Elpek KG, Cremasco V, Shen H, Harvey CJ, Wucherpfennig KW, Goldstein DR, et al. The Tumor Microenvironment Shapes Lineage, Transcriptional, and Functional Diversity of Infiltrating Myeloid Cells. *Cancer Immunol Res* (2014) 2(7):655–67. doi: 10.1158/2326-6066.CIR-13-0209
- 33. Fujiwara T, Fukushi J, Yamamoto S, Matsumoto Y, Setsu N, Oda Y, et al. Macrophage Infiltration Predicts a Poor Prognosis for Human Ewing Sarcoma. Am J Pathol (2011) 179(3):1157-70. doi: 10.1016/j.ajpath. 2011.05.034
- 34. Nabeshima A, Matsumoto Y, Fukushi J, Iura K, Matsunobu T, Endo M, et al. Tumour-Associated Macrophages Correlate With Poor Prognosis in Myxoid Liposarcoma and Promote Cell Motility and Invasion via the HB-EGF-EGFR-PI3K/Akt Pathways. Br J Cancer (2015) 112(3):547–55. doi: 10.1038/ bjc.2014.637
- 35. Stahl D, Gentles AJ, Thiele R, Gutgemann I. Prognostic Profiling of the Immune Cell Microenvironment in Ewing s Sarcoma Family of Tumors. Oncoimmunology (2019) 8(12):e1674113. doi: 10.1080/2162402X.2019.1674113
- 36. Chen L, Oke T, Siegel N, Cojocaru G, Tam AJ, Blosser RL, et al. The Immunosuppressive Niche of Soft-Tissue Sarcomas is Sustained by Tumor-Associated Macrophages and Characterized by Intratumoral Tertiary Lymphoid Structures. *Clin Cancer Res* (2020) 26(15):4018–30. doi: 10.1158/ 1078-0432.CCR-19-3416
- Stroncek DF, Ren J, Lee DW, Tran M, Frodigh SE, Sabatino M, et al. Myeloid Cells in Peripheral Blood Mononuclear Cell Concentrates Inhibit the Expansion of Chimeric Antigen Receptor T Cells. *Cytotherapy* (2016) 18 (7):893–901. doi: 10.1016/j.jcyt.2016.04.003
- Newman AM, Liu CL, Green MR, Gentles AJ, Feng W, Xu Y, et al. Robust Enumeration of Cell Subsets From Tissue Expression Profiles. *Nat Methods* (2015) 12(5):453–7. doi: 10.1038/nmeth.3337
- Ali HR, Chlon L, Pharoah PD, Markowetz F, Caldas C. Patterns of Immune Infiltration in Breast Cancer and Their Clinical Implications: A Gene-Expression-Based Retrospective Study. *PLoS Med* (2016) 13(12):e1002194. doi: 10.1371/journal.pmed.1002194
- Xiong Y, Wang K, Zhou H, Peng L, You W, Fu Z. Profiles of Immune Infiltration in Colorectal Cancer and Their Clinical Significant: A Gene Expression-Based Study. *Cancer Med* (2018) 7(9):4496–508. doi: 10.1002/cam4.1745
- Kubler K, Ayub TH, Weber SK, Zivanovic O, Abramian A, Keyver-Paik MD, et al. Prognostic Significance of Tumor-Associated Macrophages in Endometrial Adenocarcinoma. *Gynecol Oncol* (2014) 135(2):176–83. doi: 10.1016/j.ygyno.2014.08.028
- Roberts SS, Chou AJ, Cheung NK. Immunotherapy of Childhood Sarcomas. Front Oncol (2015) 5:181:181. doi: 10.3389/fonc.2015.00181
- Coley WB. II. Contribution to the Knowledge of Sarcoma. Ann Surg (1891) 14 (3):199–220. doi: 10.1097/0000658-189112000-00015
- 44. McCarthy EF. The Toxins of William B. Coley and the Treatment of Bone and Soft-Tissue Sarcomas. *Iowa Orthop J* (2006) 26:154–8.
- 45. Rook G. Tumours and Coley's Toxins. Nature (1992) 357(6379):545. doi: 10.1038/357545a0

- Strebhardt K, Ullrich A. Paul Ehrlich's Magic Bullet Concept: 100 Years of Progress. Nat Rev Cancer (2008) 8(6):473–80. doi: 10.1038/nrc2394
- de Visser KE, Eichten A, Coussens LM. Paradoxical Roles of the Immune System During Cancer Development. Nat Rev Cancer (2006) 6(1):24–37. doi: 10.1038/nrc1782
- Penn I. Sarcomas in Organ Allograft Recipients. *Transplantation* (1995) 60 (12):1485–91. doi: 10.1097/00007890-199560120-00020
- Balachandran VP, Cavnar MJ, Zeng S, Bamboat ZM, Ocuin LM, Obaid H, et al. Imatinib Potentiates Antitumor T Cell Responses in Gastrointestinal Stromal Tumor Through the Inhibition of Ido. *Nat Med* (2011) 17(9):1094– 100. doi: 10.1038/nm.2438
- Shoushtari AN, Van Tine BA, Schwartz GK. Novel Treatment Targets in Sarcoma: More Than Just the GIST. Am Soc Clin Oncol Educ Book (2014), e488–495. doi: 10.14694/EdBook_AM.2014.34.e488
- Bertucci F, Finetti P, Mamessier E, Pantaleo MA, Astolfi A, Ostrowski J, et al. PDL1 Expression is an Independent Prognostic Factor in Localized GIST. Oncoimmunology (2015) 4(5):e1002729. doi: 10.1080/2162402X.2014.1002729
- Seifert AM, Zeng S, Zhang JQ, Kim TS, Cohen NA, Beckman MJ, et al. PD-1/ PD-L1 Blockade Enhances T-Cell Activity and Antitumor Efficacy of Imatinib in Gastrointestinal Stromal Tumors. *Clin Cancer Res* (2017) 23(2):454–65. doi: 10.1158/1078-0432.CCR-16-1163
- 53. Engerud H, Berg HF, Myrvold M, Halle MK, Bjorge L, Haldorsen IS, et al. High Degree of Heterogeneity of PD-L1 and PD-1 From Primary to Metastatic Endometrial Cancer. *Gynecol Oncol* (2020) 157(1):260–7. doi: 10.1016/j.ygyno.2020.01.020
- da Silva IP, Gallois A, Jimenez-Baranda S, Khan S, Anderson AC, Kuchroo VK, et al. Reversal of NK-Cell Exhaustion in Advanced Melanoma by Tim-3 Blockade. *Cancer Immunol Res* (2014) 2(5):410–22. doi: 10.1158/2326-6066.CIR-13-0171
- Komita H, Koido S, Hayashi K, Kan S, Ito M, Kamata Y, et al. Expression of Immune Checkpoint Molecules of T Cell Immunoglobulin and Mucin Protein 3/Galectin-9 for NK Cell Suppression in Human Gastrointestinal Stromal Tumors. Oncol Rep (2015) 34(4):2099–105. doi: 10.3892/or.2015.4149
- 56. Moore M, Ring KL, Mills AM. TIM-3 in Endometrial Carcinomas: An Immunotherapeutic Target Expressed by Mismatch Repair-Deficient and

Intact Cancers. Mod Pathol (2019) 32(8):1168-79. doi: 10.1038/s41379-019-0251-7

- 57. Clinical Trials.gov. USA: U.S. National Library of Medicine (Accessed January 6th 2022).
- Chen LL, Chen X, Choi H, Sang H, Chen LC, Zhang H, et al. Exploiting Antitumor Immunity to Overcome Relapse and Improve Remission Duration. *Cancer Immunol Immunother* (2012) 61(7):1113–24. doi: 10.1007/s00262-011-1185-1
- Katz SC, Burga RA, Naheed S, Licata LA, Thorn M, Osgood D, et al. Anti-KIT Designer T Cells for the Treatment of Gastrointestinal Stromal Tumor. *J Transl Med* (2013) 11:46. doi: 10.1186/1479-5876-11-46
- Di Tucci C, Capone C, Galati G, Iacobelli V, Schiavi MC, Di Donato V, et al. Immunotherapy in Endometrial Cancer: New Scenarios on the Horizon. J Gynecol Oncol (2019) 30(3):e46. doi: 10.3802/jgo.2019.30.e46
- Ponzetta A, Carriero R, Carnevale S, Barbagallo M, Molgora M, Perucchini C, et al. Neutrophils Driving Unconventional T Cells Mediate Resistance Against Murine Sarcomas and Selected Human Tumors. *Cell* (2019) 178(2):346– 60.e324. doi: 10.1016/j.cell.2019.05.047

Conflict of Interest: The authors declare that the research was conducted in the absence of any commercial or financial relationships that could be construed as a potential conflict of interest.

Publisher's Note: All claims expressed in this article are solely those of the authors and do not necessarily represent those of their affiliated organizations, or those of the publisher, the editors and the reviewers. Any product that may be evaluated in this article, or claim that may be made by its manufacturer, is not guaranteed or endorsed by the publisher.

Copyright © 2022 Kim, Kim, Sung and Hong. This is an open-access article distributed under the terms of the Creative Commons Attribution License (CC BY). The use, distribution or reproduction in other forums is permitted, provided the original author(s) and the copyright owner(s) are credited and that the original publication in this journal is cited, in accordance with accepted academic practice. No use, distribution or reproduction is permitted which does not comply with these terms.