



# Response Evaluation of Choroidal Melanoma After Brachytherapy Using Diffusion-Weighted Magnetic Resonance Imaging (DW-MRI): Preliminary Findings

Flávia B. C. S. N. Bitencourt<sup>1</sup>, Almir G. V. Bitencourt<sup>2\*</sup>, Martha M. M. Chojniak<sup>3</sup>, Juliana O. Souza<sup>2</sup>, Douglas G. Castro<sup>4</sup>, Antônio Cassio A. Pellizzon<sup>4</sup> and Rubens Chojniak<sup>2</sup>

<sup>1</sup> Diagnostic Center in Ophthalmology, Fleury Medicina e Saúde, São Paulo, Brazil, <sup>2</sup> Imaging Department, A.C.Camargo Cancer Center, São Paulo, Brazil, <sup>3</sup> Ophthalmology Department, A.C.Camargo Cancer Center, São Paulo, Brazil, <sup>4</sup> Radiation Oncology Department, A.C.Camargo Cancer Center, São Paulo, Brazil

#### **OPEN ACCESS**

#### Edited by:

Roger M. Bourne, University of Sydney, Australia

#### Reviewed by:

Johanna Patricia Adevoso Canal, University of the Philippines Manila, Philippines Rossella Canese, Istituto Superiore di Sanità (ISS), Italy

\*Correspondence: Almir G. V. Bitencourt almir.bitencourt@accamargo.org.br

#### Specialty section:

This article was submitted to Cancer Imaging and Image-directed Interventions, a section of the journal Frontiers in Oncology

> Received: 03 March 2020 Accepted: 28 April 2020 Published: 19 May 2020

#### Citation:

Bitencourt FBCSN, Bitencourt AGV, Chojniak MMM, Souza JO, Castro DG, Pellizzon ACA and Chojniak R (2020) Response Evaluation of Choroidal Melanoma After Brachytherapy Using Diffusion-Weighted Magnetic Resonance Imaging (DW-MRI): Preliminary Findings. Front. Oncol. 10:825. doi: 10.3389/fonc.2020.00825 **Purpose:** To evaluate the role of diffusion-weighted magnetic resonance imaging (DW-MRI) in the assessment of therapeutic response in patients with choroidal melanoma treated with brachytherapy.

**Materials and Methods:** We performed a prospective, unicentric study which included patients with choroidal melanoma and indication for brachytherapy. Three DW-MRI examinations were proposed for each patient, one before and two after treatment. The apparent diffusion coefficient (ADC) value was calculated on DW-MRI and compared with local tumor control assessed by ophthalmologic follow-up.

**Results:** From 07/2018 to 06/2019, 19 patients were recruited, 13 of whom underwent follow-up examinations. Patients' ages ranged from 24 to 78 years and 52.9% were male. At the ocular ultrasound, the mean tumor thickness and diameter were 6.3 and 11.5 mm, respectively. Two patients (15.4%) showed signs of tumor progression during follow-up (7 and 9 months after treatment). There was no statistically significant difference in tumor size between MR before and after treatment, however, there was a significant reduction in mean ADC in patients with progression (p = 0.02).

**Conclusion:** DW-MRI is a promising method for monitoring patients with choroidal melanoma; reduction in the mean ADC values between pre-treatment MRI and the first post-treatment MRI may be related to the lack of response to brachytherapy and increased risk of disease progression.

Keywords: eye neoplasms, melanoma, diffusion magnetic resonance imaging, brachytherapy, response evaluation criteria in solid tumors

## INTRODUCTION

Despite being the most common primary intraocular tumor in adults, choroidal melanoma is a rare disease, with high morbidity and mortality (1, 2). Patients who do not undergo local treatment have higher mortality in 5 years when compared to treated patients (3). Brachytherapy has been used in the treatment of choroidal melanoma because it allows for conservation of the eyeball and provides

1

a similar prognosis to patients treated by enucleation (4-9). However, up to 50% of patients may progress with distant metastasis regardless of the local treatment (10). Failure in local tumor control after brachytherapy is relatively rare (11, 12), but patients who experience tumor recurrence or progression have a higher risk of developing distant metastases (13). For this reason, it is essential to monitor these patients closely after treatment.

Currently, the most common imaging method for assessing choroidal melanoma is ocular ultrasound. This method assists in confirming the diagnosis, and in estimating the size and location of the tumor for treatment planning and follow-up. However, when assessing therapeutic response after brachytherapy, the reduction in tumor size by ultrasonography is not apparent until six months after treatment (14, 15). Magnetic resonance imaging (MRI) is another available imaging method for assessing tumor size, presence of extra-scleral extension, or associated retinal and choroidal detachments, which could also be used for brachytherapy planning and control (16–18). However, this method is not routinely used due to its high cost and time of examination, in addition to limited availability in some centers.

The diffusion-weighted MRI (DW-MRI) is a functional MR sequence that assesses the mobility of water molecules, which is closely related to tissue cellularity and integrity of cell membranes. DW-MRI has been used as an important parameter for diagnosis, prognosis and, mainly, for assessing response to treatment in several types of cancer, including head and neck tumors (19-21). Some authors have demonstrated that DW-MRI can be useful in the evaluation of intraocular tumors, including in cases of choroidal melanoma (17, 22-24). Recent studies have suggested that DW-MRI can be used to assess early therapeutic response in patients undergoing proton beam radiotherapy (25-27). Thus, we believe that DW-MRI can also be applied to patients undergoing brachytherapy, allowing early identification of those who have failed local treatment, making it possible to reduce mortality in these cases through early diagnosis and retreatment.

The aim of this study was to evaluate the role of DW-MRI in the assessment of therapeutic response in patients with choroidal melanoma treated with brachytherapy.

#### MATERIALS AND METHODS

This prospective, single-center study, approved by the institutional research ethics committee, included patients diagnosed with choroidal melanoma and selected for brachytherapy, from July 2018 to June 2019. Exclusion criteria were: patients with tumor thickness less than 4 mm, due to technical difficulty to perform DW-MRI evaluation in these cases; patients with contraindications for MRI (e.g., presence of pacemaker, metallic prosthesis, claustrophobia, etc); and those who had no follow-up at the institution. In the study period, 53 patients underwent brachytherapy for choroidal melanoma at the institution, making them eligible for inclusion in the study. Of these, 34 patients were not included for various reasons (**Figure 1**). The remaining 19 patients were included in the study and underwent the first MRI exam before brachytherapy.

Of these, two patients were excluded from the follow-up: one had a very small tumor that was not well characterized at DWI; the other patient had a final diagnosis of prostate adenocarcinoma metastasis. In addition to these, four patients did not undergo follow-up examinations (**Figure 1**). Therefore, 13 patients underwent follow-up MRI examinations, of which eight underwent three MRI exams and five patients underwent only two exams.

After agreeing to participate in the study and signing the informed consent form, three MRI exams were proposed for each patient: (MR1) before brachytherapy; (MR2) 1–4 months after treatment; (MR3) 5–8 months after treatment. Because most patients were from other cities or states, the follow-up exams were scheduled according to the patient's consultation dates at the institution.

The brachytherapy protocol at the institution uses episcleral radioactive plaques with iodine-125 (I-125) or ruthenium-106 (Ru-106). The radiation dose was programmed by the physics and radiation oncology departments based on recommendations by the American Brachytherapy Society (7). The choice of the plaque diameter was made by adding 2-4 mm to the largest tumor diameter to have a safety margin of at least 1-2 mm on each side. A dose of 85 Gy was delivered by a minimum dose rate of 0.6 Gy/h at the lesion apex. A margin of 1 millimeter corresponding to sclera thickness was added to the true height value. Dose to the base was then calculated and limited to a range between 250 and 400 Gy, to follow our institutional protocol. Plaques were surgically placed and removed in a special operating room, with radiological protection, under general anesthesia. The surgical procedure consisted of: indirect binocular ophthalmoscopy to locate the lesion, transpupillary transillumination to show the tumor margins, demarcation of these margins in the episcleral tissue with a surgical pen, positioning of the plaque in correct alignment with the tumor, and suture of the plaque in the scleral tissue by progressing points positioned on the plate handles.

Local tumor control was evaluated by ophthalmological monitoring with fundoscopy and ultrasound. For evaluation of the local therapeutic response, local tumor control was defined as stabilization or reduction of the lesion dimensions on ultrasound after treatment. Ocular ultrasonography was performed with high frequency probes (10–50 mHz), measuring the lesion in three axes, including maximum thickness and basal diameters. In the absence of local tumor control after the initial treatment, a second treatment with brachytherapy may have been indicated before surgical treatment.

MR images were obtained in a 1.5T device (Achieva, Philips Healthcare, Best, Netherlands), with non-enhanced T1 and T2 weighted multiplanar sequences, using a dedicated coil: Axial T1 (TR/TE: 536/25 ms; Matrix: 200  $\times$  198; Slice thickness: 2 mm; FOV: 120 mm; Acquisition time: 2:16); Axial T2 SPAIR (TR/TE: 4132/90 ms; Matrix: 220  $\times$  213; Slice thickness: 1.82 mm; FOV: 120 mm; Acquisition time: 3:22); Axial Balance (TR/TE: 6.0/3.0 ms; Matrix: 308  $\times$  307; Slice thickness: 0.6 mm; FOV: 180 mm; Acquisition time: 2:10); Coronal T2 (TR/TI: 4144/180 ms; TE: 80 ms; Matrix: 188  $\times$  179; Slice thickness: 3 mm; FOV: 120 mm; Acquisition time: 3:35). The DW-MRI

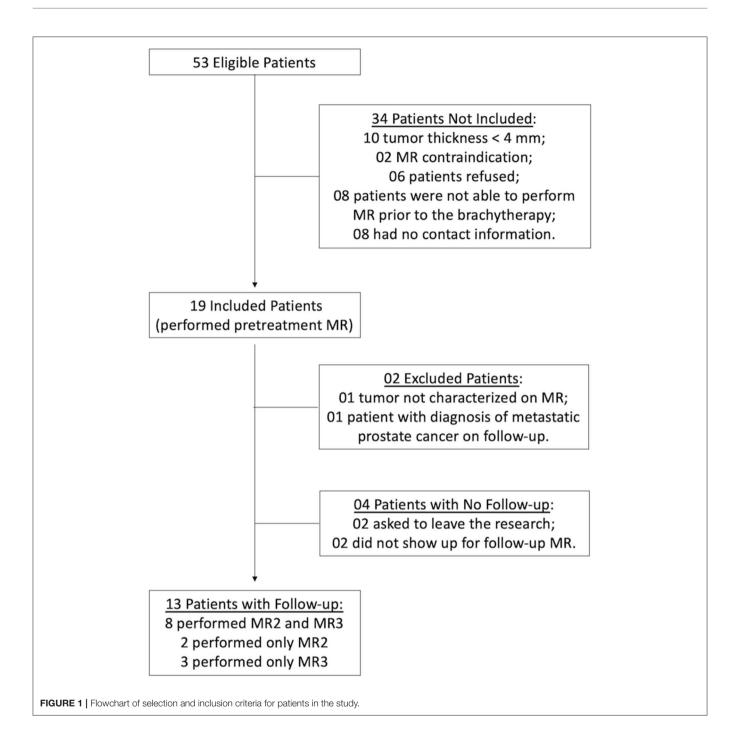

sequence was performed using the ASSET echo-planar imaging (EPI) technique in the axial plane (TR/TI: 5142/165 ms; TE: 76 ms; Matrix:  $72 \times 55$ ; Slice thickness: 2 mm; FOV: 140 mm; Acquisition time: 6:51). The sensitization of the diffusion gradients was applied in two orthogonal directions with b values of 0 and 1000 s/mm<sup>2</sup>. The DWI sequence was post-processed using Osirix software to obtain apparent diffusion coefficient (ADC) maps. For the patients included in the study, MRI images were evaluated by a single radiologist, with the purpose of adequately characterizing the lesion, in addition to determining

their behavior in the diffusion sequence and calculating the ADC values. A region of interest (ROI) was drawn to cover the whole tumor on ADC maps and used to calculate mean, median, minimum, and maximum ADC values (**Figure 2**).

Statistical analysis was performed using SPSS software version 20.0. Frequencies and percentages were used to describe categorical variables, and mean, standard-deviation (SD) and range were used to describe continuous variables. The size of the main tumor was determined by measurement of the major axes, as assessed by ultrasound and MRI. Differences in ADC values

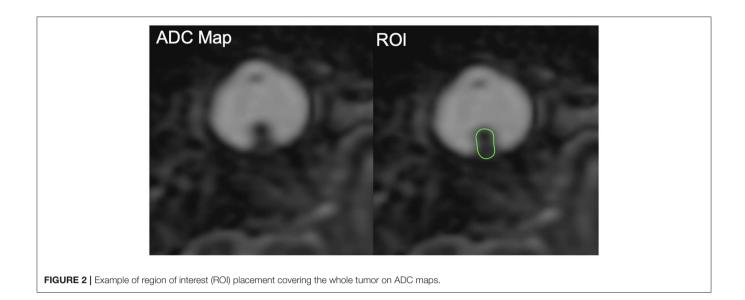

obtained before and after brachytherapy were compared between responders and nonresponders using the Mann-Whitney non-parametric test. Results that had a probability of type I error less than or equal to 5% ( $p \le 0.05$ ) were considered statistically significant.

#### RESULTS

The mean age of the included patients (n = 17) was 57 years (standard deviation [SD]: 15.5 years), ranging from 24 to 78 years, and nine patients (52.9%) were male. The tumor was found in the right eye in 9 patients (52.9%) and in the left eye in 8 patients (47.1%). The most frequent location was the upper temporal quadrant in 10 cases (58.8%), followed by the lower temporal quadrant in 4 cases (23.5%), lower nasal, upper nasal and lower quadrants in 1 case each (5.9 %). On ocular ultrasound, the mean thickness of the tumors was 6.3 mm (SD: 2.0 mm), ranging from 4 to 9 mm, and the mean base diameter was 11.5 mm (SD: 2.3 mm), ranging from 7 to 15 mm. At initial MRI, the mean thickness of the tumors was 5.9 mm (SD: 2.1 mm), ranging from 3 to 10 mm, and the mean diameter of the base was 10.2 mm (SD: 2.2 mm), ranging from 7 to 14 mm. The mean ADC values from the initial MRI exam was 0.96  $\times$  10<sup>-3</sup> mm<sup>2</sup>/s (SD:  $0.25 \times 10^{-3} \text{ mm}^2/\text{s}$ ), ranging from 0.49 to  $1.55 \times 10^{-3} \text{ mm}^2/\text{s}$ .

Considering all patients who underwent follow-up exams (n = 13), no significant differences were observed in the means of tumor size or ADC values between MR1, MR2, and MR3. Most patients (n = 8; 61.5%) showed stability (variation less than 10%) or increased mean ADC values after treatment (**Figure 3**). The mean time of clinical follow-up after brachytherapy ranged from 4 to 15 months, with 11 patients (84.6%) having been followed for more than 6 months. Most patients (n = 11; 84.6%) showed stability of the lesion dimensions on ocular ultrasound after brachytherapy. However, two patients showed signs of disease progression during follow-up:

- One patient presented an increase in tumor size 7 months after brachytherapy (from  $11 \times 6 \text{ mm}$  to  $13 \times 7 \text{ mm}$ ), so a second brachytherapy was performed. This patient did not undergo MR2. There was a slight increase in the dimensions of the lesion (9 × 5 mm to  $10 \times 6 \text{ mm}$ ) and a reduction in the mean ADC values between MR1 (0.91 ×  $10^{-3} \text{mm}^2/\text{s}$ ) and MR3 (0.69 ×  $10^{-3} \text{mm}^2/\text{s}$ ).
- One patient presented an increase in tumor size 9 months after brachytherapy (from  $9 \times 4 \text{ mm}$  to  $13 \times 9 \text{ mm}$ ) and was submitted to enucleation. There was no significant change in the lesion size between MR1, MR2, and MR3; however, there was a reduction in mean ADC values between MR1 ( $1.24 \times 10^{-3} \text{mm}^2/\text{s}$ ) and MR2 ( $1.01 \times 10^{-3} \text{mm}^2/\text{s}$ ) (Figure 4).

Considering the variations in ADC values between the pretreatment MRI and the first post-treatment MRI, there was a significant reduction in the mean ADC in patients who presented disease progression (p = 0.02); there was no significant difference in the median, minimum, or maximum ADC values (**Table 1**).

## DISCUSSION

There is disagreement in the literature regarding the best criteria to assess prognosis in patients with choroidal melanoma. Damato et al. (10) and Deparis et al. (28) created an online tool to estimate the prognosis of uveal melanoma patients, including clinical, pathological, and genetic risk factors, which has already been validated in other populations (9, 26). Currently, the main risk factors considered for the development of metastasis are the size of the tumor at diagnosis and the gene expression profile (29). However, the way to obtain material for performing genetic tests is through intraocular biopsy. The most common procedure for this is fine needle aspiration biopsy (FNAB), either transscleral or transvitreous depending on the location of the tumor (30–32). The success rate of this procedure is very high (33). Complications are uncommon and include vitreous hemorrhage, retinal detachment and, rarely, extraocular extension (34). There

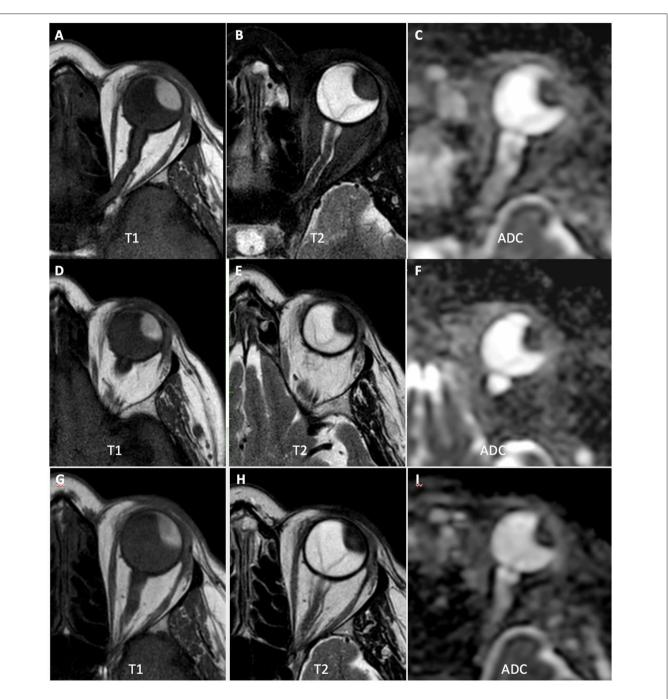

**FIGURE 3** | A 66-year-old patient with choroidal melanoma in the left eye (upper temporal quadrant, measuring  $15 \times 14 \times 9$  mm), was treated with brachytherapy. (**A–C**) MR1 showing tumor with high signal at T1-weighted images, low signal at T2-weighted images, and restricted diffusion on the ADC map (mean ADC: 0.90 ×  $10^{-3}$  mm<sup>2</sup>/s). (**D–F**) MR2 showing that the tumor had similar morphological characteristics and dimensions, but with a slight increase in ADC values compared to the initial examination (mean ADC: 0.97 × 10-3 mm<sup>2</sup>/s). (**G–I**) MR3 showing a slight reduction in tumor dimensions, with further increase in ADC values (mean ADC: 1.20 ×  $10^{-3}$  mm<sup>2</sup>/s).

have been reports of tumors remaining implanted in the vitreous after FNAB (35).

There is also disagreement in the literature concerning the role of local treatment in choroidal melanoma prognosis, and how to assess the response to treatment. There have been patients submitted to enucleation who end up developing metastasis, and there are also those who are left untreated who develop no complications. Even in patients with small choroidal melanoma treated with brachytherapy, the risk of distant metastasis is about 9% (36).

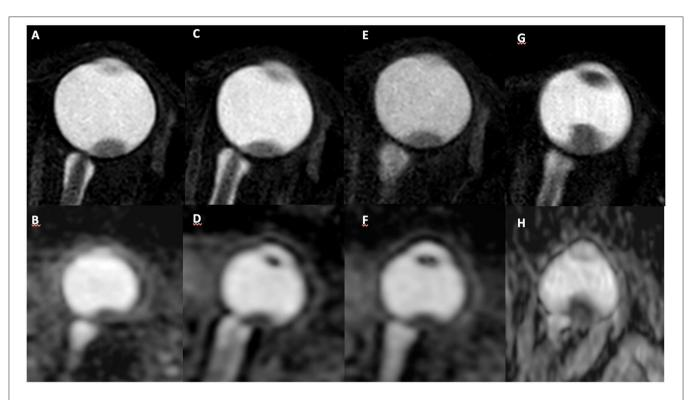

**FIGURE 4** | A 59-year-old patient with choroidal melanoma in the left eye (upper temporal quadrant, measuring  $9 \times 4$  mm), was submitted to brachytherapy. Pretreatment MR images: (A) axial T2-weighted sequence and (B) axial ADC map, with mean ADC of  $1.241 \times 10^{-3}$  mm<sup>2</sup>/s. MR images collected 3 months after treatment in the same sequences demonstrate stability of lesion size (C) and decreased ADC values (D) (mean ADC:  $1.007 \times 10^{-3}$  mm<sup>2</sup>/s). MR images 6 months after treatment show stability of the lesion size (E) and ADC values (F). MR images collected 9 months after treatment show an increase in lesion dimensions (G) (13  $\times$  9 mm) and decreased ADC values (H) (mean ADC:  $0.794 \times 10^{-3}$  mm<sup>2</sup>/s).

TABLE 1 | Variation in ADC values (× 10<sup>-3</sup> mm<sup>2</sup>/s) between pre and post-treatment MRI given in mean (range).

	Total ( <i>n</i> = 13)	Stable ( $n = 11$ )	Progression ( $n = 2$ )	р
Mean ADC	-0.02 (-23.90; 26.42)	3.86 (-15.89; 26.42)	-21.38 (-23.90; -18.86)	0.02
Median ADC	-0.85 (-36.01; 52.28)	1.45 (-36.01; 52.28)	-13.49 (-15.28; -11.69)	0.51
Minimum ADC	4.77 (-100; 226.32)	6.08 (-100; 226.32)	-0.47 (-35.11; 34.16)	1.00
Maximum ADC	-8.60 (-46.62; 11.98)	-4.81 (-24.80; 11.98)	-29.44 (-46.62; -12.26)	0.15

In the present study, we evaluated the use of DW-MRI in the response evaluation of patients with choroidal melanoma undergoing brachytherapy. Other authors have demonstrated the use of other MRI sequences to characterize melanomas, such as the T2 FLAIR sequence and post-contrast sequences to assess vascularization and perfusion of the lesion (37, 38). In our work, we used a more objective protocol and intravenous MRI contrast was not administered for two reasons. First, because the main objective of the work was to evaluate the DW-MRI sequence, which does not require contrast administration. Second, to facilitate the exam logistics, reduce the cost and time of acquisition, and avoid complications or adverse effects related to venipuncture or contrast administration.

One of the limitations of DW-MRI to evaluate intraocular tumors is the poor spatial resolution, which makes it difficult to analyze ADC values in very small tumors. For this reason, tumors <4 mm in thickness were not included in this study. The incorporation of MRI devices with a larger magnetic field and the development of specific coils can improve the resolution of this method, allowing better characterization of intraocular lesions and evaluation of even smaller lesions (39–41).

The mean ADC values before treatment observed here (0.997  $\pm$  0.248  $\times$  10<sup>-3</sup> mm<sup>2</sup>/s) were similar to the values described in other studies in the literature that used similar b-values for ADC calculation (ranging from 0.891  $\pm$  0.172 to 1.180  $\pm$  0.160  $\times$  10<sup>-3</sup> mm<sup>2</sup>/s) (22, 24–27, 42). In our study, there was a large variation among ADC values before treatment (ranging from 0.49 to 1.55  $\times$  10<sup>-3</sup> mm<sup>2</sup>/s), which can reflect differences in cellularity between different melanomas. Most prior studies did not report the ADC values range of choroidal melanomas; in the only study that reported it, the range was between 0.75 and 1.52  $\times$  10<sup>-3</sup> mm<sup>2</sup>/s).

Numerous studies in different tumor types have shown that ADC values changes after cancer treatments, including radiation therapy, providing early response assessment (43–45). While an increase in ADC values during therapy is frequently related to reduced cellularity in the tumor caused by treatment-induced cell death, a decrease in ADC values suggests poor response to treatment. In the present study, we observed a statistically significant reduction in the mean ADC values between pre-treatment MRI and the first post-treatment MRI in patients who presented disease progression. In a study that evaluated DW-MRI after treatment with proton beam radiotherapy, Foti et al. also demonstrated that an early increase in ADC values has a significant correlation with the tumor regression rate (25, 27).

The results of this work must be considered in the context of some limitations. First, only a small number of cases were evaluated due to patient refusals and lack of follow-up. Our relatively short follow-up time and few cases with progression were compatible with the literature, but made it impossible to carry out more detailed statistical analyses. We used one single radiologist evaluation to standardize the ROI measurements between pre and post treatment exams, thus it was not possible to assess interobserver agreement in this study. Despite these limitations, this study demonstrates that DW-MRI has the potential to be used as an early indicator of therapeutic response in patients with choroidal melanoma treated with brachytherapy. The development of non-invasive methods that allow early assessment of response in these cases can have a direct impact on current clinical practice.

In conclusion, DW-MRI is a promising method for monitoring patients with choroidal melanoma; reduction

#### REFERENCES

- 1. Kaliki S, Shields CL. Uveal melanoma: Relatively rare but deadly cancer. *Eye.* (2017) 31:241–57. doi: 10.1038/eye.2016.275
- Pereira PR, Odashiro AN, Lim L-A, Miyamoto C, Blanco PL, Odashiro M, et al. Current and emerging treatment options for uveal melanoma. *Clin Ophthalmol.* (2013) 7:1669–82. doi: 10.2147/OPTH.S28863
- Straatsma B, Diener-West M, Caldwell R, Engstrom R. Mortality after deferral of treatment or no treatment for choroidal melanoma. *Indian J Ophthalmol.* (2018) 66:1395. doi: 10.4103/ijo.IJO\_1499\_18
- Chojniak MM, Erwenne CM. Braquiterapia com Cobalto 60 para o tratamento do melanoma da úvea: Análise dos fatores prognósticos para melhor resposta local. Arq Bras Oftalmol. (2002) 65:199–206. doi: 10.1590/S0004-27492002000200008
- Collaborative Ocular Melanoma Study Group. The COMS randomized trial of iodine 125 brachytherapy for choroidal melanoma. *Arch Ophthalmol.* (2006) 124:1684. doi: 10.1001/archopht.124.12.1684
- Pellizzon ACA, Salvajoli JV, Novaes PE, Fogaroli R, Ferrigno R, Maia MAC, et al. Single institutional retrospective analysis: treatment of choroidal melanomas with cobalt-60 brachytherapy. *Arq Bras Oftalmol.* (2004) 67:451– 4. doi: 10.1590/S0004-27492004000300015
- Simpson ER, Gallie B, Laperrierre N, Beiki-Ardakani A, Kivelä T, Raivio V, et al. The American Brachytherapy Society consensus guidelines for plaque brachytherapy of uveal melanoma and retinoblastoma. *Brachytherapy.* (2014) 13:1–14. doi: 10.1016/j.brachy.2013.11.008
- 8. Diener-West M, Earle JD, Fine SL, Hawkins BS, Moy CS, Reynolds SM, et al. The COMS randomized trial of iodine 125 brachytherapy for choroidal

in the mean ADC values between pre-treatment MRI and the first post-treatment MRI may be related to the lack of response to brachytherapy and increased risk of disease progression. Further studies with larger samples are recommended to confirm these findings.

#### DATA AVAILABILITY STATEMENT

The datasets generated for this study are available on request to the corresponding author.

## **ETHICS STATEMENT**

The studies involving human participants were reviewed and approved by Fundação Antônio Prudente-A.C.Camargo Cancer Center. The patients/participants provided their written informed consent to participate in this study.

## **AUTHOR CONTRIBUTIONS**

FB, AB, MC, and RC gave substantial contributions to the conception or design of the work. JS performed data acquisition. FB and AB analyzed the data and drafted the manuscript. All authors revised it critically and provides approval for publication of the content.

## FUNDING

This study was supported by São Paulo Research Foundation (FAPESP)—Grant #2016/05967-5.

melanoma, III: initial mortality findings. COMS Report No. 18. Arch Ophthalmol. (2001) 119:969–82. doi: 10.1001/archopht.119.7.969

- Ghassemi F, Sheibani S, Arjmand M, Poorbaygi H, Kouhestani E, Sabour S, et al. Comparison of iodide-125 and ruthenium-106 brachytherapy in the treatment of choroidal melanomas. *Clin Ophthalmol.* (2020) 14:339– 46. doi: 10.2147/OPTH.S235265
- Damato B, Eleuteri A, Taktak AFG, Coupland SE. Estimating prognosis for survival after treatment of choroidal melanoma. *Prog Retin Eye Res.* (2011) 30:285–95. doi: 10.1016/j.preteyeres.2011.05.003
- Papayiannis V, Tsaousis KT, Kouskouras CA, Haritanti A, Diakonis VF, Tsinopoulos IT. Investigation into the quantitative and qualitative characteristics of choroidal melanoma through magnetic resonance imaging and B-scan ultrasound. *Clin Ophthalmol.* (2017) 11:1557–64. doi: 10.2147/OPTH.S130009
- Jampol LM, Moy CS, Murray TG, Reynolds SM, Albert DM, Schachat AP, et al. The COMS randomized trial of iodine 125 brachytherapy for choroidal melanoma: IV. Local treatment failure and enucleation in the first 5 years after brachytherapy. COMS Report No. 19. *Ophthalmology*. (2020) 127:S148– S57. doi: 10.1016/j.ophtha.2020.01.032
- Gallie BL, Simpson ER, Saakyan S, Amiryan A, Valskiy V, Finger PT, et al. Local recurrence significantly increases the risk of metastatic uveal melanoma. *Ophthalmology.* (2016) 123:86–91. doi: 10.1016/j.ophtha.2015. 09.014
- Boudinet M, Berges O, Le Huerou JY, Lumbroso-Le Rouic L, Desjardins L, Laugier P. Quantitative echography in the follow-up of patients treated with proton-beam irradiation for primary choroidal melanomas. *Ultrasound Med Biol.* (2007) 33:1046–56. doi: 10.1016/j.ultrasmedbio.2007.02.006

- Mosci C, Lanza FB, Mosci S, Barla A. Quantitative echography in primary uveal melanoma treated by proton beam therapy. *Can J Ophthalmol.* (2014) 49:60–5. doi: 10.1016/j.jcjo.2013.09.007
- Tailor TD, Gupta D, Dalley RW, Keene D, Anzai Y. Orbital neoplasms in adults: clinical, radiologic, and pathologic review. *RadioGraphics*. (2013) 33:1739–58. doi: 10.1148/rg.336135502
- Roshdy N, Shahin M, Kishk H, Ghanem AA, El-Khouly S, Mousa A, et al. MRI in diagnosis of orbital masses. *Curr Eye Res.* (2010) 35:986– 91. doi: 10.3109/02713683.2010.506966
- Malhotra A, Minja FJ, Crum A, Burrowes D. Ocular anatomy and cross-sectional imaging of the eye. *Semin Ultrasound*. (2011) 32:2– 13. doi: 10.1053/j.sult.2010.10.009
- Friedrich KM, Matzek W, Gentzsch S, Sulzbacher I, Czerny C, Herneth AM. Diffusion-weighted magnetic resonance imaging of head and neck squamous cell carcinomas. *Eur J Radiol.* (2008) 68:493–8. doi: 10.1016/j.ejrad.2007.10.011
- 20. Chawla S, Kim S, Wang S, Poptani H. Diffusion-weighted imaging in head and neck cancers. *Future Oncol.* (2009) 5:959–75. doi: 10.2217/fon.09.77
- Queiroz MA, Hüllner M, Kuhn F, Huber G, Meerwein C, Kollias S, et al. Use of diffusion-weighted imaging (DWI) in PET/MRI for head and neck cancer evaluation. *Eur J Nucl Med Mol Imaging.* (2014) 41:2212– 21. doi: 10.1007/s00259-014-2867-7
- 22. Sepahdari AR, Kapur R, Aakalu VK, Villablanca JP, Mafee MF. Diffusionweighted imaging of malignant ocular masses: Initial results and directions for further study. *Am J Neuroradiol.* (2012) 33:314–9. doi: 10.3174/ajnr.A2747
- Semnic R, Kozic D, Petrovic K, Vanhoenacker FM. Diffusion restriction of posterior uveal melanoma on MR imaging. *JBR-BTR*. (2014) 97:312. doi: 10.5334/jbr-btr.1338
- Erb-Eigner K, Willerding G, Taupitz M, Hamm B, Asbach P. Diffusionweighted imaging of ocular melanoma. *Invest Radiol.* (2013) 48:702– 7. doi: 10.1097/RLI.0b013e31828eea67
- 25. Foti PV, Farina R, Coronella M, Palmucci S, Montana A, Sigona A, et al. Diffusion-weighted magnetic resonance imaging for predicting and detecting the response of ocular melanoma to proton beam therapy: initial results. *Radiol Med.* (2015) 120:526–35. doi: 10.1007/s11547-014-0488-7
- Russo A, Mariotti C, Longo A, Foti PV, Avitabile T, Uva MG, et al. Diffusion-weighted magnetic resonance imaging and ultrasound evaluation of choroidal melanomas after proton-beam therapy. *Radiol Med.* (2015) 120:634–40. doi: 10.1007/s11547-015-0509-1
- Foti PV, Longo A, Reibaldi M, Russo A, Privitera G, Spatola C, et al. Uveal melanoma: quantitative evaluation of diffusion-weighted MR imaging in the response assessment after proton-beam therapy, long-term follow-up. *Radiol Medica*. (2017) 122:131–9. doi: 10.1007/s11547-016-0697-3
- Deparis SW, Taktak A, Eleuteri A, Enanoria W, Heimann H, Coupland SE, et al. External validation of the liverpool uveal melanoma prognosticator online. *Investig Ophthalmol Vis Sci.* (2016) 57:6116–22. doi: 10.1167/iovs.16-19654
- Walter SD, Chao DL, Feuer W, Schiffman J, Char DH, Harbour JW. Prognostic implications of tumor diameter in association with gene expression profile for uveal melanoma. *JAMA Ophthalmol.* (2016) 134:734– 40. doi: 10.1001/jamaophthalmol.2016.0913
- Abbott DW, Simons K, Giorgadze T. Choroidal melanoma diagnosed by aspiration cytology: A case report with cyto-histologic correlation and review of the literature. *Ann Diagn Pathol.* (2019) 42:39–41. doi: 10.1016/j.anndiagpath.2019.06.010
- 31. Matet A, Aït Raïs K, Malaise D, Angi M, Dendale R, Tick S, et al. Comparative cytogenetic abnormalities in paired choroidal melanoma samples obtained before and after proton beam irradiation by transscleral fine-needle aspiration biopsy and endoresection. *Cancers (Basel).* (2019) 11:1173. doi: 10.3390/cancers11081173
- Snyder LL, Daniels AB. Surgical technique, indications, and outcomes of BIOM-assisted transvitreal biopsy for uveal melanoma. *Retina*. (2019) 1. doi: 10.1097/IAE.000000000002677. [Epub ahead of print].

- Angi M, Kalirai H, Taktak A, Hussain R, Groenewald C, Damato BE, et al. Prognostic biopsy of choroidal melanoma: An optimised surgical and laboratory approach. Br J Ophthalmol. (2017) 101:1143– 6. doi: 10.1136/bjophthalmol-2017-310361
- Finn AP, Materin MA, Mruthyunjaya P. Choroidal tumor biopsy: a review of the current state and a glance into future techniques. *Retina*. (2018) 38:S79–S87. doi: 10.1097/IAE.000000000001997
- Mashayekhi A, Shields CL, Eagle RC, Shields JA. Vitreous and preretinal seeding after transvitreal fine needle aspiration biopsy of choroidal melanoma. *Retin Cases Brief Rep.* (2019) 1. doi: 10.1097/ICB.000000000000005. [Epub ahead of print].
- 36. Shields CL, Sioufi K, Srinivasan A, Di Nicola M, Masoomian B, Barna LE, et al. Visual outcome and millimeter incremental risk of metastasis in 1780 patients with small choroidal melanoma managed by plaque radiotherapy. *JAMA Ophthalmol.* (2018) 136:1325. doi: 10.1001/jamaophthalmol.2018.3881
- Wei W, Jia G, von Tengg-Kobligk H, Heverhagen JT, Abdel-Rahman M, Wei L, et al. Dynamic contrast-enhanced magnetic resonance imaging of ocular melanoma as a tool to predict metastatic potential. *J Comput Assist Tomogr.* (2017) 41:823–7. doi: 10.1097/RCT.00000000000598
- Damento GM, Koeller KK, Salomão DR, Pulido JS. T2 fluid-attenuated inversion recovery imaging of uveal melanomas and other ocular pathology. *Ocul Oncol Pathol.* (2016) 2:251–61. doi: 10.1159/000447265
- Beenakker J-WM, Ferreira TA, Soemarwoto KP, Genders SW, Teeuwisse WM, Webb AG, et al. Clinical evaluation of ultra-high-field MRI for threedimensional visualisation of tumour size in uveal melanoma patients, with direct relevance to treatment planning. *Magn Reson Mater Physics, Biol Med.* (2016) 29:571–7. doi: 10.1007/s10334-016-0529-4
- Ioannidi L, Seliniotakis K, Bontzos G, Sourvinos G, Haniotis V, Tsiapa I, et al. Surface-Coil MRI for small peripheral choroidal melanoma: imaging in a rabbit eye model. *Ocul Oncol Pathol.* (2018) 4:364–9. doi: 10.1159/000 486789
- 41. Lindner T, Langner S, Falke K, Walter U, Krüger PC, Pohlmann A, et al. Anatomic and pathological characterization of choroidal melanoma using multimodal imaging: What is practical, what is needed? *Melanoma Res.* (2014) 25:252–8. doi: 10.1097/CMR.000000000 000156
- Kamrava M, Sepahdari AR, Leu K, Wang PC, Roberts K, Demanes DJ, et al. Quantitative multiparametric MRI in uveal melanoma: increased tumor permeability may predict monosomy 3. *Neuroradiology*. (2015) 57:833– 40. doi: 10.1007/s00234-015-1546-0
- Taouli B, Beer AJ, Chenevert T, Collins D, Lehman C, Matos C, et al. Diffusion-weighted imaging outside the brain: Consensus statement from an ISMRM-sponsored workshop. J Magn Reson Imaging. (2016) 44:521– 40. doi: 10.1002/jmri.25196
- Leibfarth S, Winter RM, Lyng H, Zips D, Thorwarth D. Potentials and challenges of diffusion-weighted magnetic resonance imaging in radiotherapy. *Clin Transl Radiat Oncol.* (2018) 13:29–37. doi: 10.1016/j.ctro.2018. 09.002
- Tsien C, Cao Y, Chenevert T. Clinical applications for diffusion magnetic resonance imaging in radiotherapy. *Semin Radiat Oncol.* (2014) 24:218– 26. doi: 10.1016/j.semradonc.2014.02.004

**Conflict of Interest:** The authors declare that the research was conducted in the absence of any commercial or financial relationships that could be construed as a potential conflict of interest.

Copyright © 2020 Bitencourt, Bitencourt, Chojniak, Souza, Castro, Pellizzon and Chojniak. This is an open-access article distributed under the terms of the Creative Commons Attribution License (CC BY). The use, distribution or reproduction in other forums is permitted, provided the original author(s) and the copyright owner(s) are credited and that the original publication in this journal is cited, in accordance with accepted academic practice. No use, distribution or reproduction is permitted which does not comply with these terms.