Check for updates

OPEN ACCESS

EDITED BY Massimo Fantini, Precision Biologics, Inc., United States

REVIEWED BY

Eleonora Piccirilli, Policlinico Tor Vergata, Italy Keith Skubitz, University of Minnesota, United States Taiqiang Yan, Peking University People's Hospital, China

*CORRESPONDENCE Silvia Stacchiotti silvia.stacchiotti@istitutotumori.mi.it

SPECIALTY SECTION This article was submitted to Cancer Molecular Targets and Therapeutics, a section of the journal Frontiers in Oncology

RECEIVED 25 May 2022 ACCEPTED 27 June 2022 PUBLISHED 19 July 2022

CITATION

Nasca V, Frezza AM, Morosi C, Buonomenna C, Parafioriti A, Zappalà G, Bini F, Casali PG, Loppini M and Stacchiotti S (2022) Rechallenge of denosumab in advanced giant cell tumor of the bone after atypical femur fracture: A case report and review of literature. *Front. Oncol.* 12:953149.

doi: 10.3389/fonc.2022.953149

COPYRIGHT

© 2022 Nasca, Frezza, Morosi, Buonomenna, Parafioriti, Zappalà, Bini, Casali, Loppini and Stacchiotti, This is an open-access article distributed under the terms of the Creative Commons Attribution License (CC BY). The use, distribution or reproduction in other forums is permitted, provided the original author(s) and the copyright owner(s) are credited and that the original publication in this journal is cited, in accordance with accepted academic practice. No use, distribution or reproduction is permitted which does not comply with these terms.

Rechallenge of denosumab in advanced giant cell tumor of the bone after atypical femur fracture: A case report and review of literature

Vincenzo Nasca¹, Anna Maria Frezza¹, Carlo Morosi², Ciriaco Buonomenna², Antonina Parafioriti³, Giorgio Zappalà⁴, Federica Bini⁵, Paolo Giovanni Casali^{1,6}, Mattia Loppini^{7,8} and Silvia Stacchiotti^{1*}

¹Department of Medical Oncology, Fondazione Instituti Ricovero e Cura a Carattere Scientifico (IRCCS) Istituto Nazionale dei Tumori, Milano, Italy, ²Department of Radiology, Fondazione Instituti Ricovero e Cura a Carattere Scientifico (IRCCS) Istituto Nazionale dei Tumori, Milano, Italy, ³Department of Pathology, Aziende Socio Sanitarie Territoriali (ASST) Pini – Centri Traumatologici Ortopedici (CTO), Milano, Italy, ⁴Department of Orthopaedic Surgery, Ospedale Papa Giovanni XXIII, Bergamo, Italy, ⁵Department of Medical Oncology, Ospedale Papa Giovanni XXIII, Bergamo, Italy, ⁶Department of Oncology and Hemato-oncology, University of Milan, Milano, Italy, ⁷Department of Biomedical Sciences, Humanitas University, Milano, Italy, ⁸Department of Orthopaedic Surgery, Instituti Ricovero e Cura a Carattere Scientifico (IRCCS) Humanitas Research Hospital, Milano, Italy

Giant cell tumor of the bone (GCTB) is a locally aggressive neoplasm where surgery is often curative. However, it can rarely give rise to distant metastases. Currently, the only available active therapeutic option for unresectable GCTB is denosumab, an anti-RANKL monoclonal antibody that dampens the aggressive osteolysis typically seen in this disease. For advanced/metastatic GCTB, denosumab should be continued lifelong, and although it is usually well tolerated, important questions may arise about the long-term safety of this drug. In fact, uncommon but severe toxicities can occur and eventually lead to denosumab discontinuation, such as atypical fracture of the femur (AFF). The optimal management of treatment-related AFF is a matter of debate, and to date, it is unknown whether reintroduction of denosumab at disease progression is a clinically feasible option, as no reports have been provided so far. Hereinafter, we present a case of a patient with metastatic GCTB who suffered from AFF after several years of denosumab; we describe the clinical features, orthopedic treatment, and oncological outcomes, finally providing the first evidence that denosumab rechallenge after AFF occurrence may be a safe and viable option at GCTB progression.

KEYWORDS

denosumab, giant cell tumor of bone, sarcoma, atypical femur fracture, bone tumor

Introduction

Giant cell tumor of the bone (GTCB) is a rare mesenchymal neoplasm, accounting for <5% of tumors directly arising from the bone. It typically affects the long bones, but may also arise from the axial skeleton, in particular from the sacrum or vertebrae (1). GTCB is regarded as a "rarely metastasizing" entity, according to the WHO classification, usually presenting with locally aggressive features, behaving as a mass progressively enlarging and destroying the bone and invading surrounding structures (2, 3). Distant metastases, mainly pulmonary, are reported in <5% of all GCTB cases. Histologically, GCTB consists of three different cellular populations: receptor activator of nuclear factor-kappa beta ligand (RANKL)expressing ovoid stromal cells, which are the true neoplastic cells that actively recruit the other two populations into the tumor microenvironment, and osteoclastic multinucleated giant cells expressing RANKL and RANK-expressing myeloid mononuclear cells. The osteoclast-like giant cells are responsible for the typical aggressive osteolysis seen in this disease. This is accomplished via the RANK-RANKL axis, a process that physiologically serves in bone remodeling and osteoclastic differentiation and activity, and which is upregulated in GCTB, ultimately inducing bone resorption (4-8).

For a localized, resectable disease, surgery is the standard treatment, with different possible approaches (intralesional curettage with or without adjuvant therapy and en bloc excision) depending on tumor primary site, size, and involvement of surrounding soft tissues, which is the most relevant risk factor for local recurrence (1, 2). Of note, compared to local curettage, en bloc resection yields a lower recurrence rate, which nonetheless remains significant (up to 15%) (9–13).

For many years, patients with locally advanced, unresectable, or metastatic GCTB had limited, unsatisfactory treatment options, until the availability of denosumab, a fully humanized monoclonal antibody (mAb) that binds to and inhibits RANKL, therefore blocking the RANK-RANKL axis, halting the formation of osteoclastic giant cells, and finally dampening the osteolytic process (14-16). The introduction of denosumab revolutionized the therapeutic landscape of GCTB. Denosumab's safety and efficacy in this setting were demonstrated in an international phase II trial and confirmed in the real-world setting, obtaining durable, objective responses in the vast majority of patients (17-19). It currently represents the standard treatment for metastatic or technically unresectable disease, with a well-known, generally acceptable short-term toxicity profile, with grade 3 adverse events occurring in approximately 20% patients and rarely reported serious adverse events. Much less is known about denosumab's longterm toxicity profile and safety, which is relevant in this setting where denosumab treatment might be required lifelong (13, 16, 20). Uncommon but serious complications from denosumab treatment are osteonecrosis of the jaw (ONJ) and atypical femur fracture (AFF). AFF's incidence reported in trials is low (approximately 1%), but, as it usually occurs after multiple years of treatment and data with patients on long-lasting therapy is limited, its true incidence may be underestimated (17, 18).

When AFF occurs, current guidelines recommend prompt discontinuation of denosumab and appropriate orthopedic treatment (21, 22). Currently, no data are available on the feasibility of denosumab rechallenge after AFF resolution in patients with GCTB progression.

We herein reported the case of a patient suffering from a metastatic GCTB and developing AFF after several years of denosumab treatment. We described the clinical presentation, the orthopedic approach, and oncological outcomes, showing how denosumab could be safely restarted at the time of disease progression.

Case presentation

An otherwise healthy 20-year-old woman was diagnosed with GCTB in February 2009, after an accidental fall while skiing. X-Ray examination showed an osteolytic area in the proximal tibia. The lesion was resected via curettage, and histological examination was positive for GCTB. Subsequent systemic staging highlighted a 5-cm large sacral primary (Figure 1, left panel), multiple bone (D9-11, L3, L5, right hemi-sacrum, and right femur) metastases and one single pulmonary metastasis in the superior lobe of the left lung. Diagnosis of GCTB was histologically confirmed on the sacral lesion. Family history was negative for cancer, and patient had no comorbidities at the time of the event. The patient was symptomatic for diffuse back and buttock pain, invalidating her normal daily activities and gradually determining an impairment in walking, which finally constrained her to the use of a wheelchair. Given the diagnosis and the disease extent, in November 2009, she was started with denosumab (120 mg subcutaneously, once per month, following the loading dose of 120 mg day 1-8-15), obtaining a reduction in tumor size and resolution of all GCTB-related symptoms (Figure 1, right panel). The disease response and clinical benefit were maintained for over 10 years. After 132 months of treatment (November 2019, at the age of 30), the drug was interrupted due to a fracture of the left femur diaphysis, after a minor trauma (low-energy fall while walking). The fracture carried the typical clinical and radiological features of a complete displaced AFF (Figure 2, left panel), which was related to denosumab. The patient was treated with open reduction and intramedullary nailing, along with calcium and vitamin D daily supplements, to

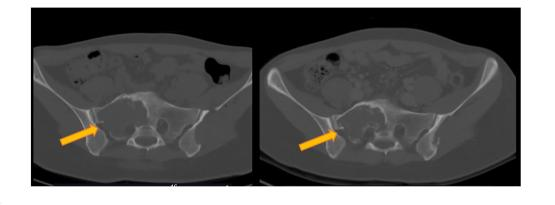

FIGURE 1

Response of target lesion (located in the sacrum) to denosumab in a metastatic giant cell tumor of the bone (GCTB). Left panel's image is a CT scan showing a sacral lesion at baseline, and, on the right panel, a CT scan after 3 months of denosumab treatment showing a reduction in tumor size (partial response according to RECIST 1.1).

accelerate fracture healing (Figure 2, right panel). However, bony callus fully consolidated only 13 months after the nailing. GCTB remained stable for 14 months after denosumab discontinuation, when a new CT scan showed progressive disease by RECIST, marked by the appearance of two new lesions in the right iliac wing and in L5 soma (Figure 3, left panel). After multidisciplinary evaluation and orthopedic assessment, denosumab was restarted at the previous dosage (120 mg per month, subcutaneously). At the first re-assessment, 3 months later, a new tumor stabilization was documented and confirmed at 1 year, with no evidence of AFF relapse or additional serious adverse events reported (Figure 3, right panel).

Discussion and literature review

We reported on a patient presenting with a highly symptomatic, metastatic GCTB, treated with denosumab, and achieving a disease response and clinical benefit maintained for several years, who eventually developed a denosumab-related AFF, a rare but serious adverse event associated with long-term treatment with denosumab. Denosumab was interrupted, and the fracture could be surgically managed and cured, although with a significantly prolonged healing time. As disease progression occurred after 14 months from denosumab discontinuation, the treatment was restarted, achieving a new response and with no further treatment-related toxicity after 1

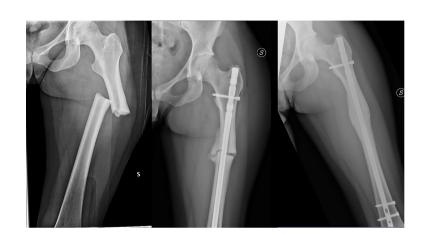

FIGURE 2

Plain X-ray showing complete, displaced femoral diaphyseal fracture (left panel), reported as an atypical femur fracture (AFF). Patient was treated with open reduction and intramedullary nailing, but bone healing was delayed (plain X-ray after 5 months from surgery, central image). Bony callus eventually fully consolidated after 13 months (right panel).

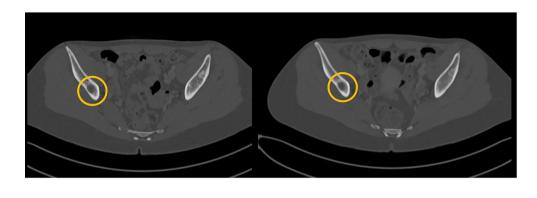

FIGURE 3

After 14 months from denosumab discontinuation due to AFF, progressive disease was documented (new lesions in right iliac wing and L5 soma, left panel) and denosumab restarted. On the right panel, a CT scan obtained 3 months later shows stabilization of disease (stable disease according to RECIST 1.1).

year. To our knowledge, this is the first report suggesting that denosumab rechallenge after AFF resolution is a feasible option in patients with advanced, progressive GCTB.

Treatment of advanced GCTB relies on denosumab, which drastically improved prognosis and quality of life in these patients (17, 18). The safety and efficacy of this drug were first reported by a multicenter phase 2 study (NCT00680992) and subsequently confirmed (17, 18). These studies showed longlasting disease control and prolonged clinical benefit in unresectable patients. However, the long-term major side effects and how to handle major toxicity are not well described. On the other side, there is no consensus about denosumab discontinuation in advanced/metastatic GCTB. There is evidence showing that at least nearly one-half of patients do experience disease progression when the drug is discontinued, after a median of <1 year (17, 20). On the other hand, there are only anecdotal reports of effective denosumab rechallenge at GCTB recurrence/progression so that more data are needed (13). As long-term treatment with denosumab may be associated with serious adverse events, like osteonecrosis of the jaw (ONJ) and AFF, they need to be promptly recognized by physicians (17). In addition, to our knowledge, there are no data about denosumab rechallenge after AFF, while there are recent data in the literature supporting it after ONJ development (23).

AFF is a term given to low-energy fractures along the diaphysis of the femur, from distal to lesser trochanter to proximal to the supracondylar flare, occurring in patients undertaking antiresorptive drugs (like denosumab and bisphosphonates) (22). Minimal traumas, like a fall from a standing height, may be sufficient to provoke them. It is estimated that AFF occurs in 3–50 cases per 100,000 personyears in patients undergoing antiresorptive therapy, but its true incidence remains elusive, and it appears to increase for long-term use (more than 5 years) (24). Incidence of AFF in patients receiving denosumab appears to be similar to the one observed

for other antiresorptive drugs. A phase III randomized FREEDOM trial evaluated 2,626 women treated with denosumab for osteoporosis over a 10-year time span, finding a very favorable risk-benefit profile and an AFFs' incidence, which was almost negligible. One should recall that dosage in this setting (60 mg every 6 months) is very different than with GCTB treatment (120 mg/month) (25). Dosing schedules similar to GCTB are instead adopted for metastatic cancer patients: in this setting, reported AFF incidence is extremely low (3-50 cases per 100,000 persons per year), but if denosumab therapy is protracted over several years, the risk may be substantially higher (100 per 100,000 persons per year) (21, 25). Accordingly, a recent systematic review by Takahashi et al. found that incidence rate in patients undertaking denosumab therapy due to oncological reasons (therefore, at 120 mg monthly) is approximately 2% (26). In addition, there are compelling data on the association between AFFs and glucocorticoids (22, 27-31). Other risk factors appear to be Asian ethnicity, obesity, and vitamin D deficiency, which were lacking in the case reported herein, but genetic factors could play a role as well (24, 32). Exaggerated suppression of bone turnover by denosumab is the likely cause of fracture formation (26). AFF can be classified as complete if it extends through both cortices, as in our case, or, alternatively, incomplete, when involving lateral cortex only. From a clinical point of view, it is often bilateral, typically preceded by prodromal symptoms such as dull pain in the groin or thigh area and may be associated with delayed fracture healing (a phenomenon termed "delayed union"). AFFs are also characterized by peculiar radiographic signs, such as periosteal callus formation (referred as "beaking" or "flaring"), transverse or short oblique fracture line, and, usually, lack of comminution (22). Early diagnosis can be made with single-energy X-ray absorptiometry (SXA, different from the better-known dual-energy X-ray absorptiometry, or DXA) scan technology, as it could better detect "beaking" sign

and early signs of impending fracture and may be periodically offered to patients requiring long-term antiresorptive therapy (33, 34).

Preventive strategy may consist of drug holidays, as AFF risk substantially decreases after antiresorptive drug cessation; although this approach could be an option in the osteoporotic setting, it may not be a solution for patients with GCTB following disease progression. Upon AFF identification, current clinical practice guidelines generally recommend denosumab discontinuation. Internal fixation with intramedullary nailing is the treatment usually adopted for complete AFF management, along with adequate calcium and vitamin D supplementation. In our case, a complete AFF occurred, so that we adopted the forementioned approach. On the other hand, the best management for incomplete AFF is still unclear. The non-operative treatment consists of partial weight bearing, discontinuation of the bisphosphonates, and prescription of supplements (calcium and vitamin D). However, Koh et al. previously reported that the non-operative treatment fails in nearly half of the cases requiring further surgery (35). By contrast, Wang et al. reported that prophylactic surgery results in 97% rate of healing and very few complications (36). The prophylactic surgery is aimed to alleviate pain and to prevent the secondary displacement and/or complications associated with a complete fracture, including delayed union, non-union and implant failure. For these reasons, prophylactic surgery for an incomplete fracture may be justified in selected patients, such as patients with bilateral disease, persistent pain, and/or a previous fracture on the opposite side (36). In this respect, Jiang et al. performed a cost-effective analysis to investigate the role of contralateral prophylactic femur fracture fixation after a bisphosphonate-associated AFF (37). The model suggested that the procedure is cost effective in patients between 60 and 89 years of age with more than one risk factor, such as Asian ethnicity, prodromal pain, varus proximal femur geometry, femoral bowing, or radiographic changes such as periosteal beaking and a transverse radiolucent line. Bony callus formation and healing will likely be slower, and there is weak evidence supporting the prescription of teriparatide (a PTH-recombinant agent promoting bone formation) to accelerate this process, such that its routine employment is controversial (22, 38, 39). Of note, studies indicate that possible rebound vertebral fractures may occur as a result of denosumab discontinuation. European Society for Medical Oncology (ESMO) clinical practice guidelines recommend extreme caution when considering discontinuation of denosumab in metastatic cancer patients (21).

Currently, there are limited data on denosumab rechallenge at disease progression in advanced GCTB, since in common practice, denosumab is mainly administered for clinical conditions such as osteoporosis and metastatic solid tumors in which it is not a lifesaving agent, as it is for advanced GCTB. One may well be hesitant with denosumab rechallenge, and, in addition to that, common sense might suggest that denosumab may slow bone healing. Although this may be partially true, it was reported that this mAb is also associated with increased deposition of woven and mature bone (19). In addition, it represents the only potentially active systemic treatment for GCTB. Our group already reported on a case series where denosumab was safely re-introduced after osteonecrosis of the jaw, achieving good disease control, but we could not find reports on denosumab rechallenge after AFF (23). In the case presented herein, as disease progression was documented 14 months from its discontinuation due to AFF, in consideration of the sustained benefit from denosumab before the complication occurred, and because bone healing was complete, we re-introduced denosumab with a new disease stabilization still enduring after 1 year.

As a serious adverse event requiring treatment interruption, it would be worth understanding whether different dosing schedules may reduce the risk for AFFs, whose risk increases over time. Current clinical practice guidelines for GCTB recommend three 120-mg subcutaneous injections during the first cycle (at days 1, 8, and 15), followed by 120-mg injections once monthly. In the lack of prospective data, for unresectable and especially metastatic GCTB, current guidelines suggest that the treatment needs to be continued until evidence of disease progression or toxicity. The balance between maintaining a prolonged disease control and the risks of adverse events due to a chronic treatment is a major unsolved question that brings the attention towards "drug holidays," as it was explored for other settings to prevent ONJ or AFF. In GCTB, this would need to be answered prospectively, as denosumab is the only agent with proven antitumor activity in the disease, and it is not known if treatment holidays could induce secondary resistance (20, 40-43). Unfortunately, a multicenter, open-label, phase II randomized trial (the "REDUCE" trial, NCT0360149) by the European Organization for Research and Treatment of Cancer (EORTC) designed to answer this question in GCTB was prematurely terminated due to poor accrual. It is therefore unlikely that the question will formally be answered soon.

In Figure 4, we propose a brief clinical algorithm for the management of denosumab-related AFF. Of course, identification of risk factors and their mitigation/elimination would be useful, and on-treatment surveillance for patients at a higher risk is warranted; to this end, if available, SXA could be regularly (once every 6-12 months) offered to patients who have been treated with denosumab for more than 5 years. If diagnosed, a complete AFF should be treated according to current clinical practice guidelines, that is, internal fixation with intramedullary nailing, and denosumab should be discontinued. Prophylactic surgery for an incomplete fracture may be considered in selected patients. If a patient is asymptomatic, this may not be justified. After recovering, which will likely be slower than normal, patients should be carefully monitored for potential disease progression, which variably occurs in almost one half of cases. If there is evidence of GCTB progression, providing the complete resolution of the fracture, we believe that denosumab rechallenge might be a reasonable and safe choice, to be individualized and shared with the patient, balancing the possibility of an AFF recurrence with the

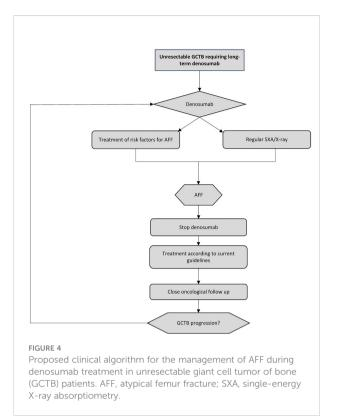

need for disease control. Accordingly, strict monitoring for any signs and symptoms indicative of AFF relapse should be undertaken, as the risk may be higher in patients who have already experienced an AFF (25, 44). In case of AFF reoccurrence, the same pathway could be followed, even though no such cases have been reported so far.

In conclusion, AFF can occur in patients on denosumab for long. Our case recalls that it is manageable with denosumab discontinuation and local treatment, even though the healing of the fracture can take longer than expected in patients not treated with this compound. As well known, GCTB tends to progress after a while from treatment stop, but can be safely restarted, achieving new disease control. Thus, an option of denosumab rechallenge even in patients who experienced ONJ or AFF may be clinically attractive. While our case suggests that it is feasible also in AFF, joining efforts for the creation of a global registry for GCTB would provide those real-world data about long-term outcomes and toxicity, which would be definitely needed to allow reliable standard recommendations.

References

Data availability statement

The original contributions presented in the study are included in the article/supplementary material. Further inquiries can be directed to the corresponding author.

Ethics statement

Written informed consent was obtained from the individual (s) for the publication of any potentially identifiable images or data included in this article.

Author contributions

SS and VN designed the study. AF, CM, CB, SS, and VN collected and analyzed the data. AF, ML, SS, and VN drafted the manuscript. All the authors critically reviewed the manuscript. SS, PC, and ML supervised the final work. All listed authors read and approved the final version of the manuscript.

Conflict of interest

AF, PC and SS perceived funds for institutional research and grants from Advenchen Laboratories, Amgen Dompé, AROG Pharmaceuticals, Bayer, Blueprint Medicines, Daiichi Sankyo, Deciphera, Eisai, Eli Lilly, Epizyme Inc, Glaxo, Karyopharm Pharmaceuticals, Novartis, Pfizer, PharmaMar.

The remaining authors declare that the research was conducted in the absence of any commercial or financial relationships that could be construed as a potential conflict of interest.

Publisher's note

All claims expressed in this article are solely those of the authors and do not necessarily represent those of their affiliated organizations, or those of the publisher, the editors and the reviewers. Any product that may be evaluated in this article, or claim that may be made by its manufacturer, is not guaranteed or endorsed by the publisher.

^{1.} Strauss SJ, Frezza AM, Abecassis N, Bajpai J, Bauer S , Biagini R, et al. Bone sarcomas: ESMO-EURACAN-GENTURIS-ERN PaedCan clinical practice guideline for diagnosis, treatment and follow-up☆; Ann Oncol (2021) 32 (12):1520-36. doi: 10.1016/j.annonc.2021.08.1995

^{2.} Basu Mallick A, Chawla SP. Giant cell tumor of bone: An update. *Curr Oncol Rep* (2021) 23(5):51. doi: 10.1007/s11912-021-01047-5

^{3.} Behjati S, Tarpey PS, Presneau N, Scheipl S, Pillay N, Van Loo P, et al. Distinct H3F3A and H3F3B driver mutations define chondroblastoma and giant cell tumor of bone. *Nat Genet* (2013) 45(12):1479–82. doi: 10.1038/ng.2814

^{4.} Werner M. Giant cell tumour of bone: Morphological, biological and histogenetical aspects. Int Orthop (2006) 30(6):484–9. doi: 10.1007/s00264-006-0215-7

5. Noh BJ, Park YK. Giant cell tumor of bone: Updated molecular pathogenesis and tumor biology. *Hum Pathol* (2018) 81:1-8. doi: 10.1016/j.humpath.2018.06.017

6. Cowan RW, Singh G. Giant cell tumor of bone: A basic science perspective. Bone. (2013) 52(1):238-46. doi: 10.1016/j.bone.2012.10.002

7. Roux S, Amazit L, Meduri G, Guiochon-Mantel A, Milgrom E, Mariette X. RANK (Receptor activator of nuclear factor kappa b) and RANK ligand are expressed in giant cell tumors of bone. *Am J Clin Pathol* (2002) 117(2):210–6. doi: 10.1309/BPET-F2PE-P2BD-J3P3

8. Morgan T, Atkins GJ, Trivett MK, Johnson SA, Kansara M, Schlicht SL, et al. Molecular profiling of giant cell tumor of bone and the osteoclastic localization of ligand for receptor activator of nuclear factor kappab. *Am J Pathol* (2005) 167 (1):117–28. doi: 10.1016/S0002-9440(10)62959-8

9. Arbeitsgemeinschaft Knochentumoren, Becker WT, Dohle J, Bernd L, Braun A, Cserhati M, et al. Local recurrence of giant cell tumor of bone after intralesional treatment with and without adjuvant therapy. *J Bone Joint Surg Am* (2008) 90 (5):1060–7. doi: 10.2106/JBJS.D.02771

10. Balke M, Schremper L, Gebert C, Ahrens H, Streitbuerger A, Koehler G, et al. Giant cell tumor of bone: Treatment and outcome of 214 cases. *J Cancer Res Clin Oncol* (2008) 134(9):969–78. doi: 10.1007/s00432-008-0370-x

11. Errani C, Ruggieri P, Asenzio MAN, Toscano A, Colangeli S, Rimondi E, et al. Giant cell tumor of the extremity: A review of 349 cases from a single institution. *Cancer Treat Rev* (2010) 36(1):1–7. doi: 10.1016/j.ctrv.2009.09.002

12. Algawahmed H, Turcotte R, Farrokhyar F, Ghert M. High-speed burring with and without the use of surgical adjuvants in the intralesional management of giant cell tumor of bone: A systematic review and meta-analysis. *Sarcoma.* (2010) 2010:586090. doi: 10.1155/2010/586090

13. Gaston CL, Grimer RJ, Parry M, Stacchiotti S, Dei Tos AP, Gelderblom H, et al. Current status and unanswered questions on the use of denosumab in giant cell tumor of bone. *Clin Sarcoma Res* (2016) 6(1):15. doi: 10.1186/s13569-016-0056-0

14. Thomas DM. RANKL, denosumab, and giant cell tumor of bone. *Curr Opin Oncol* (2012) 24(4):397–403. doi: 10.1097/CCO.0b013e328354c129

15. Singh AS, Chawla NS, Chawla SP. Giant-cell tumor of bone: Treatment options and role of denosumab. *Biologics*. (2015) 9:69-74. doi: 10.2147/BTT.S57359

16. Li H, Gao J, Gao Y, Lin N, Zheng M, Ye Z. Denosumab in giant cell tumor of bone: Current status and pitfalls. *Front Oncol* (2020) 10:580605. doi: 10.3389/ fonc.2020.580605

17. Chawla S, Henshaw R, Seeger L, Choy E, Blay JY, Ferrari S, et al. Safety and efficacy of denosumab for adults and skeletally mature adolescents with giant cell tumour of bone: Interim analysis of an open-label, parallel-group, phase 2 study. *Lancet Oncol* (2013) 14(9):901–8. doi: 10.1016/S1470-2045(13)70277-8

18. Rutkowski P, Gaston L, Borkowska A, Stacchiotti S, Gelderblom H, Baldi GG, et al. Denosumab treatment of inoperable or locally advanced giant cell tumor of bone - multicenter analysis outside clinical trial. *Eur J Surg Oncol* (2018) 44 (9):1384–90. doi: 10.1016/j.ejso.2018.03.020

19. Branstetter DG, Nelson SD, Manivel JC, Blay JY, Chawla S, Thomas DM, et al. Denosumab induces tumor reduction and bone formation in patients with giant-cell tumor of bone. *Clin Cancer Res* (2012) 18(16):4415–24. doi: 10.1158/1078-0432.CCR-12-0578

20. Palmerini E, Chawla NS, Ferrari S, Sudan M, Picci P, Marchesi E, et al. Denosumab in Advanced/Unresectable giant-cell tumour of bone (GCTB): For how long? *Eur J Cancer* (2017) 76:118–24. doi: 10.1016/j.ejca.2017.01.028

21. Coleman R, Hadji P, Body JJ, Santini D, Chow E, Terpos E, et al. Bone health in cancer: ESMO clinical practice guidelines. *Ann Oncol* (2020) 31(12):1650–63. doi: 10.1016/j.annonc.2020.07.019

22. Shane E, Burr D, Abrahamsen B, Adler RA, Brown TD, Cheung AM, et al. Atypical subtrochanteric and diaphyseal femoral fractures: Second report of a task force of the American society for bone and mineral research. *J Bone Miner Res* (2014) 29(1):1–23. doi: 10.1002/jbmr.1998

23. Raimondi A, Simeone N, Guzzo M, Maniezzo M, Collini P, Morosi C, et al. Rechallenge of denosumab in jaw osteonecrosis of patients with unresectable giant cell tumour of bone: A case series analysis and literature review. *ESMO Open* (2020) 5(4):e000663. doi: 10.1136/esmoopen-2019-000663

24. Starr J, Tay YKD, Shane E. Current understanding of epidemiology, pathophysiology, and management of atypical femur fractures. *Curr Osteoporos Rep* (2018) 16(4):519–29. doi: 10.1007/s11914-018-0464-6

25. Bone HG, Wagman RB, Brandi ML, Brown JP, Chapurlat R, Cummings SR, et al. 10 years of denosumab treatment in postmenopausal women with

osteoporosis: Results from the phase 3 randomised FREEDOM trial and openlabel extension. *Lancet Diabetes Endocrinol* (2017) 5(7):513-23. doi: 10.1016/ S2213-8587(17)30138-9

26. Takahashi M, Ozaki Y, Kizawa R, Masuda J, Sakamaki K, Kinowaki K, et al. Atypical femoral fracture in patients with bone metastasis receiving denosumab therapy: A retrospective study and systematic review. *BMC Canc* (2019) 19(1):980. doi: 10.1186/s12885-019-6236-6

27. Girgis CM, Sher D, Seibel MJ. Atypical femoral fractures and bisphosphonate use. N Engl J Med (2010) 362(19):1848-9. doi: 10.1056/NEJMc0910389

28. Feldstein AC, Black D, Perrin N, Rosales AG, Friess D, Boardman D, et al. Incidence and demography of femur fractures with and without atypical features. J Bone Miner Res (2012) 27(5):977–86. doi: 10.1002/jbmr.1550

29. Meier RPH, Perneger TV, Stern R, Rizzoli R, Peter RE. Increasing occurrence of atypical femoral fractures associated with bisphosphonate use. *Arch Intern Med* (2012) 172(12):930–6. doi: 10.1001/archinternmed.2012.1796

30. Thompson RN, Phillips JRA, McCauley SHJ, Elliott JRM, Moran CG. Atypical femoral fractures and bisphosphonate treatment: Experience in two Large united kingdom teaching hospitals. *J Bone Joint Surg Br* (2012) 94(3):385–90. doi: 10.1302/0301-620X.94B3.27999

31. Dell RM, Adams AL, Greene DF, Funahashi TT, Silverman SL, Eisemon EO, et al. Incidence of atypical nontraumatic diaphyseal fractures of the femur. *J Bone Miner Res* (2012) 27(12):2544–50. doi: 10.1002/jbmr.1719

32. Roca-Ayats N, Balcells S, Garcia-Giralt N, Falcó-Mascaró M, Martínez-Gil N, Abril JF, et al. GGPS1 mutation and atypical femoral fractures with bisphosphonates. *New Engl J Med* (2017) 376(18):1794–5. doi: 10.1056/NEJMc1612804

33. McKenna MJ, McKiernan FE, McGowan B, Silke C, Bennett K, van der Kamp S, et al. Identifying incomplete atypical femoral fractures with single-energy absorptiometry: Declining prevalence. *J Endocr Soc* (2017) 1(3):211–20. doi: 10.1210/js.2016-1118

34. Khosla S, Cauley JA, Compston J, Kiel DP, Rosen C, Saag KG, et al. Addressing the crisis in the treatment of osteoporosis: A path forward. *J Bone Miner Res* (2017) 32(3):424–30. doi: 10.1002/jbmr.3074

35. Koh A, Guerado E, Giannoudis PV. Atypical femoral fractures related to bisphosphonate treatment: Issues and controversies related to their surgical management. *Bone Joint J* (2017) 99-B(3):295-302. doi: 10.1302/0301-620X.99B3.BJJ-2016-0276.R2

36. Wang K, Moaveni A, Dowrick A, Liew S. Alendronate-associated femoral insufficiency fractures and femoral stress reactions. *J Orthop Surg (Hong Kong)* (2011) 19(1):89–92. doi: 10.1177/230949901101900121

37. Jiang SY, Kaufman DJ, Chien BY, Longoria M, Shachter R, Bishop JA. Prophylactic fixation can be cost-effective in preventing a contralateral bisphosphonate-associated femur fracture. *Clin Orthop Relat Res* (2019) 477 (3):480–90. doi: 10.1097/CORR.0000000000545

38. Schneider PS, Wall M, Brown JP, Cheung AM, Harvey EJ, Morin SN. Atypical femur fractures: A survey of current practices in orthopedic surgery. *Osteoporos Int* (2017) 28(11):3271–6. doi: 10.1007/s00198-017-4155-4

 van de Laarschot DM, McKenna MJ, Abrahamsen B, Langdahl B, Cohen-Solal M, Guañabens N, et al. Medical management of patients after atypical femur fractures: A systematic review and recommendations from the European calcified tissue society. J Clin Endocrinol Metab (2020) 105(5):1682–99. doi: 10.1210/clinem/ dgz295

40. Anagnostis P, Paschou SA, Mintziori G, Ceausu I, Depypere H, Lambrinoudaki I, et al. Drug holidays from bisphosphonates and denosumab in postmenopausal osteoporosis: EMAS position statement. *Maturitas.* (2017) 101:23–30. doi: 10.1016/j.maturitas.2017.04.008

41. Reid IR, Billington EO. Drug therapy for osteoporosis in older adults. *Lancet* (2022) 399(10329):1080-92. doi: 10.1016/S0140-6736(21)02646-5

42. van der Heijden L, Dijkstra PDS, Blay JY, Gelderblom H. Giant cell tumour of bone in the denosumab era. *Eur J Canc* (2017) 77:75–83. doi: 10.1016/j.ejca.2017.02.021

43. Ottesen C, Schiodt M, Gotfredsen K. Efficacy of a high-dose antiresorptive drug holiday to reduce the risk of medication-related osteonecrosis of the jaw (MRONJ): A systematic review. In: *Heliyon [Internet]*, vol. 6. Cell Press (2020). Available at: https://www.cell.com/heliyon/abstract/S2405-8440(20)30640-X. Apr 1 [cited 2022 Jun 24].

44. Drampalos E, Skarpas G, Barbounakis N, Michos I. Atypical femoral fractures bilaterally in a patient receiving denosumab. *Acta Orthop* (2014) 85 (1):3–5. doi: 10.3109/17453674.2013.854668