



OPEN ACCESS

APPROVED BY
Frontiers Editorial Office,
Frontiers Media SA, Switzerland

*CORRESPONDENCE

Hugen Xu
✉ 85025761@qq.com
Xiangsong Shi
✉ shijunzhaochunxi@163.com

[†]These authors share first authorship

RECEIVED 23 August 2025

ACCEPTED 25 August 2025

PUBLISHED 10 September 2025

CITATION

Wang J, Zhang F, Zhou Y, Zhang X, Xu J, Wang S, Huang C, Sun T, Xu H and Shi X (2025) Correction: Investigating biomarkers for personality alterations in temporal lobe epilepsy patients: based on peripheral inflammatory indices, electroencephalography, and neuroimaging. *Front. Psychiatry* 16:1691295. doi: 10.3389/fpsyt.2025.1691295

COPYRIGHT

© 2025 Wang, Zhang, Zhou, Zhang, Xu, Wang, Huang, Sun, Xu and Shi. This is an open-access article distributed under the terms of the [Creative Commons Attribution License \(CC BY\)](#). The use, distribution or reproduction in other forums is permitted, provided the original author(s) and the copyright owner(s) are credited and that the original publication in this journal is cited, in accordance with accepted academic practice. No use, distribution or reproduction is permitted which does not comply with these terms.

Correction: Investigating biomarkers for personality alterations in temporal lobe epilepsy patients: based on peripheral inflammatory indices, electroencephalography, and neuroimaging

Jia Wang^{1†}, Fuchi Zhang^{1†}, Yunshan Zhou¹, Xiulin Zhang², Jianyang Xu², Shouyong Wang², Chengbing Huang¹, Taipeng Sun¹, Hugen Xu^{2*} and Xiangsong Shi^{2*}

¹Department of Psychiatry, Huai'an No.3 People's Hospital, Huai'an, China, ²Department of Neurology, Huai'an No.3 People's Hospital, Huai'an, China

KEYWORDS

temporal lobe epilepsy, personality alterations, inflammatory biomarkers, magnetic resonance imaging, video electroencephalography

A Correction on

Investigating biomarkers for personality alterations in temporal lobe epilepsy patients: based on peripheral inflammatory indices, electroencephalography, and neuroimaging

By Wang J, Zhang F, Zhou Y, Zhang X, Xu J, Wang S, Huang C, Sun T, Xu H and Shi X (2025) *Front. Psychiatry* 16:1622726. doi: 10.3389/fpsyt.2025.1622726

The figures, but not the captions, were published in the wrong order. The order has now been corrected.

The original version of this article has been updated.

Publisher's note

All claims expressed in this article are solely those of the authors and do not necessarily represent those of their affiliated organizations, or those of the publisher, the editors and the reviewers. Any product that may be evaluated in this article, or claim that may be made by its manufacturer, is not guaranteed or endorsed by the publisher.

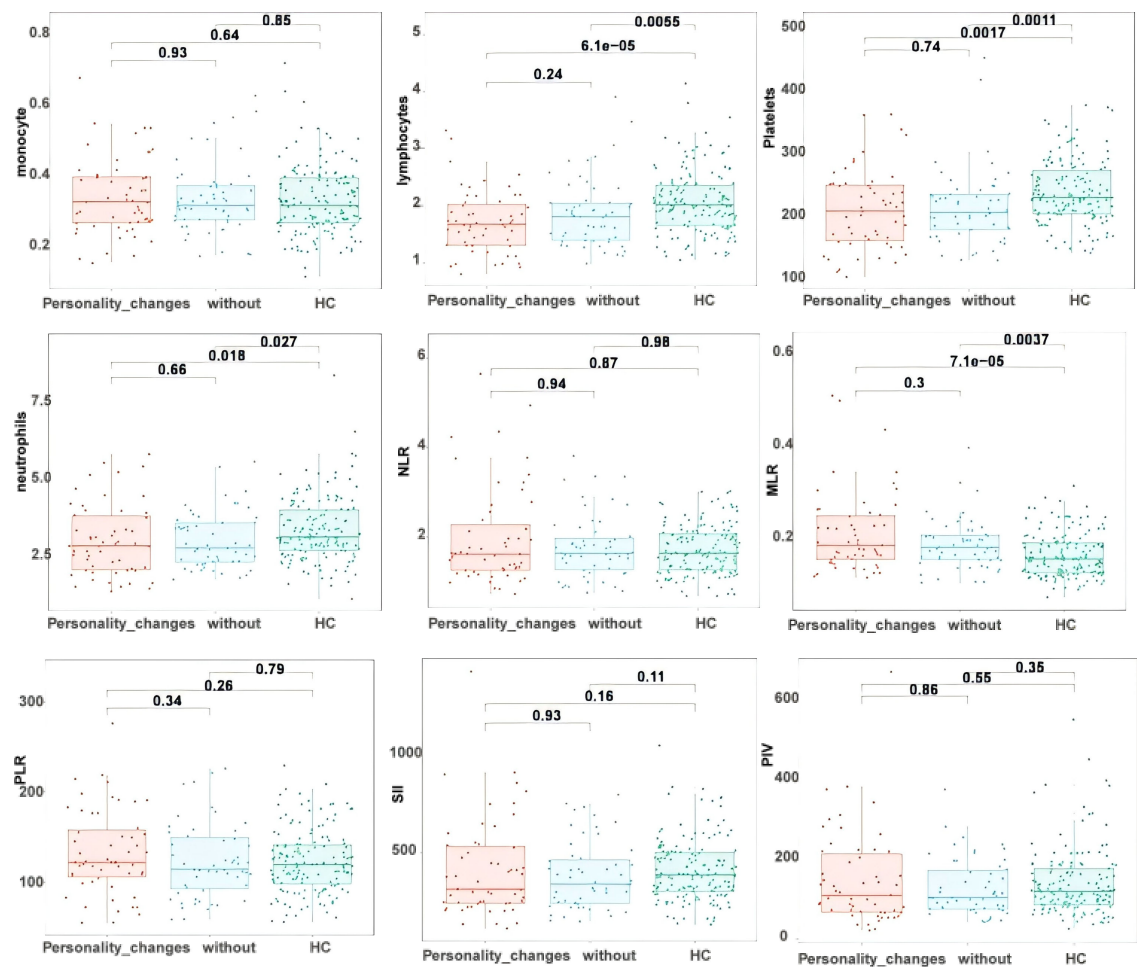

FIGURE 1
Comparative analysis of the TLE group with the healthy control group.

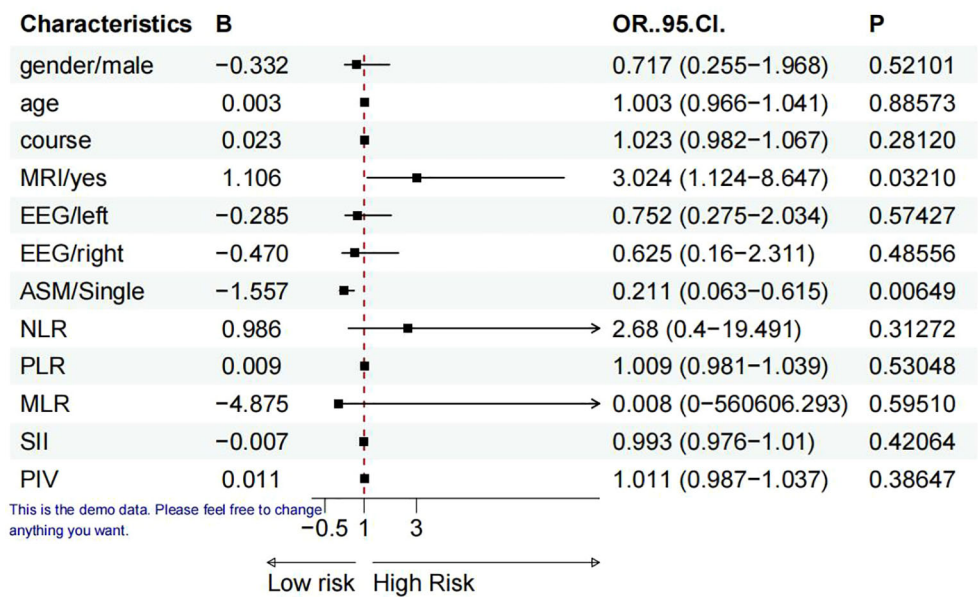

FIGURE 2
Predictors of TLE accompanied with personality alteration (forest plot). Variables utilized in binary logistic regression analysis: sex, age, disease progression, hippocampal MRI (hippocampal sclerosis or atrophy=yes), EEG (left and right), ASM, NLR, PLR, MLR, SII, and PIV.